

Vision-Language Models



CLIP

Caption

CT Image Description of
Intussusception
bowel
right ileo
(indicated)



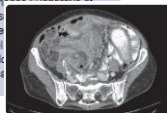

Biomed-CLIP



PMC-CLIP



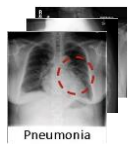

CXR-CLIP

Fine-tuning

Full

Partial

LoRA

Vision



Vision



Vision



Text



Text



Text



Projection



Projection



Projection



updated

frozen

Downstream

classification

image



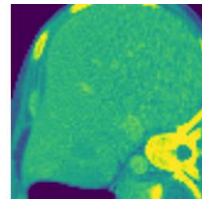

Label

✓ Liver

VQA

image



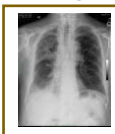

question

Where is the cavitory
lesion located

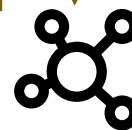

answer

Right
upper lobe

ITR

query



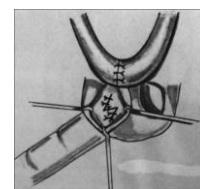

ranking list

1. Pinto's plasty
for the alar web

2. Left subclavian
catheter tip