

Structured Clinical Endoscopy Report

Patient Name:	Sarah Jenkins	Patient ID:	PT-3841
Age / Gender:	45 / Female	Date of Procedure:	722f108822
Image Quality:	Blur Score: 667	Status:	Validated

Clinical Summary

Visualization of the colonic mucosa in patient Sarah Jenkins revealed a mucosal protrusion covering 3.07% of the field, consistent with a Colon Polyp.

Endoscopic Findings

Lobulated mucosal protrusion observed. Polypectomy was successfully executed. Clean resection margins.

Condition Identified	Severity Classification	Inference Confidence
Colon Polyp (Resected)	Moderate	85.0%

Comparative Multi-Stage Image Overlays



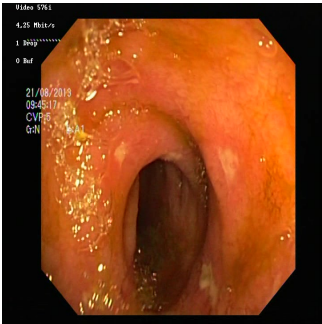

1. Original Frame



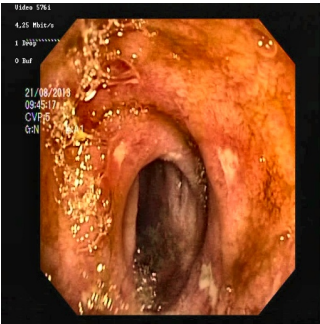

2. Enhanced (CLAHE)



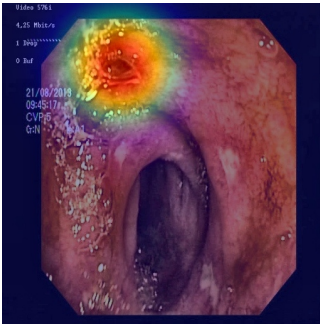

3. Grad-CAM



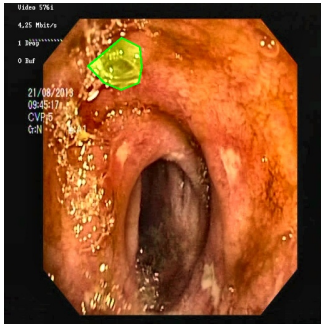

4. Segmentation

Management Plan

- Monitor for post-polypectomy bleeding (melena, hematochezia)
- Maintain high-fiber diet and adequate hydration

Recommended Investigations

- Histopathological evaluation of the resected polyp (Adenomatous vs Hyperplastic vs Sessile Serrated)
- Repeat colonoscopy surveillance in 3-5 years pending pathology report

Cited Guidelines & Evidence

- Surveillance after polypectomy: US Multi-Society Task Force guidelines