Axial Image



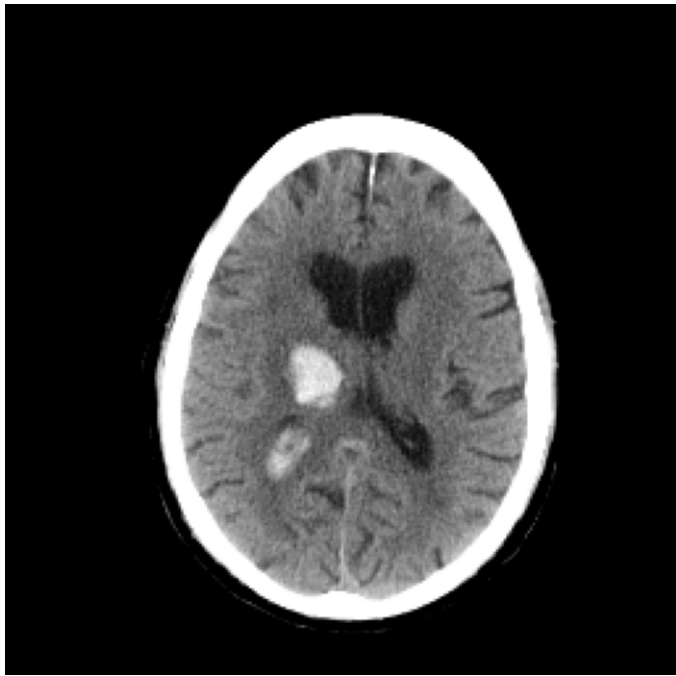

Axial Ground Truth



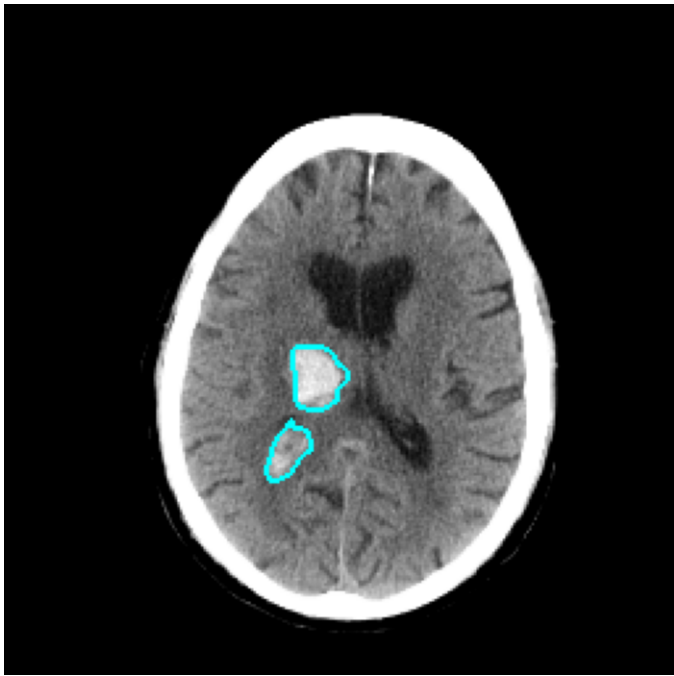

Axial Eval Composite



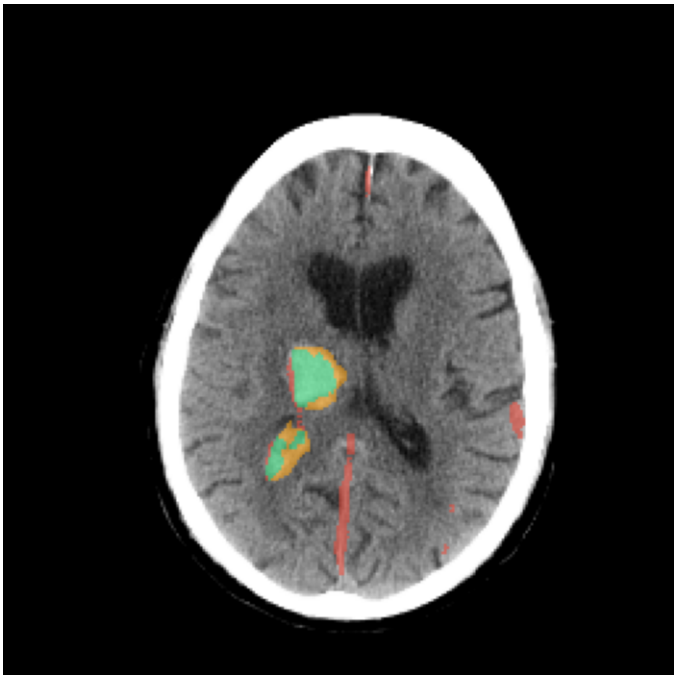

Patient: BHSD_0001
Dice: 0.2834 | IoU: 0.1651
Prec: 0.1876 | Rec: 0.5793 | Spec: 0.9987
TP: 1249 | FP: 5408 | FN: 907 | TN: 4186740
GT Vol: 2156 | Pred Vol: 6657
Over-seg: +250.8% | Under-seg: -42.1%

Diagnosis:
Severe over-segmentation; spurious false-positive clusters present.

- True Positive (TP)
- False Positive (FP)
- False Negative (FN)
- Ground Truth

Coronal Image



Coronal Ground Truth



Coronal Eval Composite



Sagittal Image



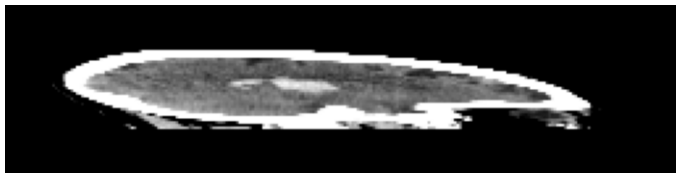

Sagittal Ground Truth



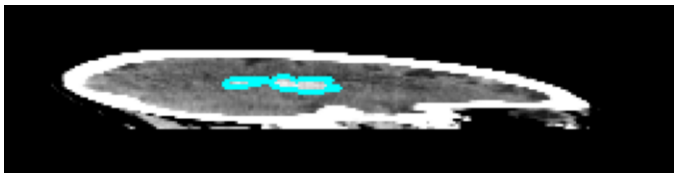

Sagittal Eval Composite

