Axial Image



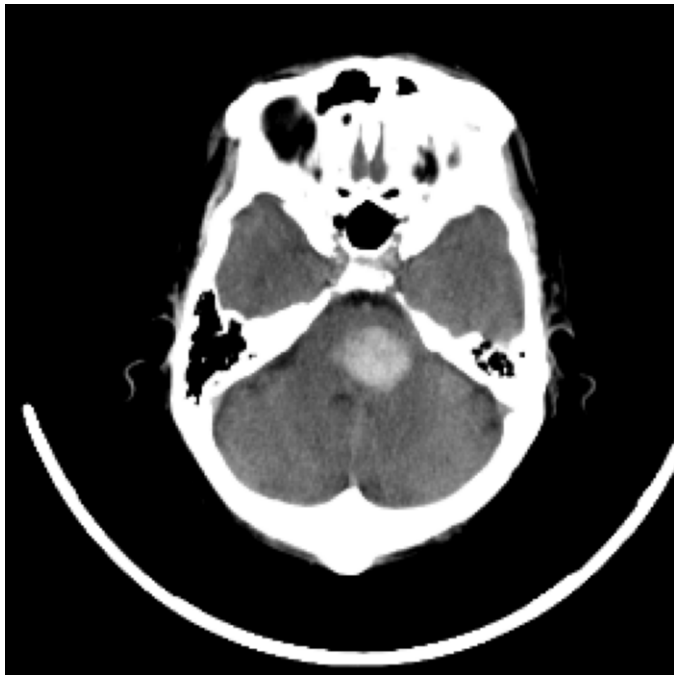

Axial Ground Truth



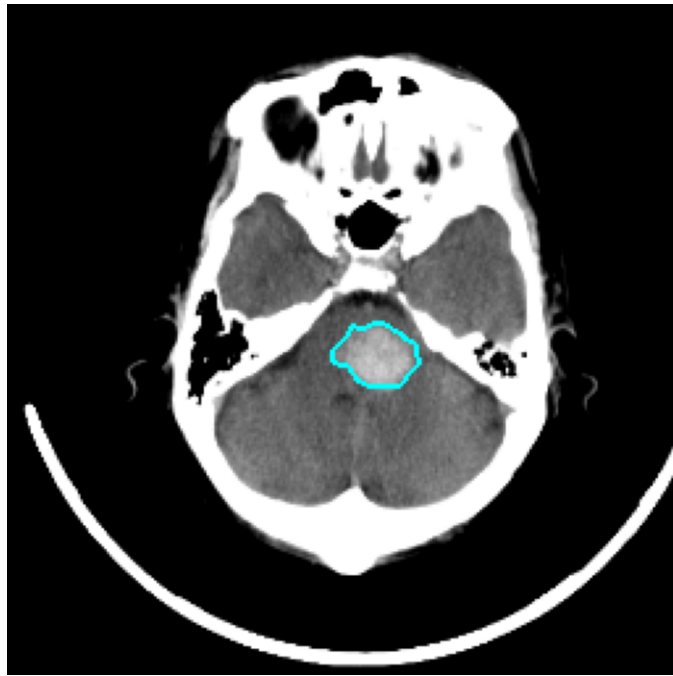

Axial Eval Composite



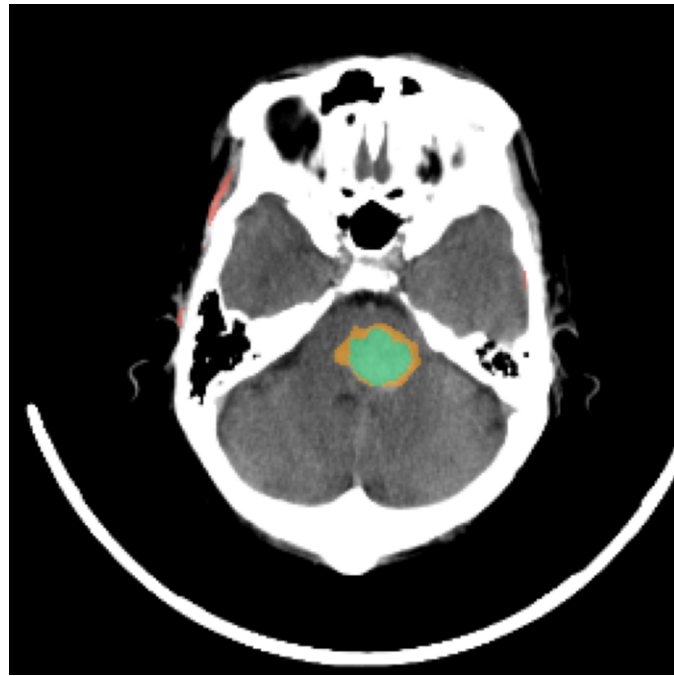

Patient: BHSD_0008
 Dice: 0.4602 | IoU: 0.2989
 Prec: 0.3477 | Rec: 0.6804 | Spec: 0.9993
 TP: 1586 | FP: 2976 | FN: 745 | TN: 4188997
 GT Vol: 2331 | Pred Vol: 4562
 Over-seg: +127.7% | Under-seg: -32.0%

Diagnosis:
 Severe over-segmentation; spurious false-positive clusters present.

True Positive (TP)
 False Positive (FP)
 False Negative (FN)
 Ground Truth

Coronal Image



Coronal Ground Truth



Coronal Eval Composite



Sagittal Image



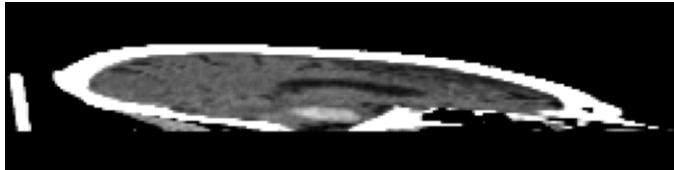

Sagittal Ground Truth



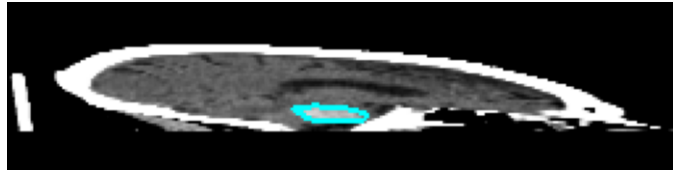

Sagittal Eval Composite

