Axial Image



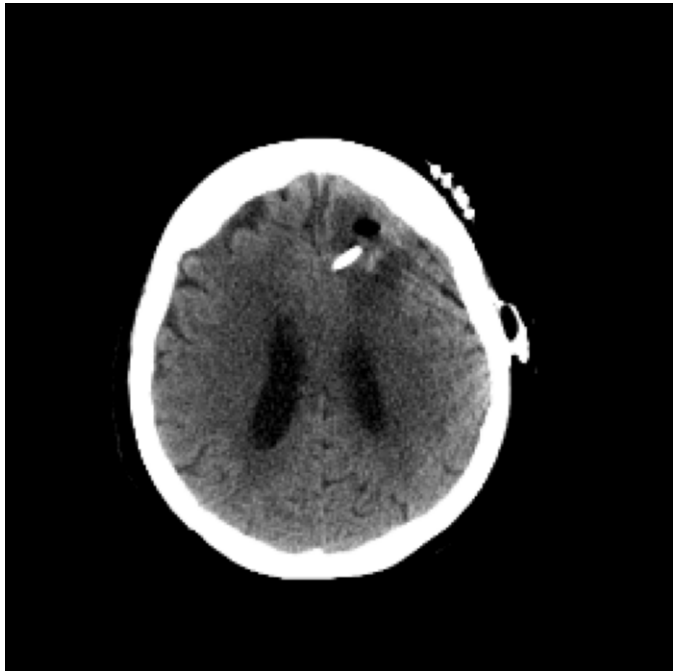

Axial Ground Truth



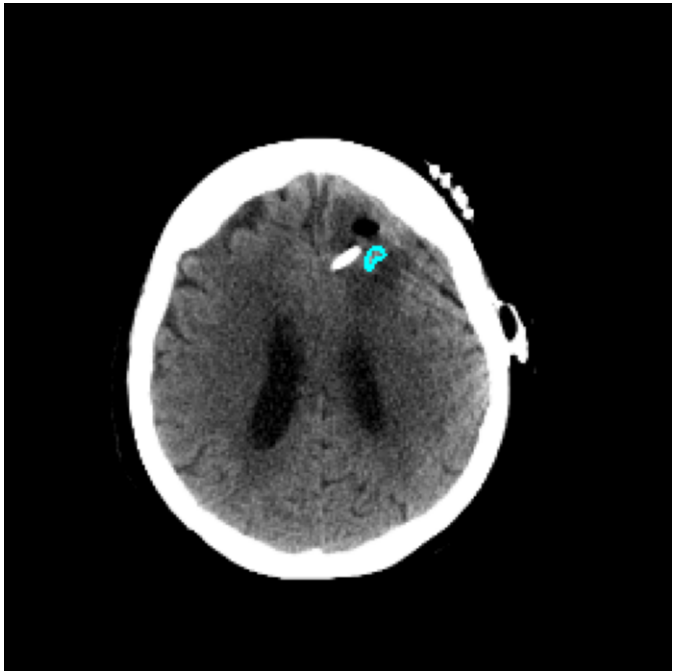

Axial Eval Composite



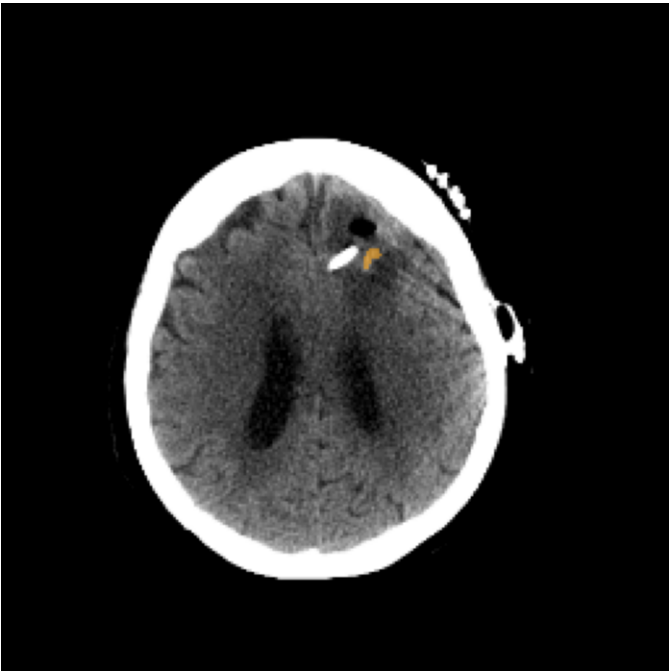

Patient: BHSD_0009
Dice: 0.0000 | IoU: 0.0000
Prec: 0.0000 | Rec: 0.0000 | Spec: 0.9999
TP: 0 | FP: 550 | FN: 44 | TN: 4193710
GT Vol: 44 | Pred Vol: 550
Over-seg: +1250.0% | Under-seg: -100.0%

Diagnosis:
Model struggled to segment small lesion structure.

- True Positive (TP)
- False Positive (FP)
- False Negative (FN)
- Ground Truth

Coronal Image



Coronal Ground Truth



Coronal Eval Composite



Sagittal Image



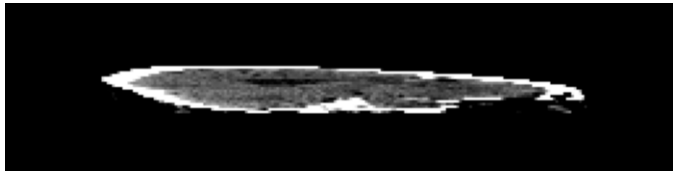

Sagittal Ground Truth



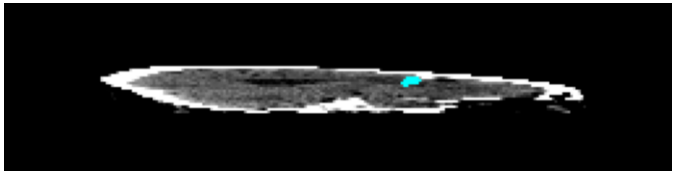

Sagittal Eval Composite

