Axial Image



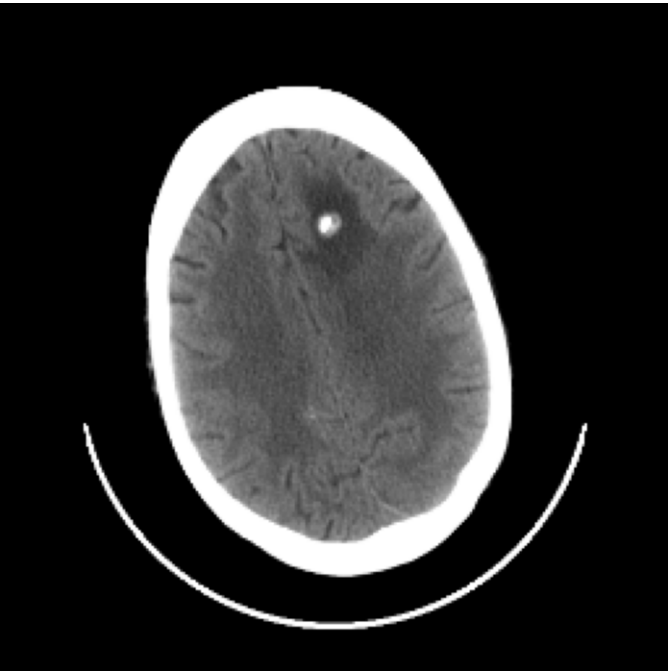

Axial Ground Truth



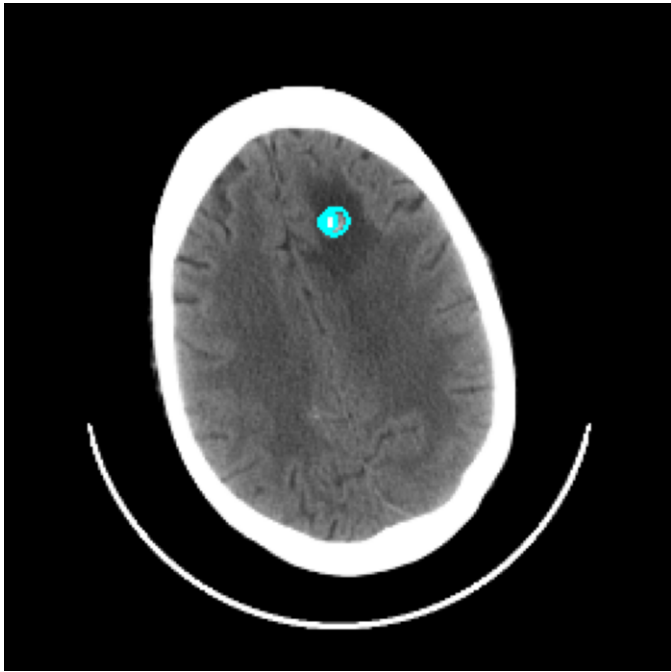

Axial Eval Composite



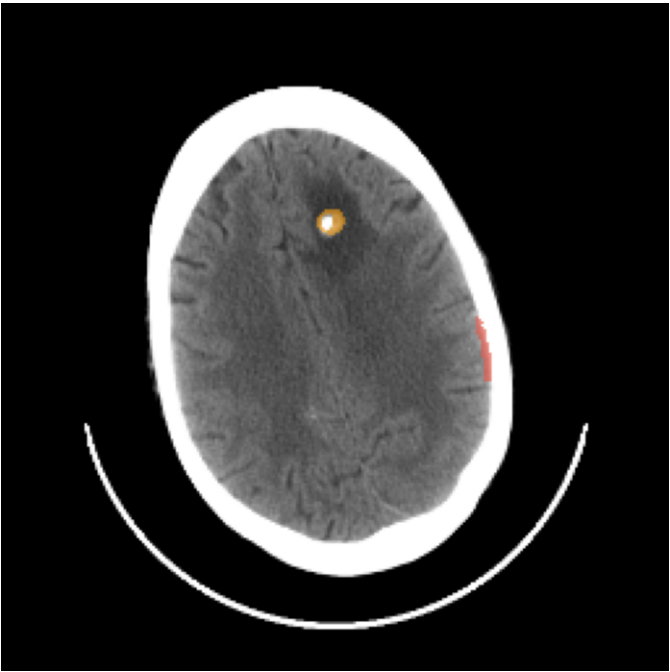

Patient: BHSD_0014
Dice: 0.0000 | IoU: 0.0000
Prec: 0.0000 | Rec: 0.0000 | Spec: 0.9990
TP: 0 | FP: 4361 | FN: 188 | TN: 4189755
GT Vol: 188 | Pred Vol: 4361
Over-seg: +2319.7% | Under-seg: -100.0%

Diagnosis:
Model struggled to segment small lesion structure.

- True Positive (TP)
- False Positive (FP)
- False Negative (FN)
- Ground Truth

Coronal Image



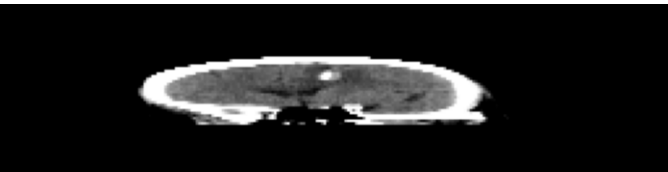

Coronal Ground Truth



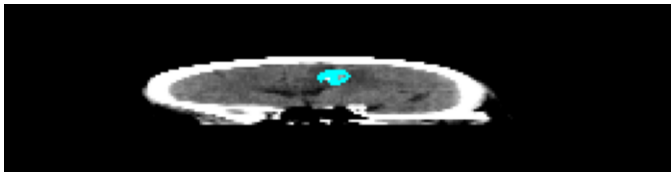

Coronal Eval Composite



Sagittal Image



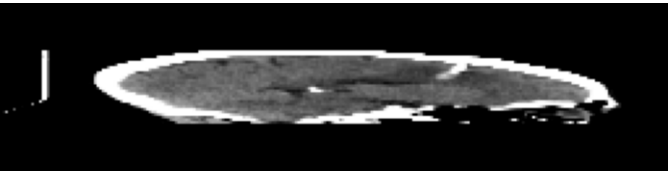

Sagittal Ground Truth



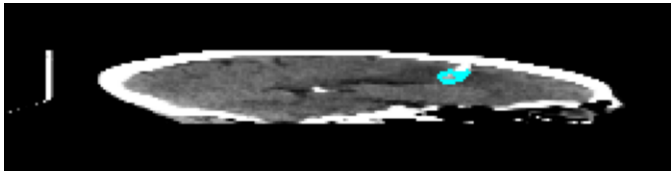

Sagittal Eval Composite

