Axial Image



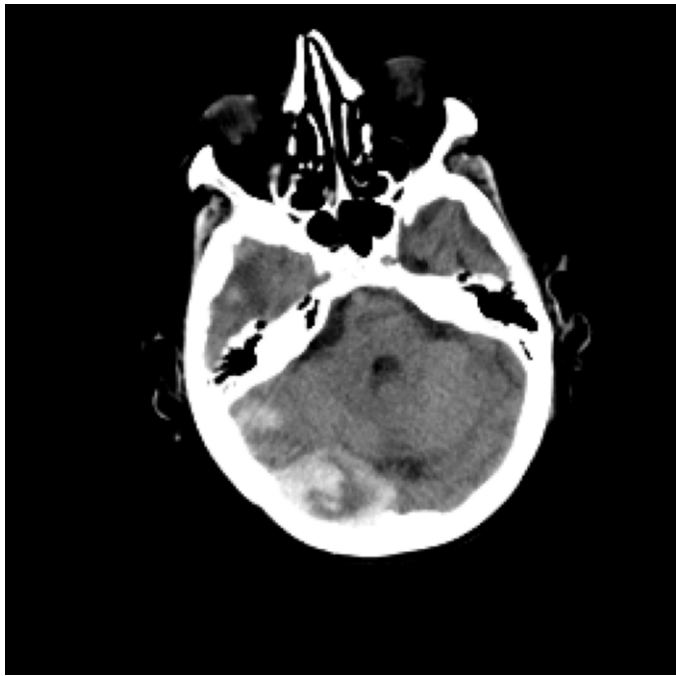

Axial Ground Truth



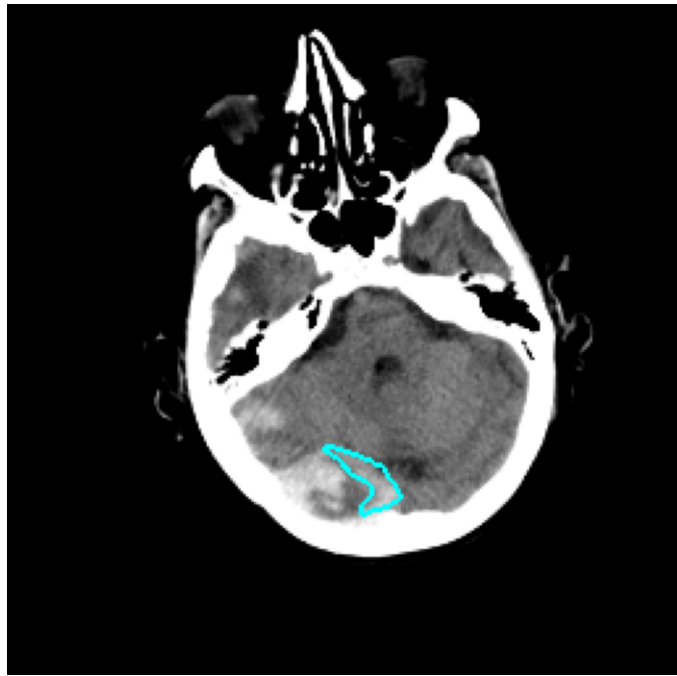

Axial Eval Composite



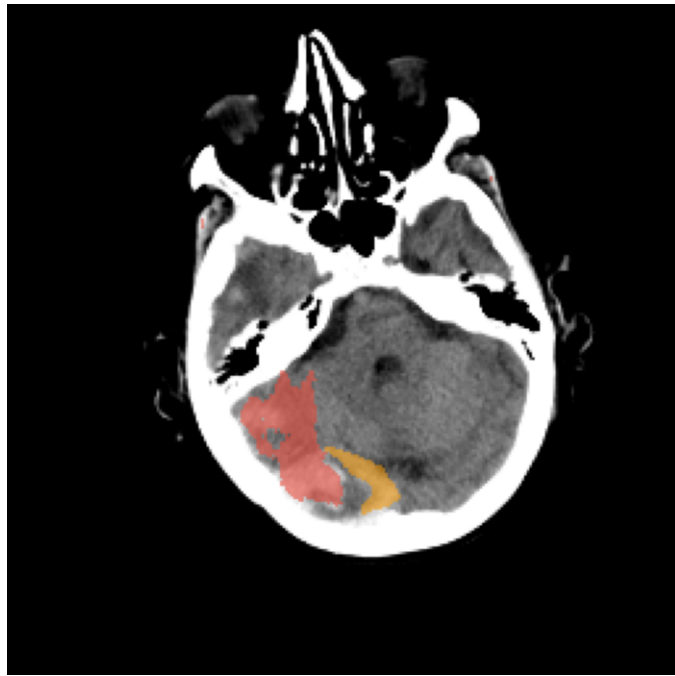

Patient: BHSD_0015
Dice: 0.0322 | IoU: 0.0164
Prec: 0.0177 | Rec: 0.1781 | Spec: 0.9941
TP: 445 | FP: 24670 | FN: 2053 | TN: 4167136
GT Vol: 2498 | Pred Vol: 25115
Over-seg: +987.6% | Under-seg: -82.2%

Diagnosis:
Severe over-segmentation; spurious false-positive clusters present.

True Positive (TP)
False Positive (FP)
False Negative (FN)
Ground Truth

Coronal Image



Coronal Ground Truth



Coronal Eval Composite



Sagittal Image



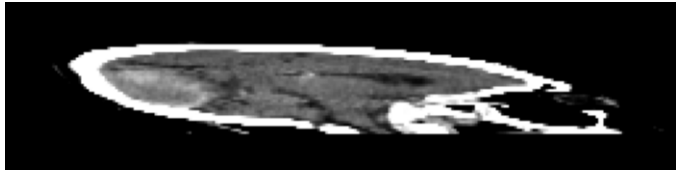

Sagittal Ground Truth



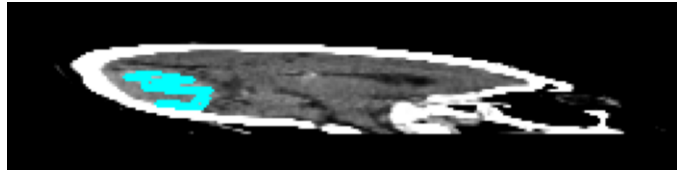

Sagittal Eval Composite

