Axial Image



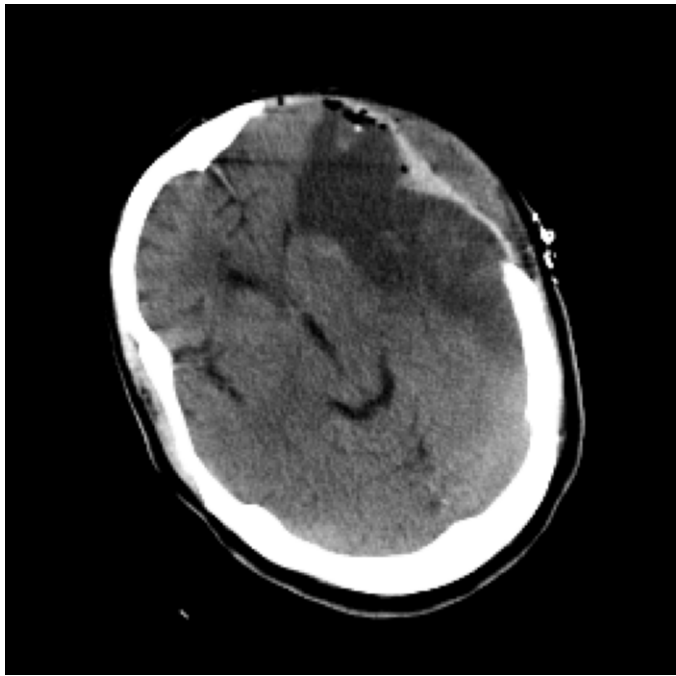

Axial Ground Truth



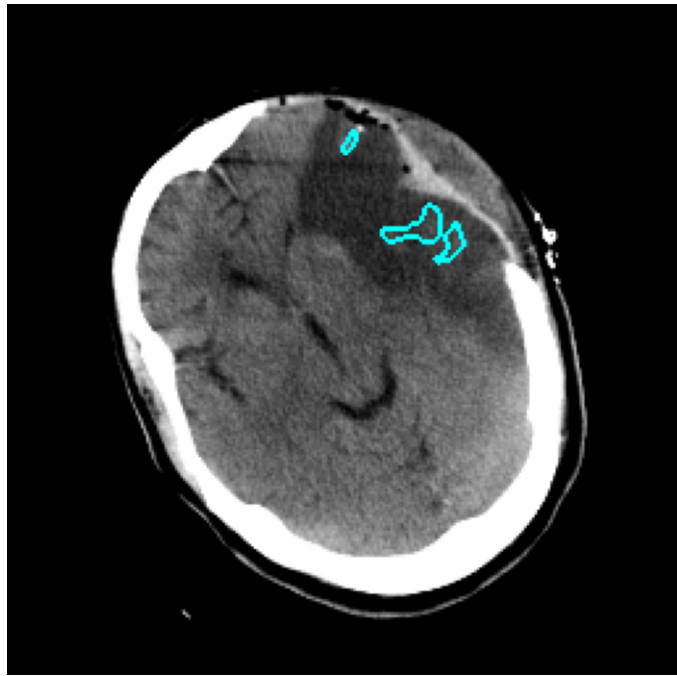

Axial Eval Composite



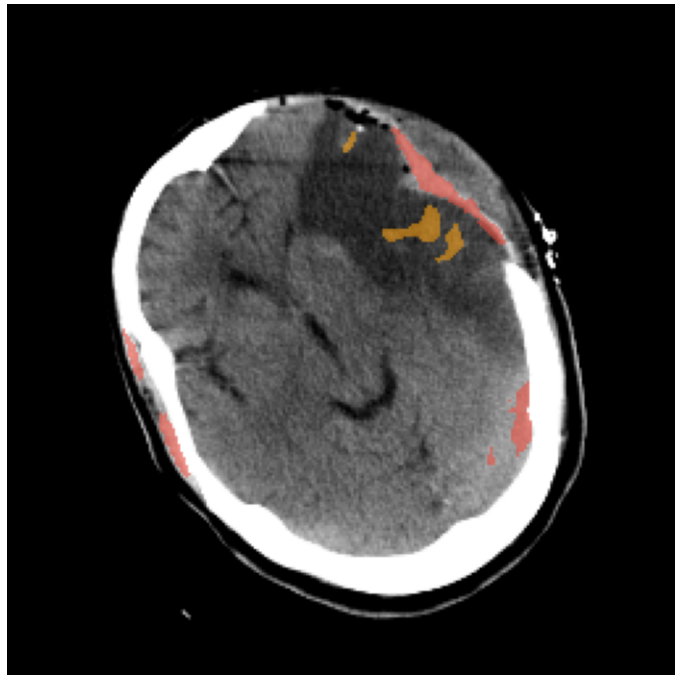

Patient: BHSD_0017
Dice: 0.0002 | IoU: 0.0001
Prec: 0.0001 | Rec: 0.0009 | Spec: 0.9982
TP: 1 | FP: 7727 | FN: 1143 | TN: 4185433
GT Vol: 1144 | Pred Vol: 7728
Over-seg: +675.4% | Under-seg: -99.9%

Diagnosis:
Severe over-segmentation; spurious false-positive clusters present.

- True Positive (TP)
- False Positive (FP)
- False Negative (FN)
- Ground Truth

Coronal Image



Coronal Ground Truth



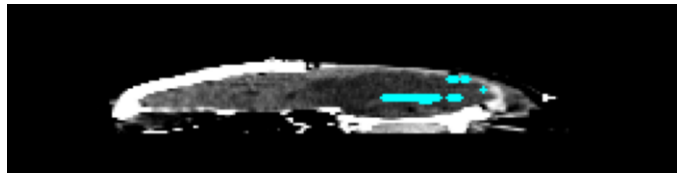

Coronal Eval Composite



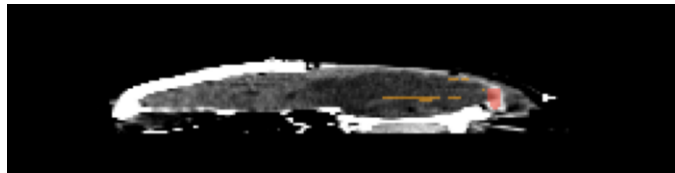

Sagittal Image



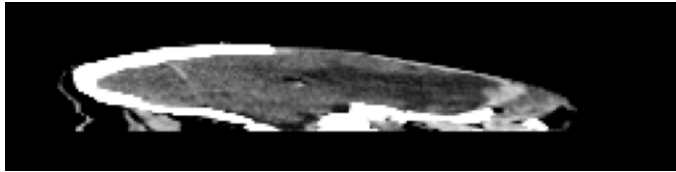

Sagittal Ground Truth



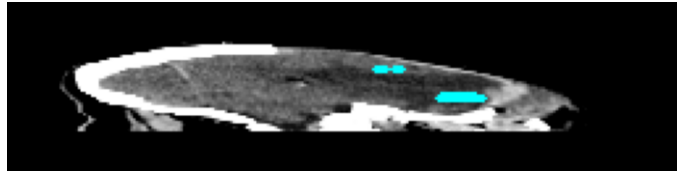

Sagittal Eval Composite

