Axial Image



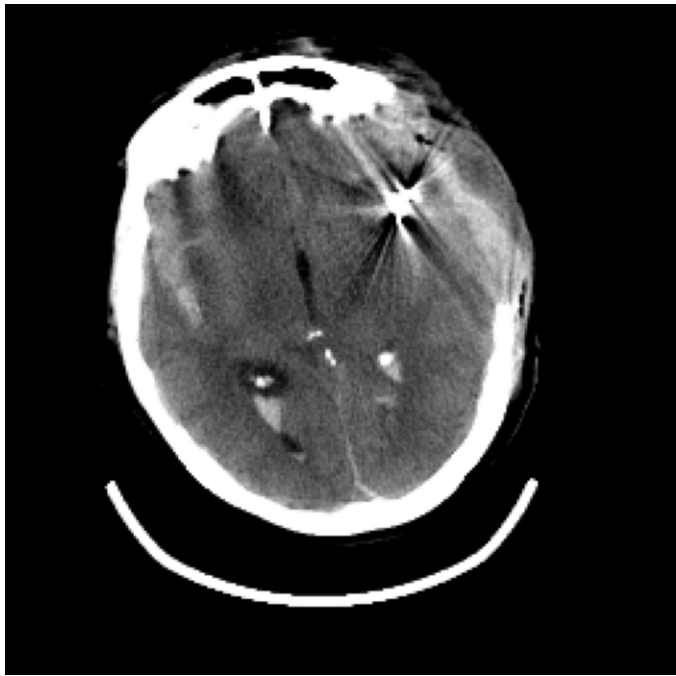

Axial Ground Truth



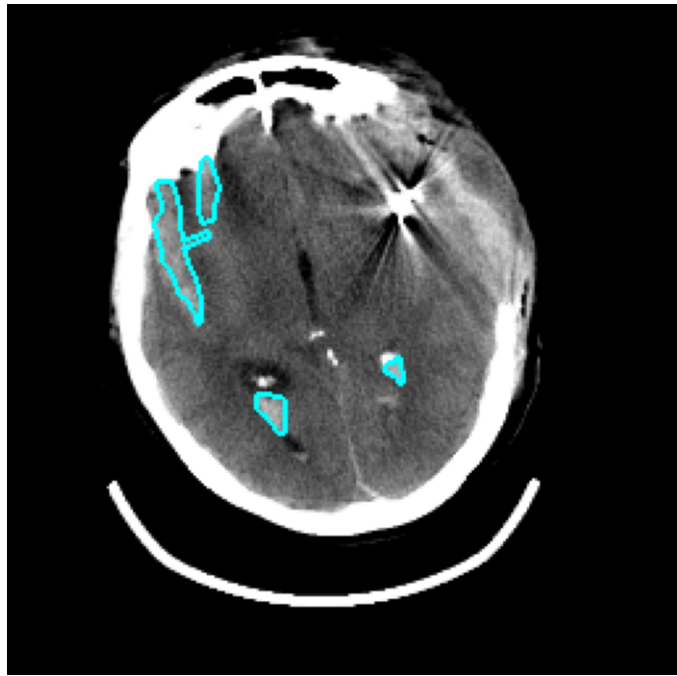

Axial Eval Composite

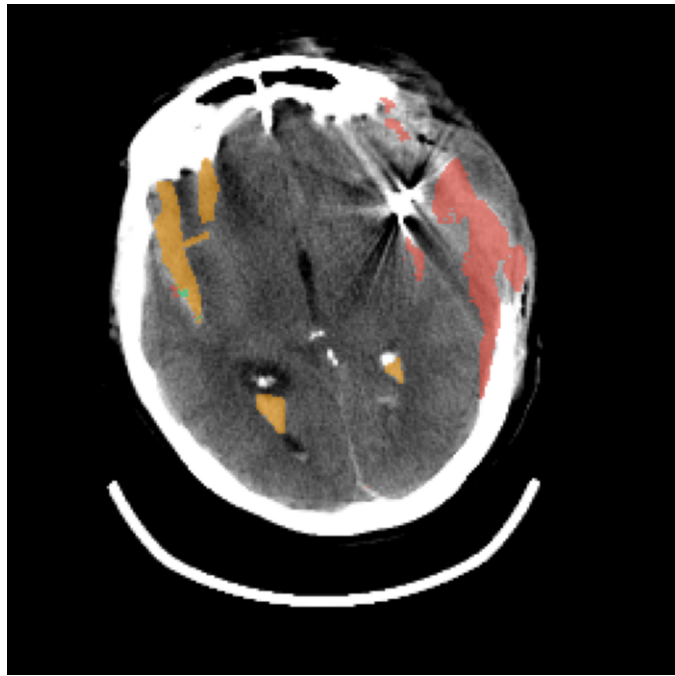

Patient: BHSD_0021
Dice: 0.0233 | IoU: 0.0118
Prec: 0.0134 | Rec: 0.0912 | Spec: 0.9970
TP: 172 | FP: 12688 | FN: 1713 | TN: 4179731
GT Vol: 1885 | Pred Vol: 12860
Over-seg: +673.1% | Under-seg: -90.9%

Diagnosis:
Severe over-segmentation; spurious false-positive clusters present.

True Positive (TP)
False Positive (FP)
False Negative (FN)
Ground Truth

Coronal Image



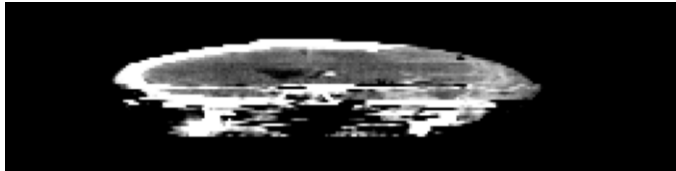

Coronal Ground Truth



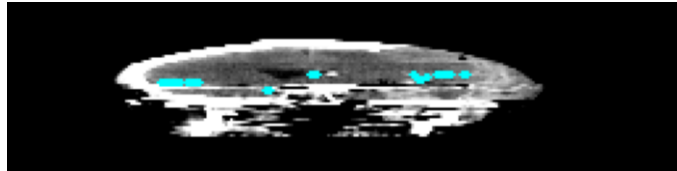

Coronal Eval Composite



Sagittal Image



Sagittal Ground Truth



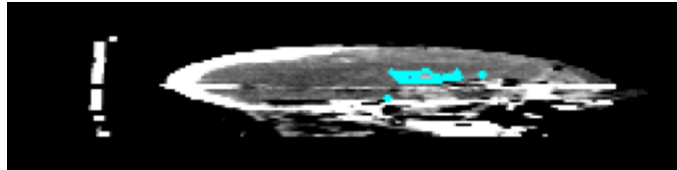

Sagittal Eval Composite

