Axial Image



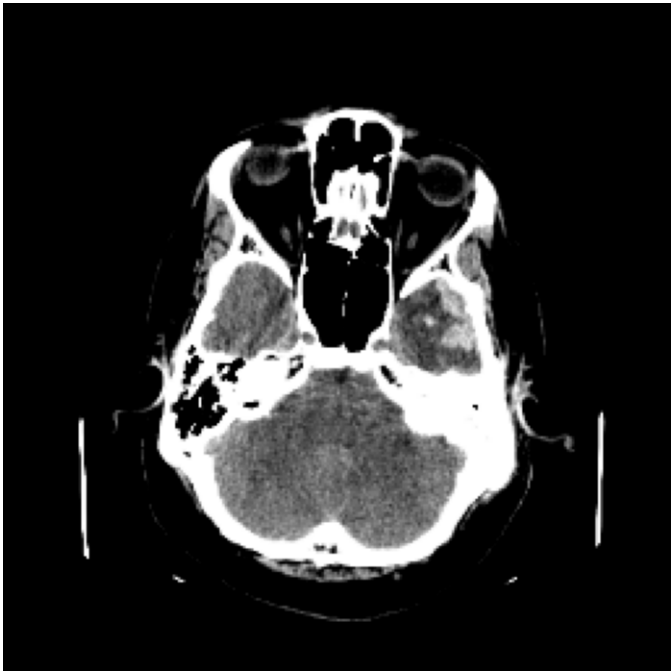

Axial Ground Truth



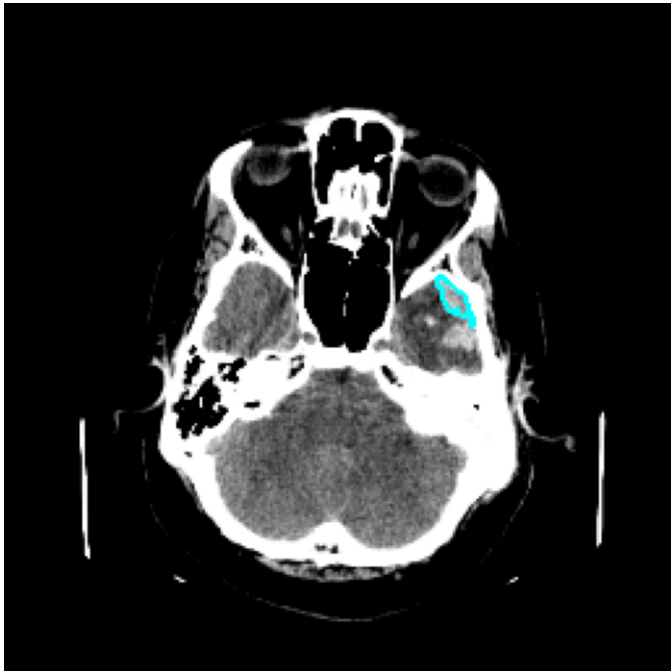

Axial Eval Composite

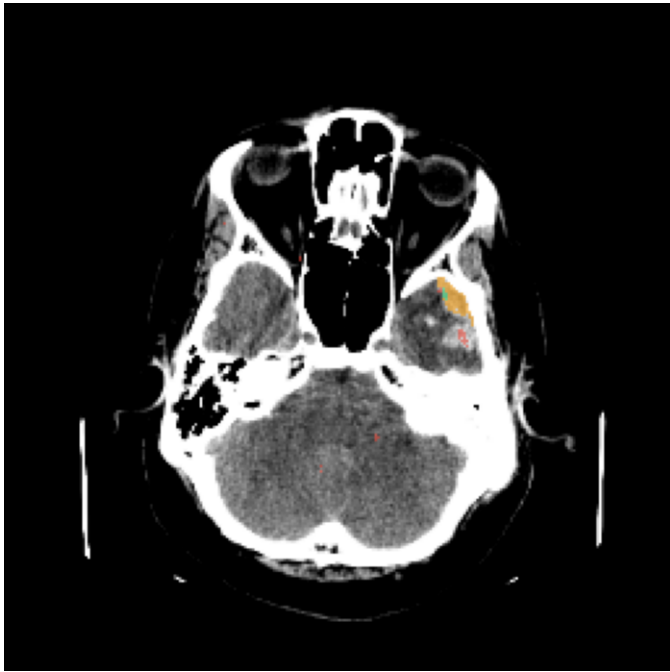

Patient: BHSD_0023
Dice: 0.0125 | IoU: 0.0063
Prec: 0.0069 | Rec: 0.0693 | Spec: 0.9998
TP: 7 | FP: 1014 | FN: 94 | TN: 4193189
GT Vol: 101 | Pred Vol: 1021
Over-seg: +1004.0% | Under-seg: -93.1%

Diagnosis:
Model struggled to segment small lesion structure.

- True Positive (TP)
- False Positive (FP)
- False Negative (FN)
- Ground Truth

Coronal Image



Coronal Ground Truth



Coronal Eval Composite



Sagittal Image



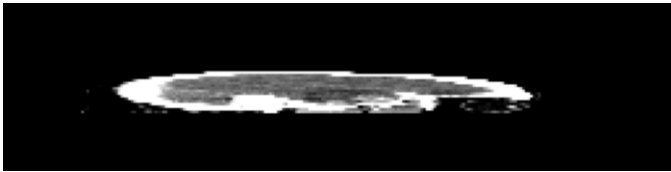

Sagittal Ground Truth



Sagittal Eval Composite

