

Axial Image



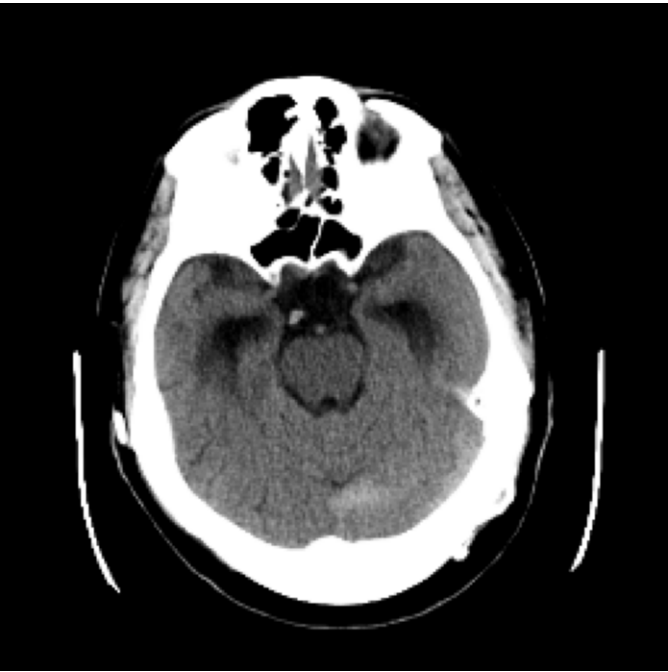

Axial Ground Truth



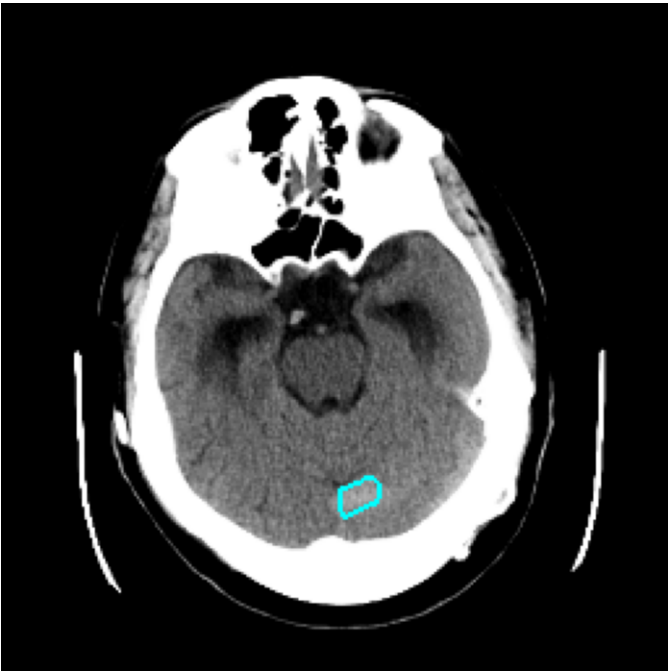

Axial Eval Composite



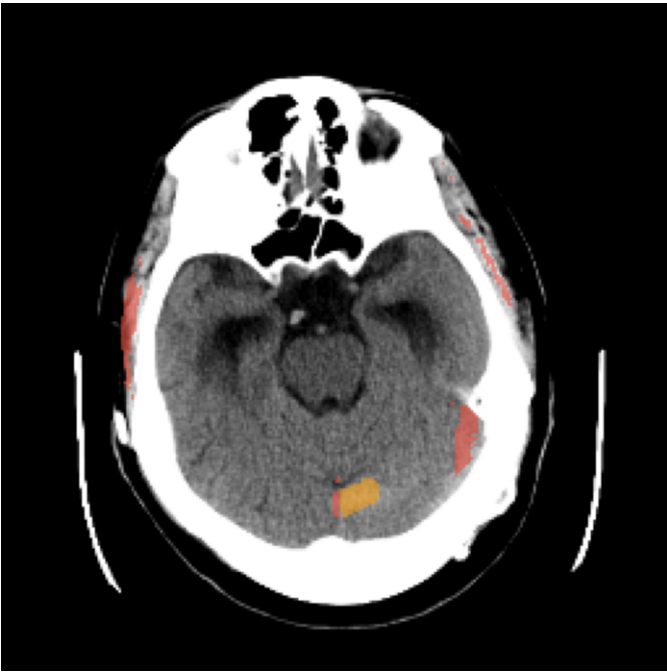

Patient: BHSD_0024
Dice: 0.0043 | IoU: 0.0021
Prec: 0.0022 | Rec: 0.0739 | Spec: 0.9979
TP: 19 | FP: 8643 | FN: 238 | TN: 4185404
GT Vol: 257 | Pred Vol: 8662
Over-seg: +3363.0% | Under-seg: -92.6%

Diagnosis:
Model struggled to segment small lesion structure.

- True Positive (TP)
- False Positive (FP)
- False Negative (FN)
- Ground Truth

Coronal Image



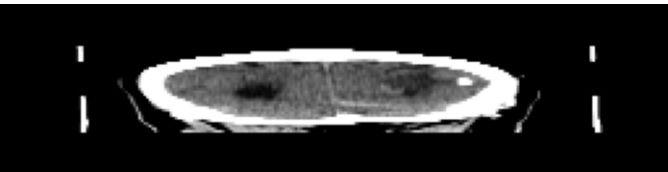

Coronal Ground Truth



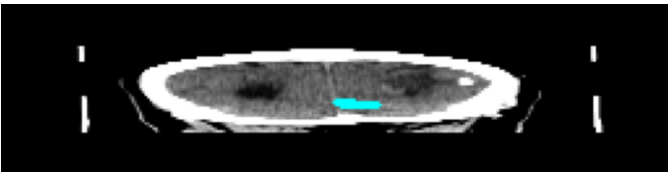

Coronal Eval Composite



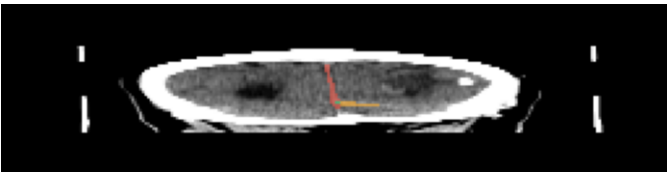

Sagittal Image



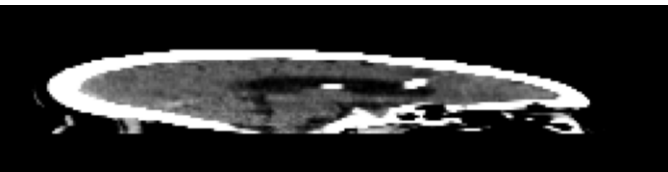

Sagittal Ground Truth



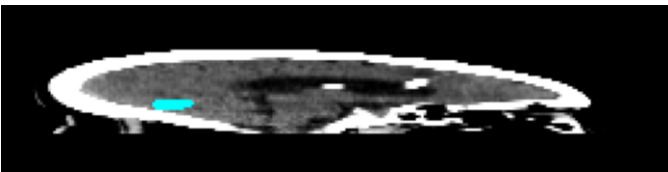

Sagittal Eval Composite

