Axial Image



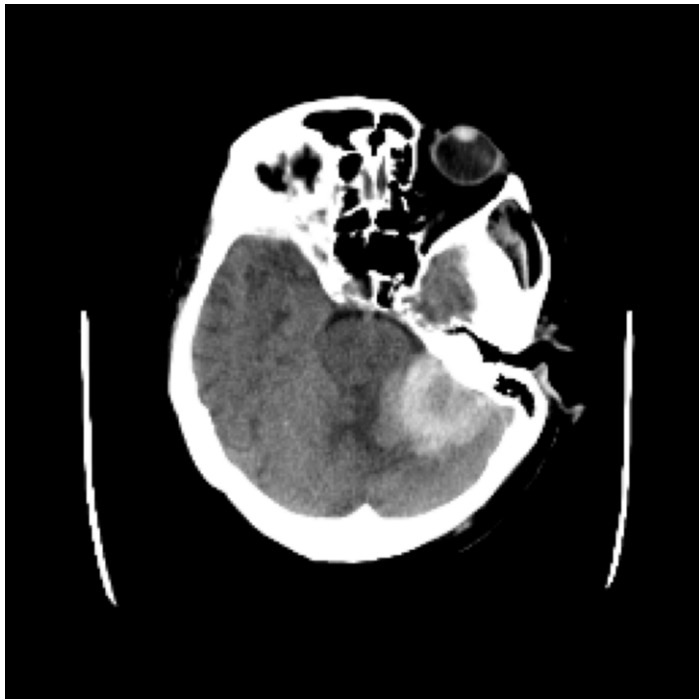

Axial Ground Truth



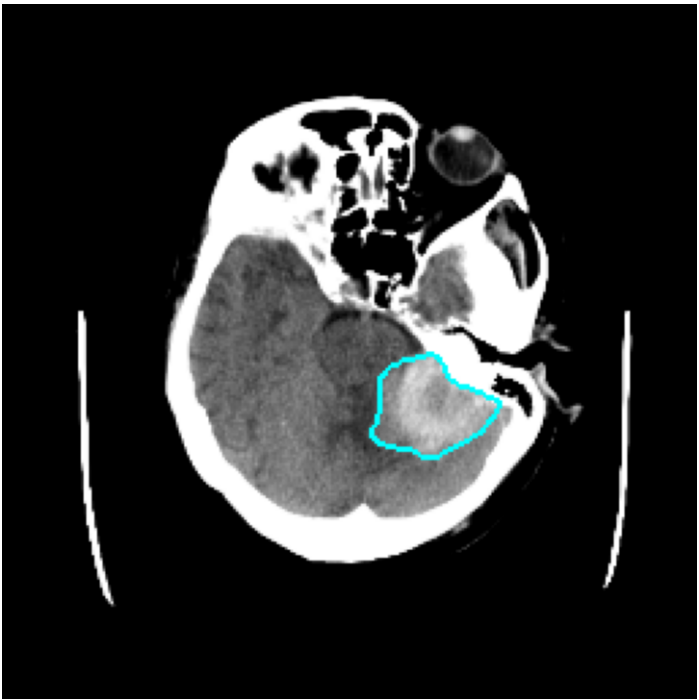

Axial Eval Composite

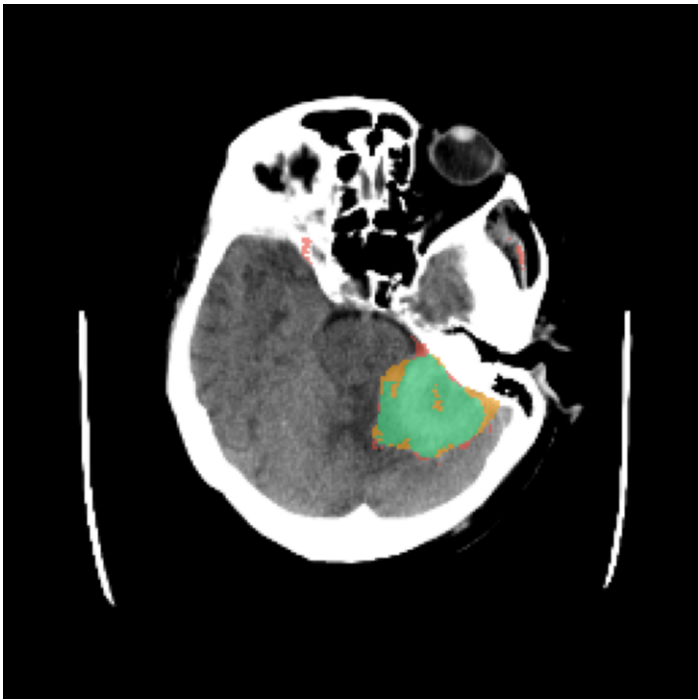

Patient: BHSD_0025
Dice: 0.6880 | IoU: 0.5244
Prec: 0.5863 | Rec: 0.8323 | Spec: 0.9992
TP: 4500 | FP: 3175 | FN: 907 | TN: 4185722
GT Vol: 5407 | Pred Vol: 7675
Over-seg: +58.7% | Under-seg: -16.8%

Diagnosis:
Tendency toward over-segmentation and false-positive boundaries.

- True Positive (TP)
- False Positive (FP)
- False Negative (FN)
- Ground Truth

Coronal Image



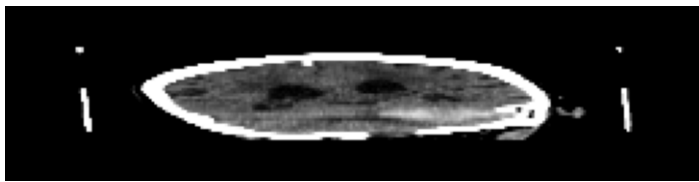

Coronal Ground Truth



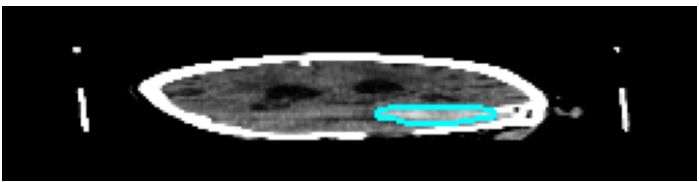

Coronal Eval Composite



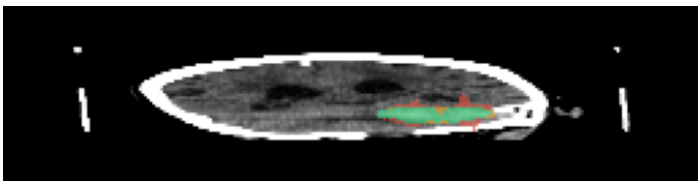

Sagittal Image



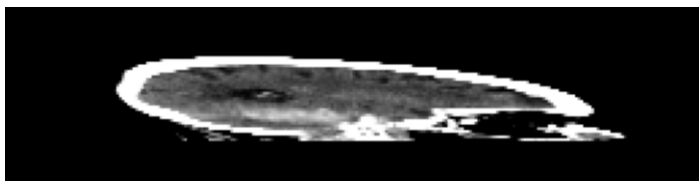

Sagittal Ground Truth



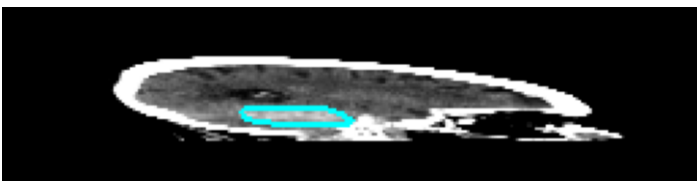

Sagittal Eval Composite

