Axial Image



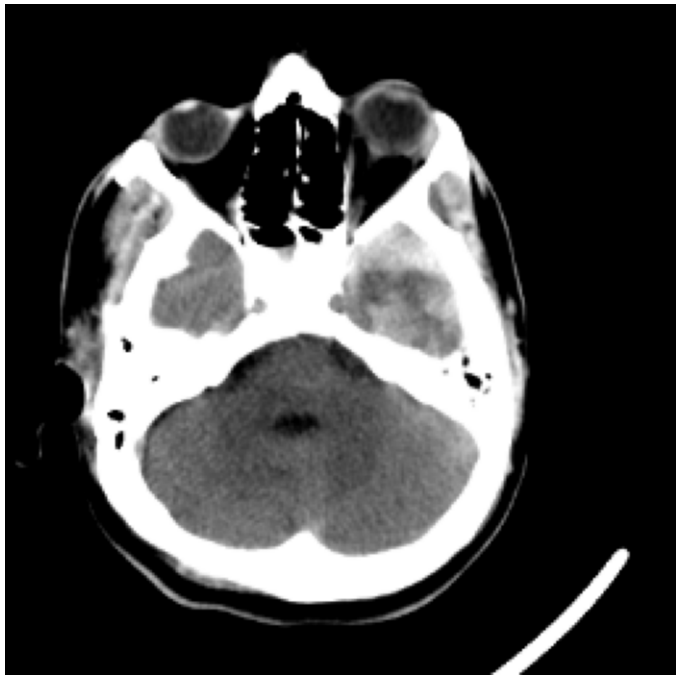

Axial Ground Truth



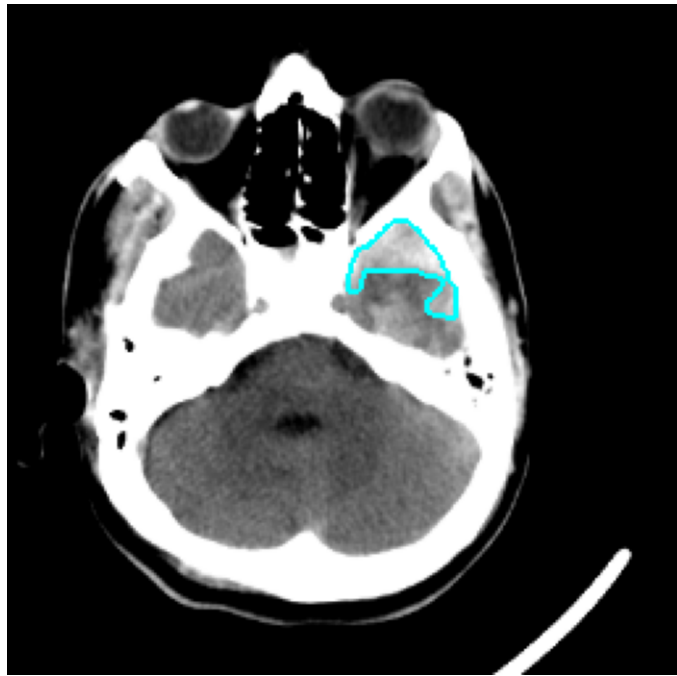

Axial Eval Composite

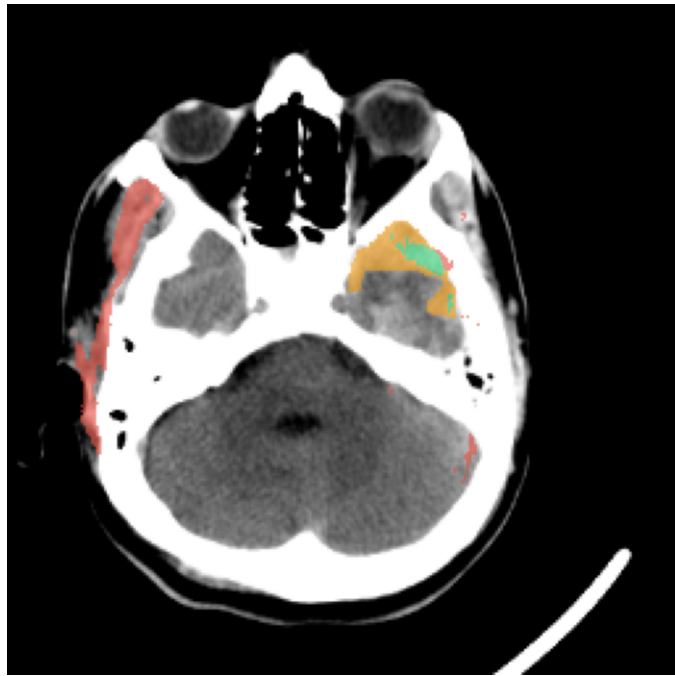

Patient: BHSD_0028
Dice: 0.0651 | IoU: 0.0336
Prec: 0.0398 | Rec: 0.1783 | Spec: 0.9950
TP: 875 | FP: 21119 | FN: 4032 | TN: 4168278
GT Vol: 4907 | Pred Vol: 21994
Over-seg: +430.4% | Under-seg: -82.2%

Diagnosis:
Severe over-segmentation; spurious false-positive clusters present.

True Positive (TP)
False Positive (FP)
False Negative (FN)
Ground Truth

Coronal Image



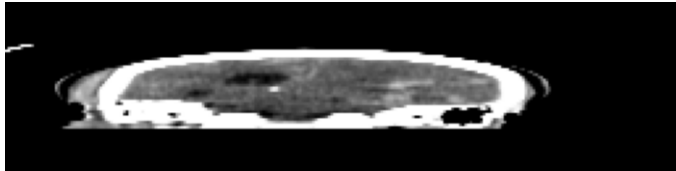

Coronal Ground Truth



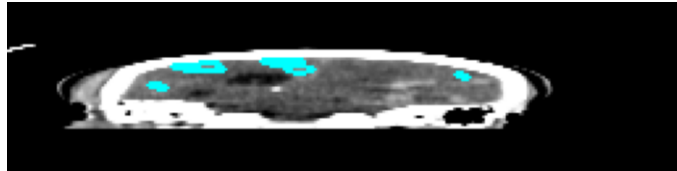

Coronal Eval Composite



Sagittal Image



Sagittal Ground Truth



Sagittal Eval Composite

