Axial Image



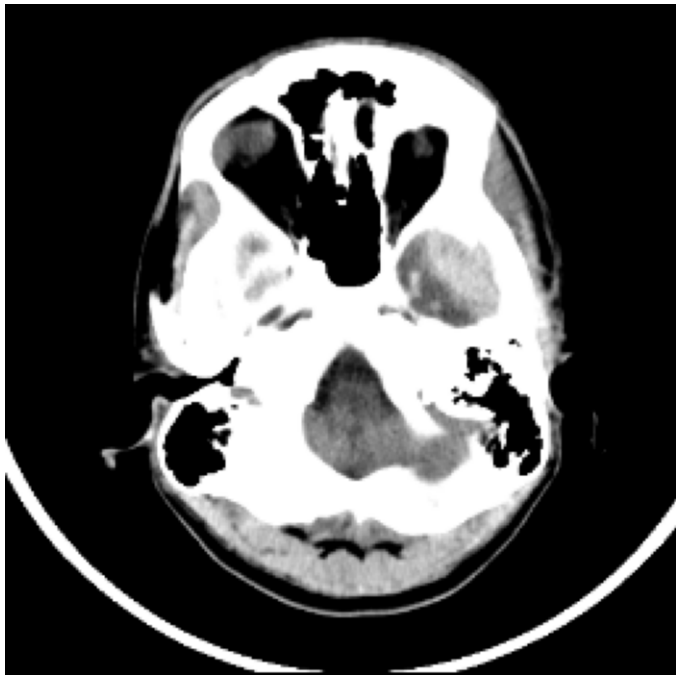

Axial Ground Truth



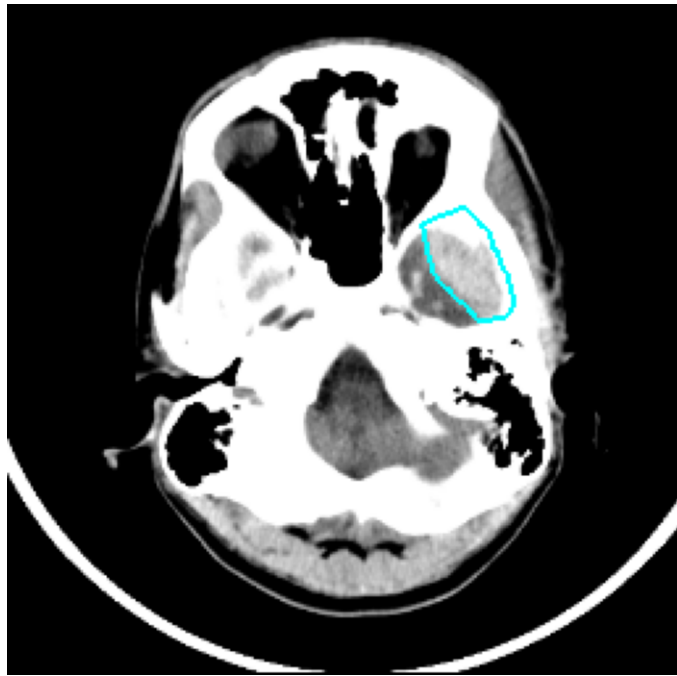

Axial Eval Composite



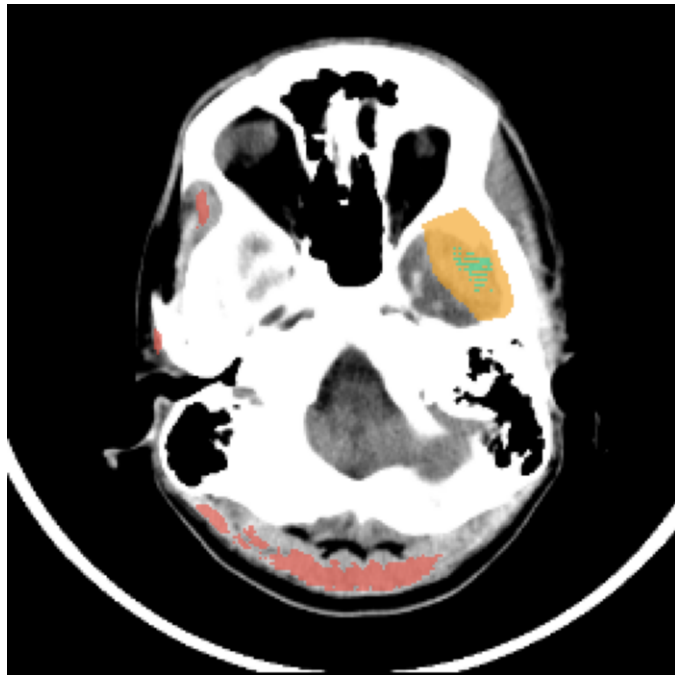

Patient: BHSD_0029
Dice: 0.0722 | IoU: 0.0375
Prec: 0.0438 | Rec: 0.2070 | Spec: 0.9970
TP: 576 | FP: 12588 | FN: 2206 | TN: 4178934
GT Vol: 2782 | Pred Vol: 13164
Over-seg: +452.5% | Under-seg: -79.3%

Diagnosis:
Severe over-segmentation; spurious false-positive clusters present.

True Positive (TP)
False Positive (FP)
False Negative (FN)
Ground Truth

Coronal Image



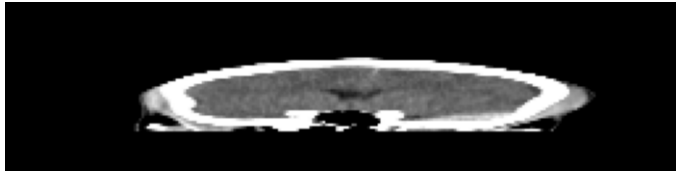

Coronal Ground Truth



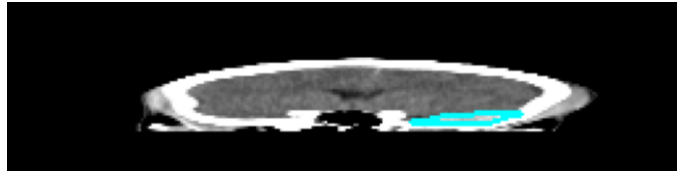

Coronal Eval Composite



Sagittal Image



Sagittal Ground Truth



Sagittal Eval Composite

