Axial Image



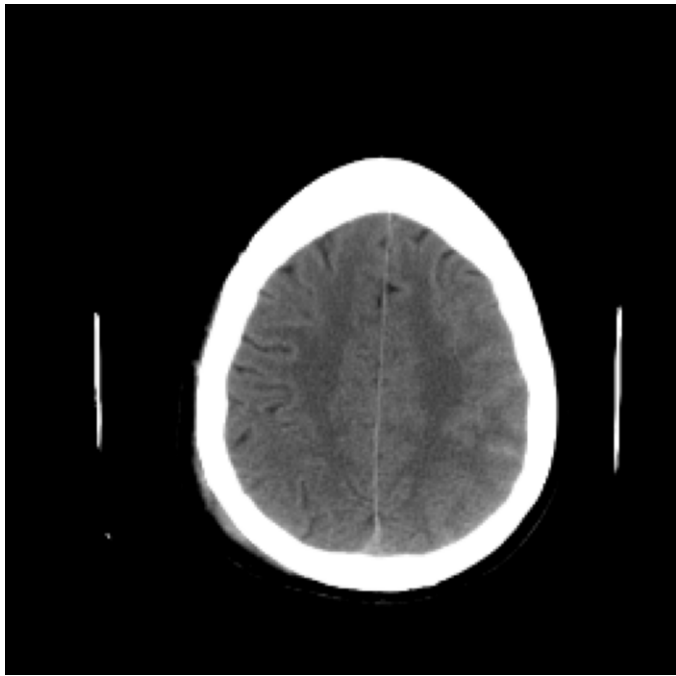

Axial Ground Truth



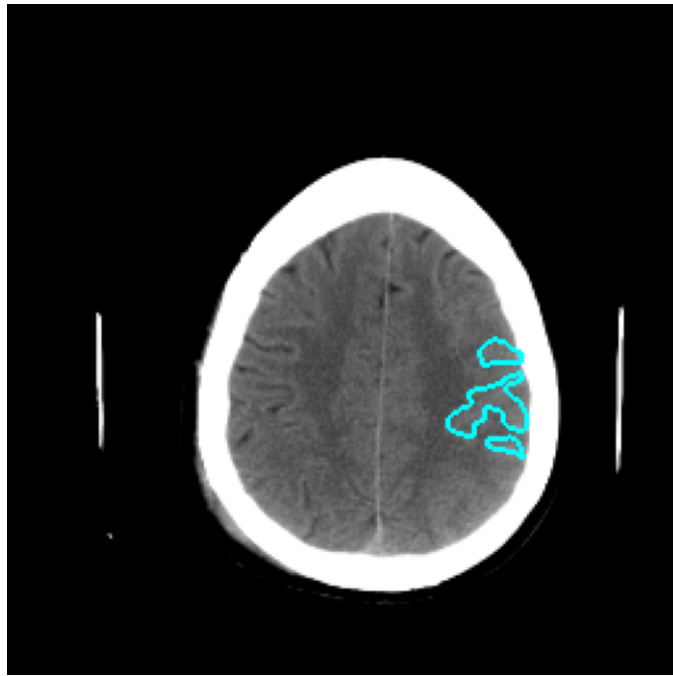

Axial Eval Composite

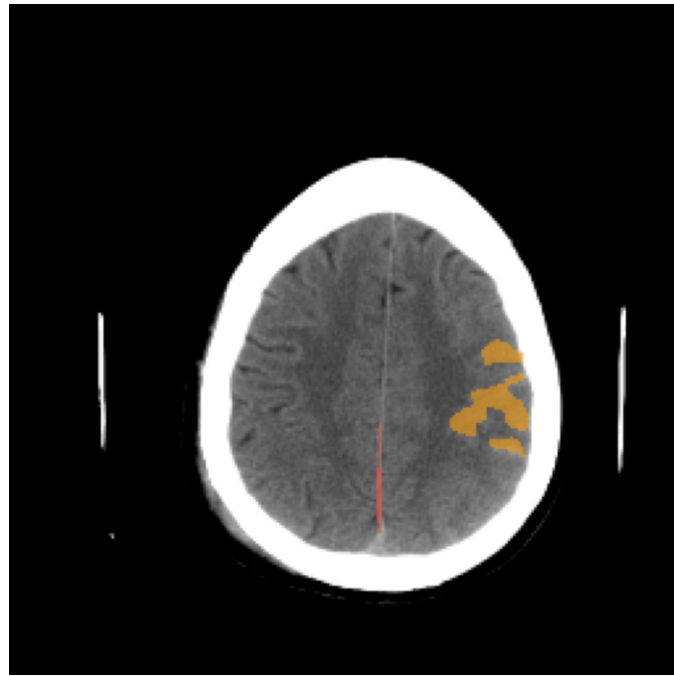

Patient: BHSD_0038
Dice: 0.0214 | IoU: 0.0108
Prec: 0.0148 | Rec: 0.0387 | Spec: 0.9986
TP: 91 | FP: 6055 | FN: 2261 | TN: 4185897
GT Vol: 2352 | Pred Vol: 6146
Over-seg: +257.4% | Under-seg: -96.1%

Diagnosis:
Severe over-segmentation; spurious false-positive clusters present.

True Positive (TP)
False Positive (FP)
False Negative (FN)
Ground Truth

Coronal Image



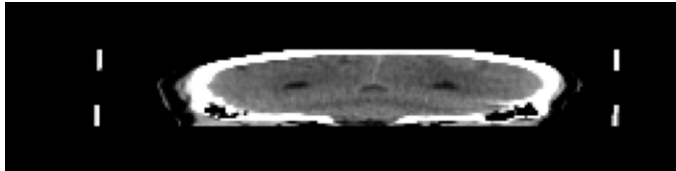

Coronal Ground Truth



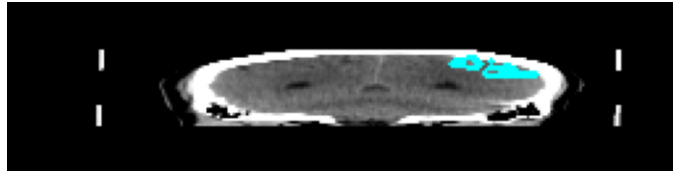

Coronal Eval Composite



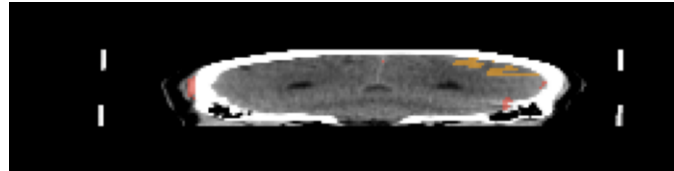

Sagittal Image



Sagittal Ground Truth



Sagittal Eval Composite

