Axial Image



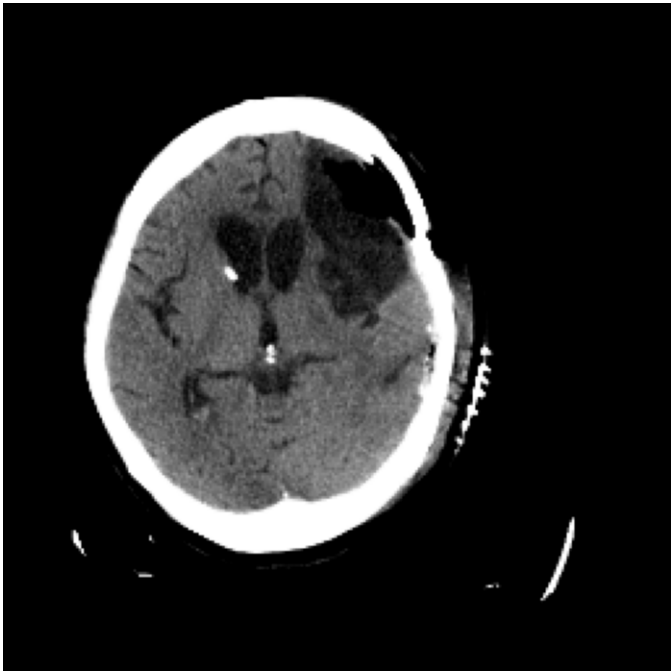

Axial Ground Truth



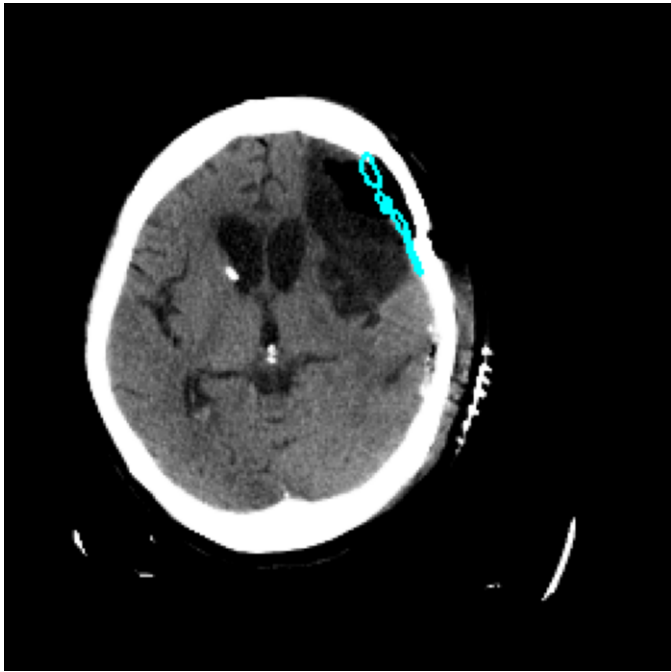

Axial Eval Composite



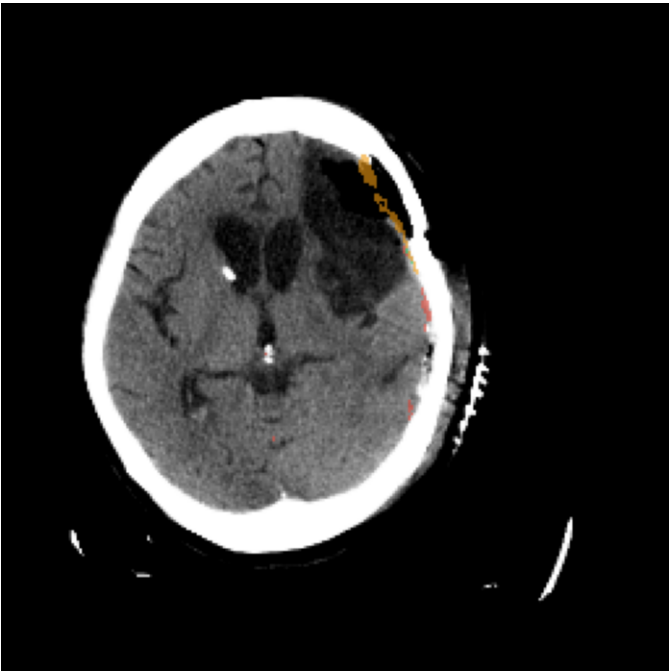

Patient: BHSD_0042
Dice: 0.1191 | IoU: 0.0633
Prec: 0.0972 | Rec: 0.1537 | Spec: 0.9999
TP: 63 | FP: 585 | FN: 347 | TN: 4193309
GT Vol: 410 | Pred Vol: 648
Over-seg: +142.7% | Under-seg: -84.6%

Diagnosis:
Model struggled to segment small lesion structure.

- True Positive (TP)
- False Positive (FP)
- False Negative (FN)
- Ground Truth

Coronal Image



Coronal Ground Truth



Coronal Eval Composite



Sagittal Image



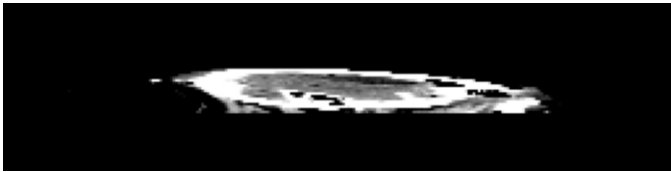

Sagittal Ground Truth



Sagittal Eval Composite

