Axial Image



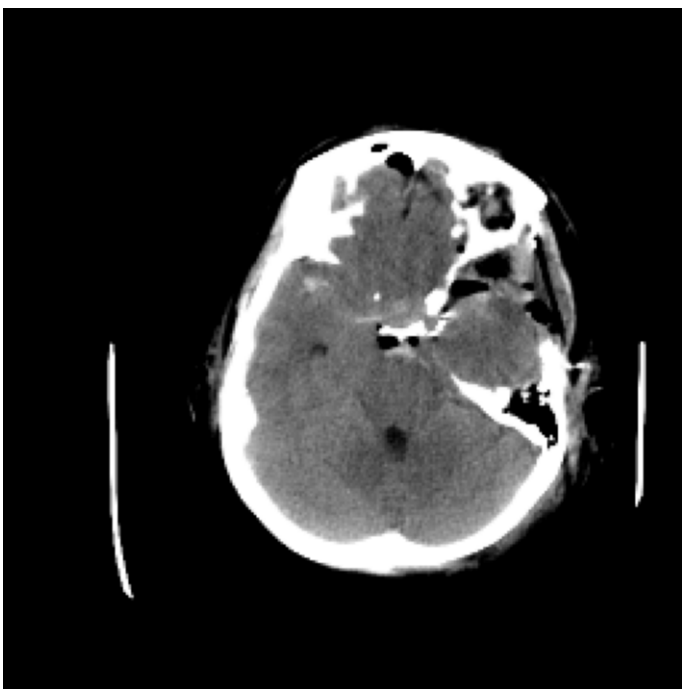

Axial Ground Truth



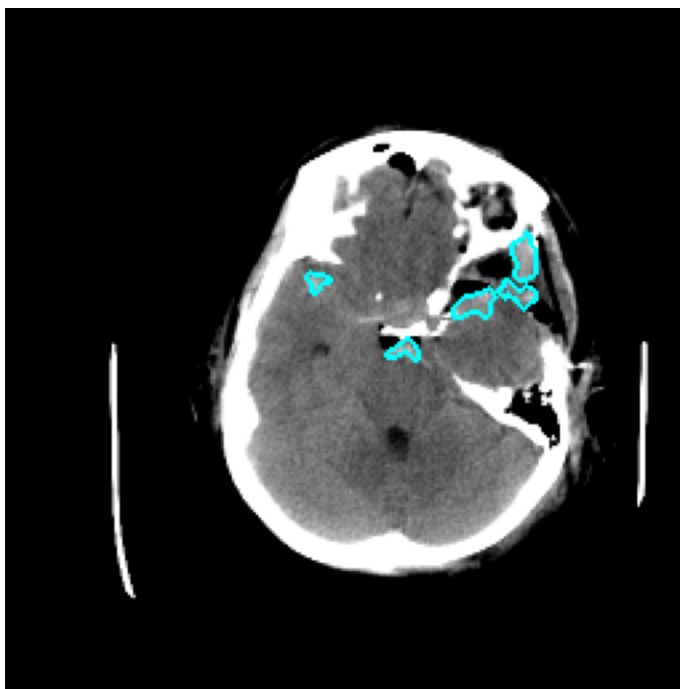

Axial Eval Composite



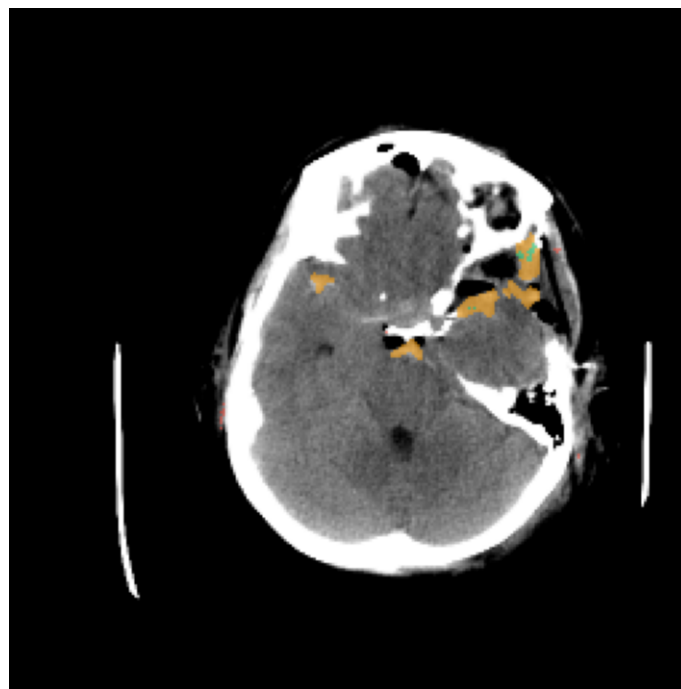

Patient: BHSD_0044
 Dice: 0.0300 | IoU: 0.0152
 Prec: 0.0480 | Rec: 0.0219 | Spec: 0.9998
 TP: 48 | FP: 953 | FN: 2147 | TN: 4191156
 GT Vol: 2195 | Pred Vol: 1001
 Over-seg: +43.4% | Under-seg: -97.8%

Diagnosis:
 Severe under-segmentation; missed significant hemorrhage portions.

True Positive (TP)
 False Positive (FP)
 False Negative (FN)
 Ground Truth

Coronal Image



Coronal Ground Truth



Coronal Eval Composite



Sagittal Image



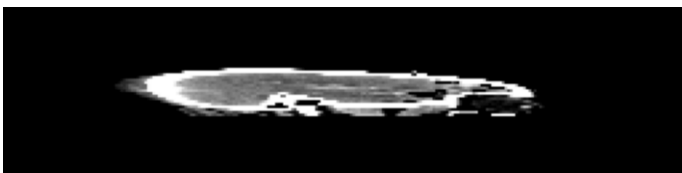

Sagittal Ground Truth



Sagittal Eval Composite

