Axial Image



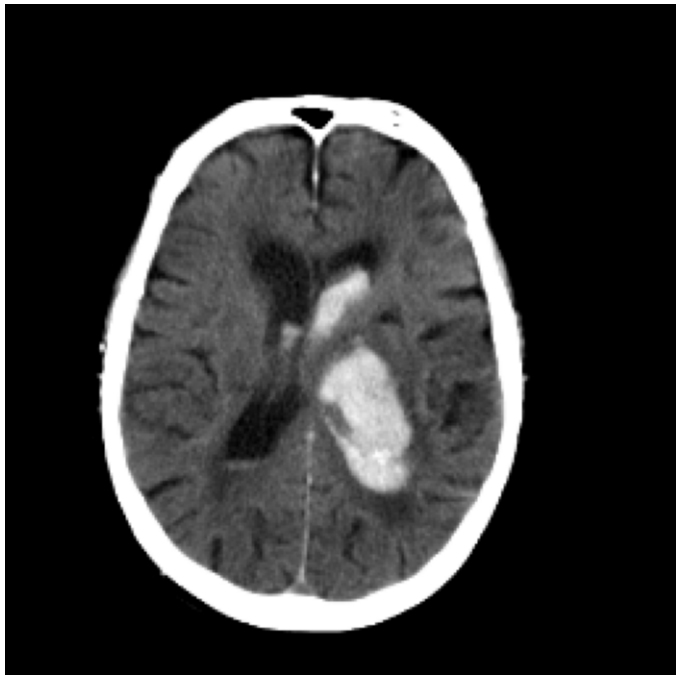

Axial Ground Truth



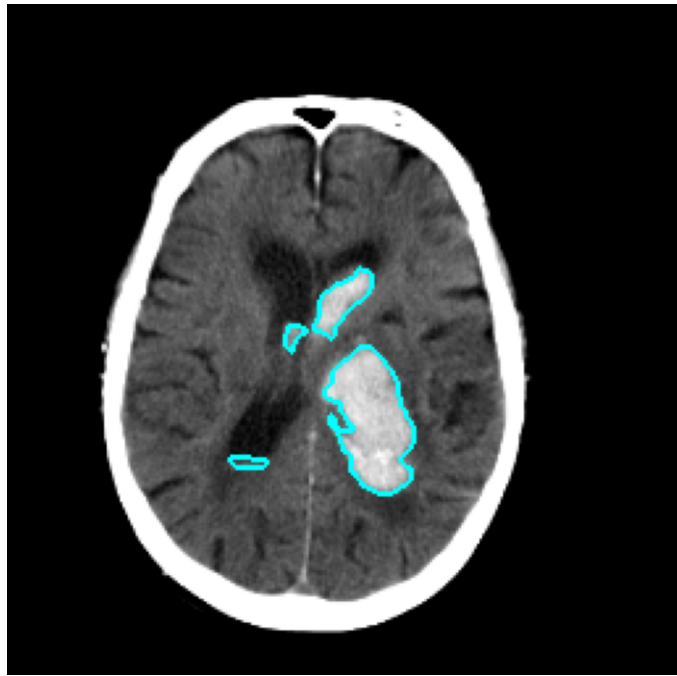

Axial Eval Composite

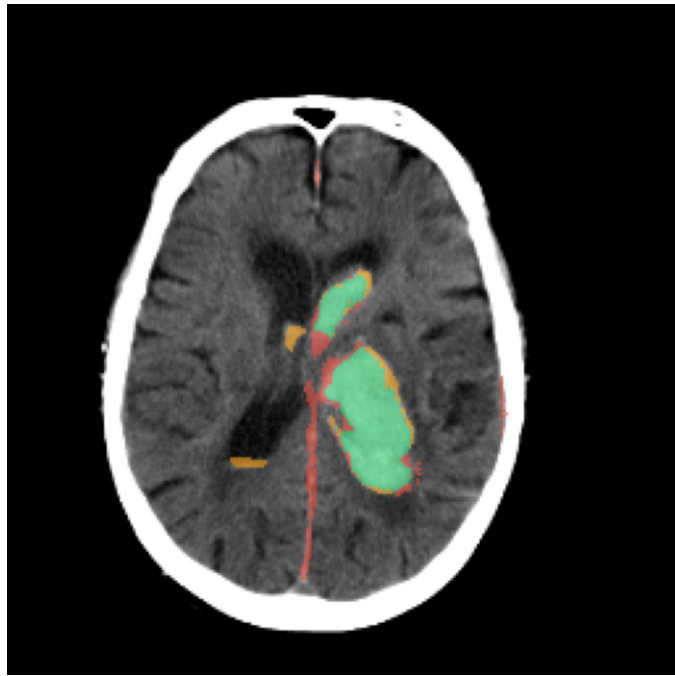

Patient: BHSD_0045
Dice: 0.6040 | IoU: 0.4327
Prec: 0.4717 | Rec: 0.8395 | Spec: 0.9977
TP: 8448 | FP: 9461 | FN: 1615 | TN: 4174780
GT Vol: 10063 | Pred Vol: 17909
Over-seg: +94.0% | Under-seg: -16.0%

Diagnosis:
Severe over-segmentation; spurious false-positive clusters present.

True Positive (TP)
False Positive (FP)
False Negative (FN)
Ground Truth

Coronal Image



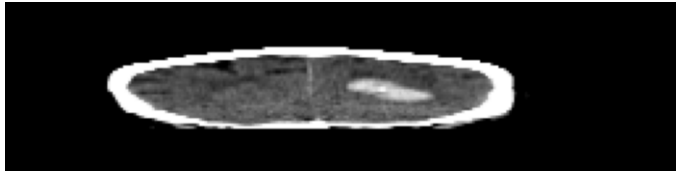

Coronal Ground Truth



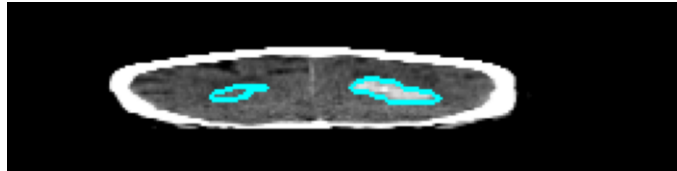

Coronal Eval Composite



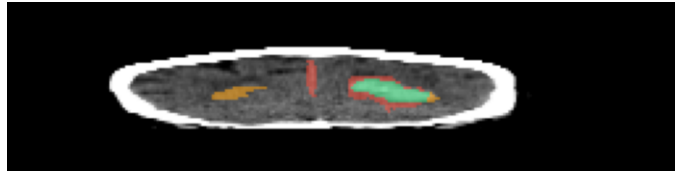

Sagittal Image



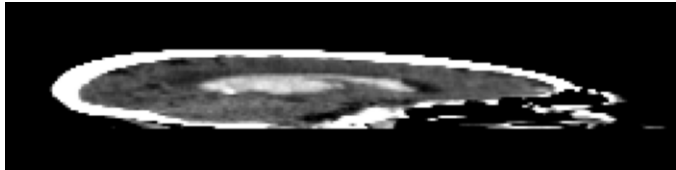

Sagittal Ground Truth



Sagittal Eval Composite

