Axial Image



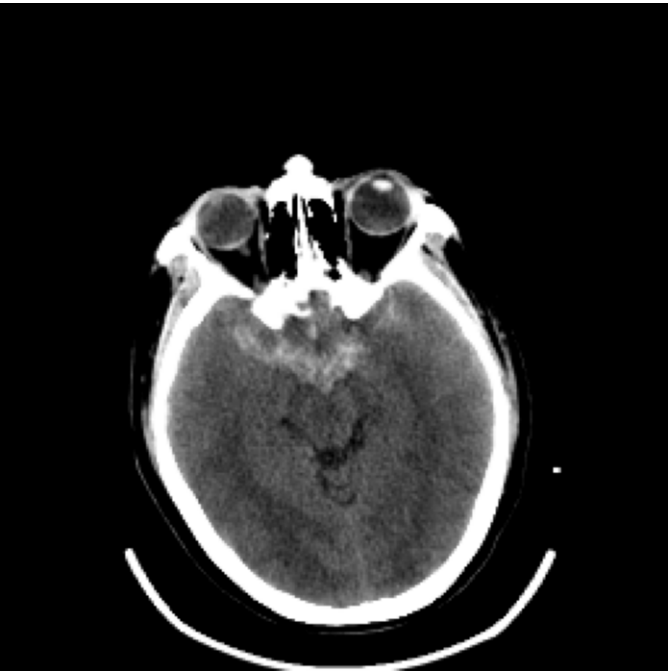

Axial Ground Truth



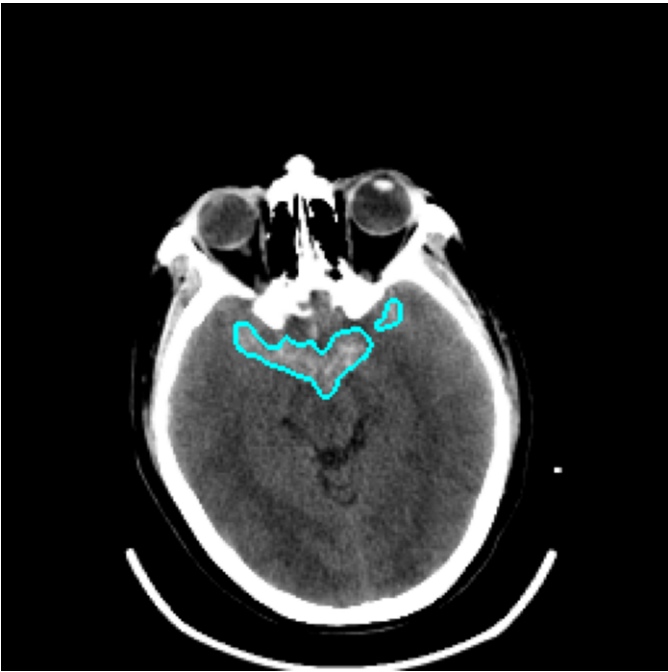

Axial Eval Composite

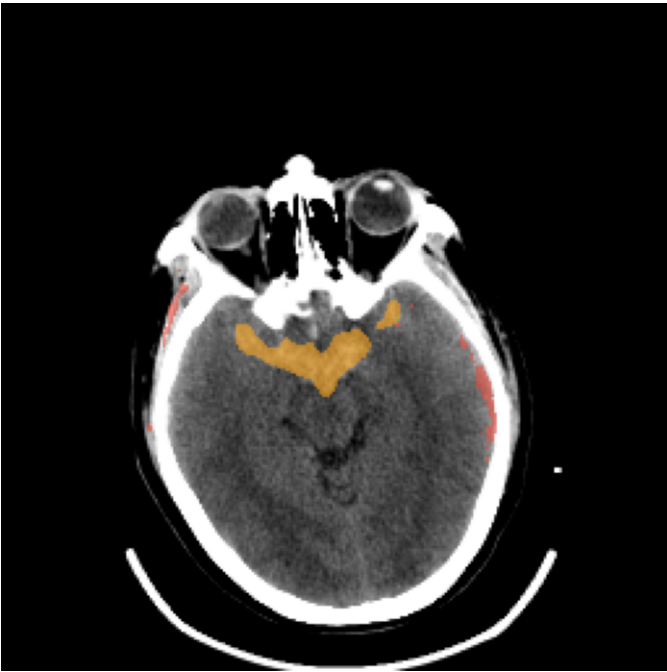

Patient: BHSD_0049
Dice: 0.0004 | IoU: 0.0002
Prec: 0.0002 | Rec: 0.0015 | Spec: 0.9988
TP: 1 | FP: 5002 | FN: 686 | TN: 4188615
GT Vol: 687 | Pred Vol: 5003
Over-seg: +728.1% | Under-seg: -99.9%

Diagnosis:
Model struggled to segment small lesion structure.

- True Positive (TP)
- False Positive (FP)
- False Negative (FN)
- Ground Truth

Coronal Image



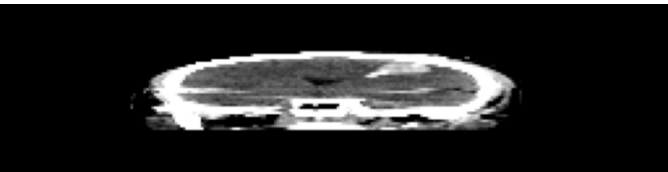

Coronal Ground Truth



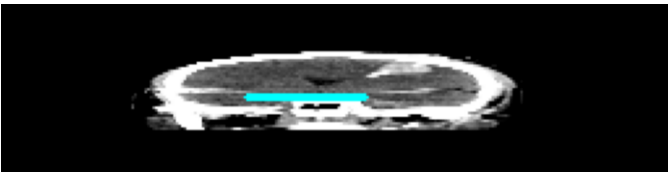

Coronal Eval Composite



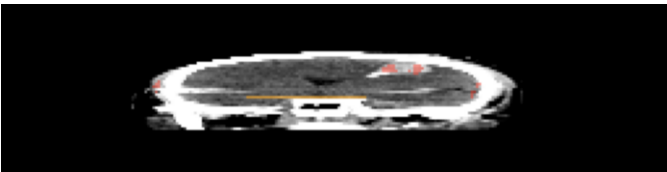

Sagittal Image



Sagittal Ground Truth



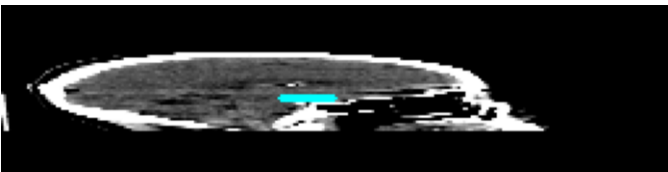

Sagittal Eval Composite

