Axial Image



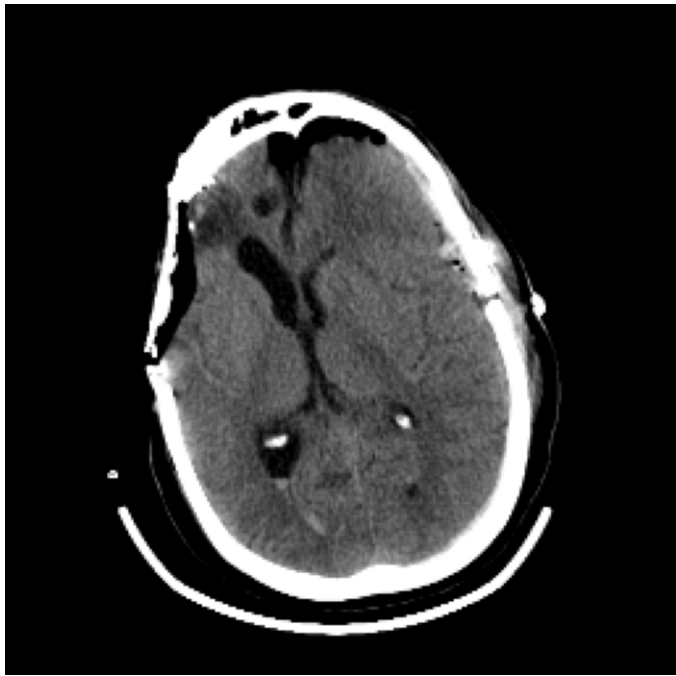

Axial Ground Truth



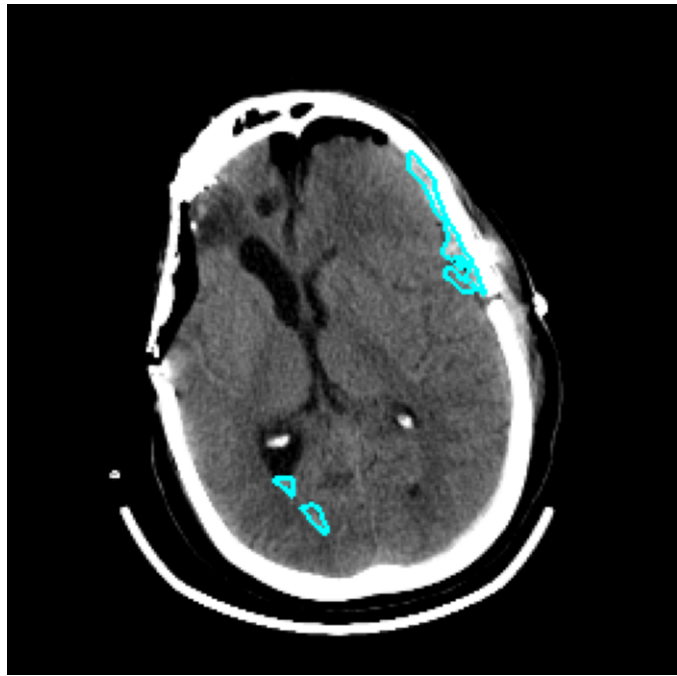

Axial Eval Composite

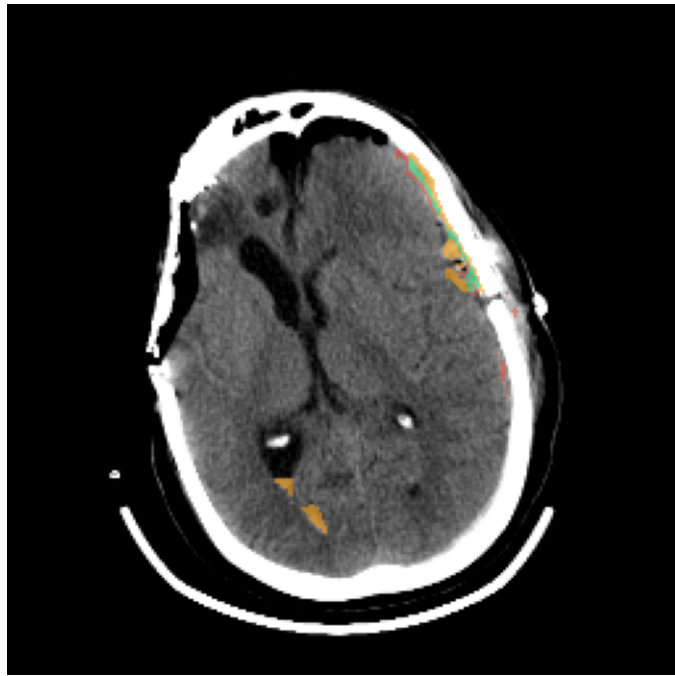

Patient: BHSD_0051
Dice: 0.2087 | IoU: 0.1165
Prec: 0.1964 | Rec: 0.2226 | Spec: 0.9994
TP: 604 | FP: 2471 | FN: 2109 | TN: 4189120
GT Vol: 2713 | Pred Vol: 3075
Over-seg: +91.1% | Under-seg: -77.7%

Diagnosis:
Severe over-segmentation; spurious false-positive clusters present.

True Positive (TP)
False Positive (FP)
False Negative (FN)
Ground Truth

Coronal Image



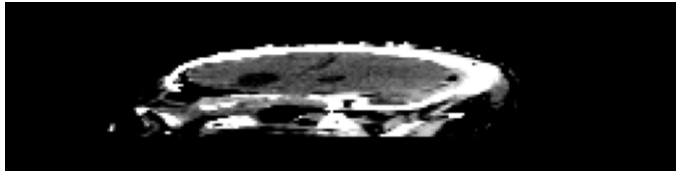

Coronal Ground Truth



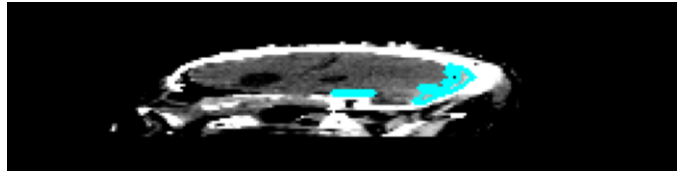

Coronal Eval Composite



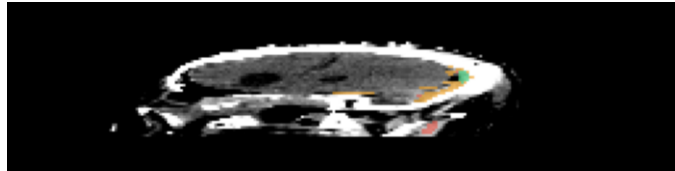

Sagittal Image



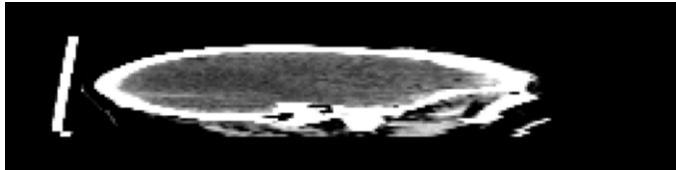

Sagittal Ground Truth



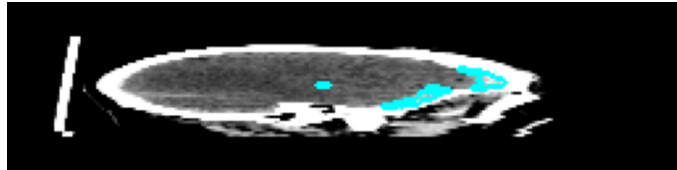

Sagittal Eval Composite

