Axial Image



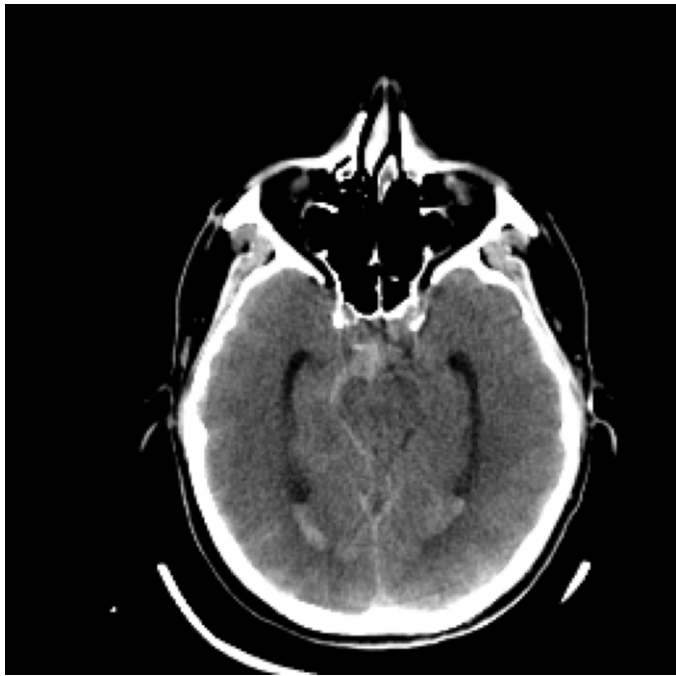

Axial Ground Truth



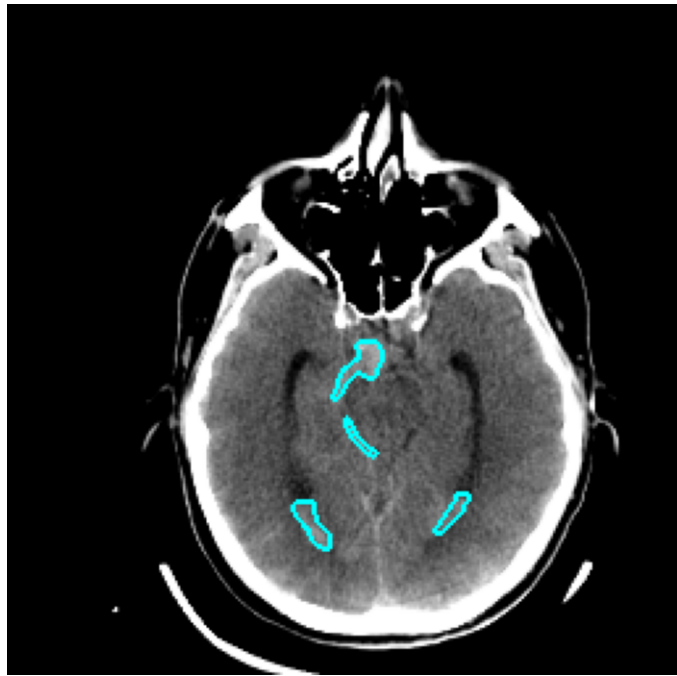

Axial Eval Composite

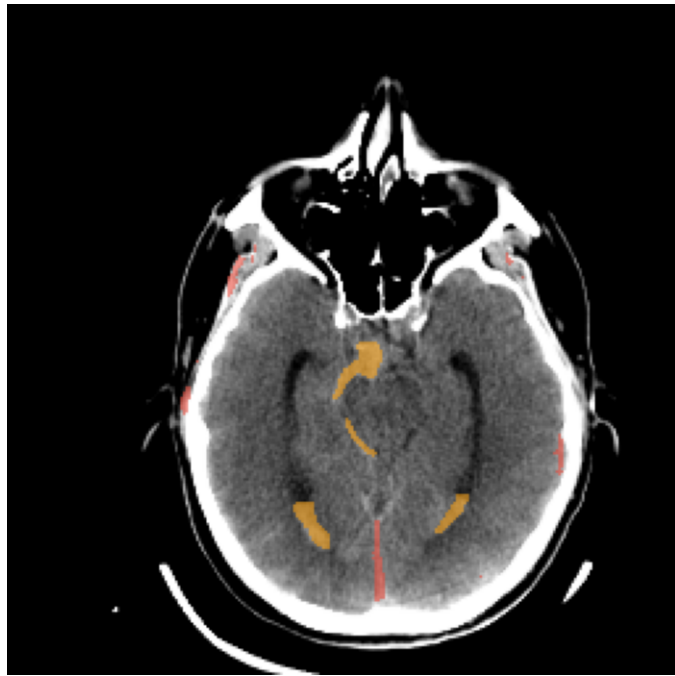

Patient: BHSD\_0056  
Dice: 0.0022 | IoU: 0.0011  
Prec: 0.0014 | Rec: 0.0055 | Spec: 0.9989  
TP: 6 | FP: 4418 | FN: 1094 | TN: 4188786  
GT Vol: 1100 | Pred Vol: 4424  
Over-seg: +401.6% | Under-seg: -99.5%

Diagnosis:  
Severe over-segmentation; spurious false-positive clusters present.

True Positive (TP)  
False Positive (FP)  
False Negative (FN)  
Ground Truth

Coronal Image



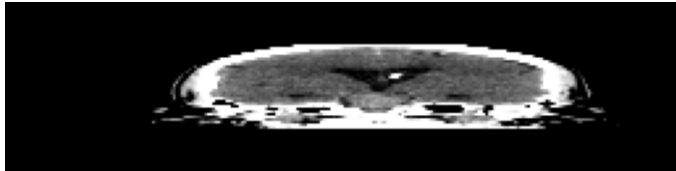

Coronal Ground Truth



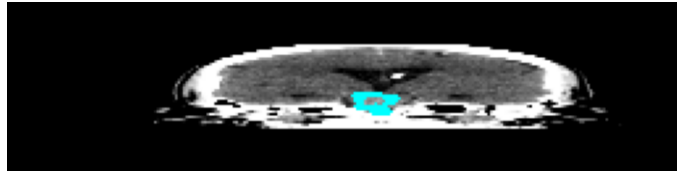

Coronal Eval Composite



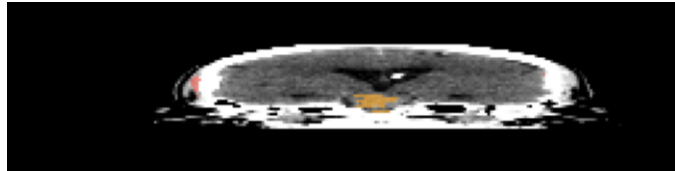

Sagittal Image



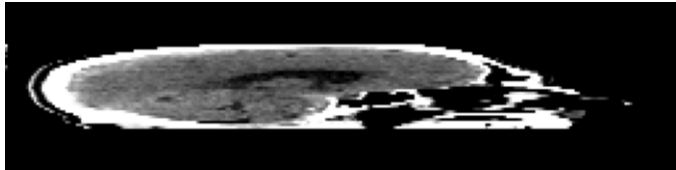

Sagittal Ground Truth



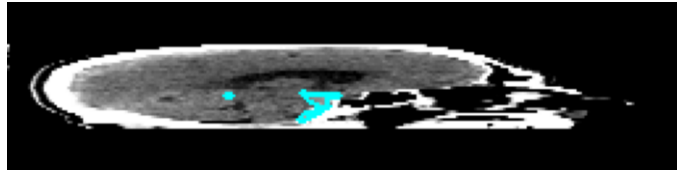

Sagittal Eval Composite

