Axial Image



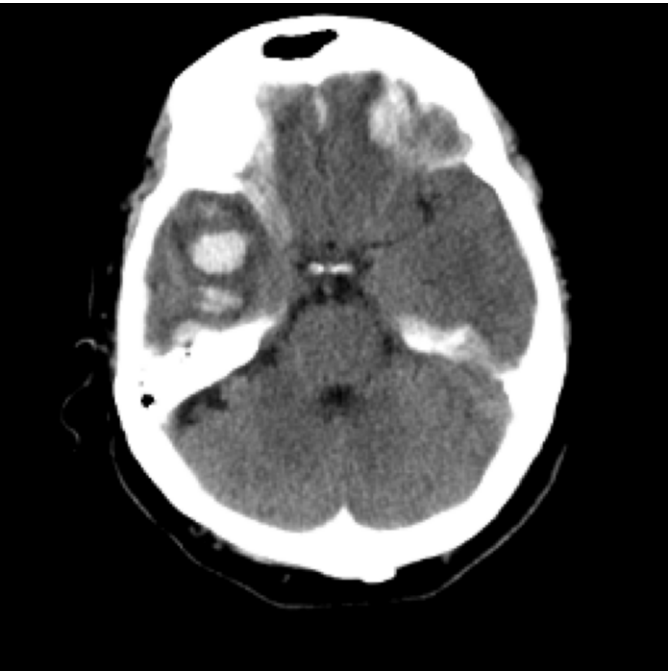

Axial Ground Truth



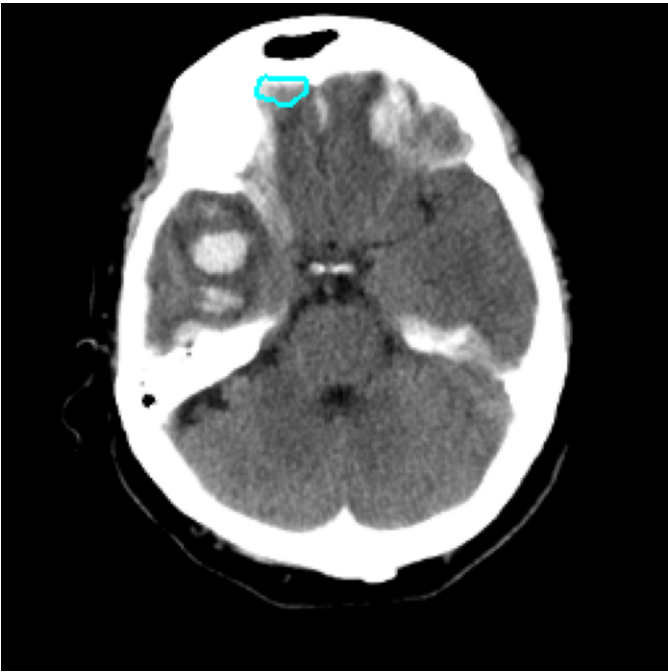

Axial Eval Composite



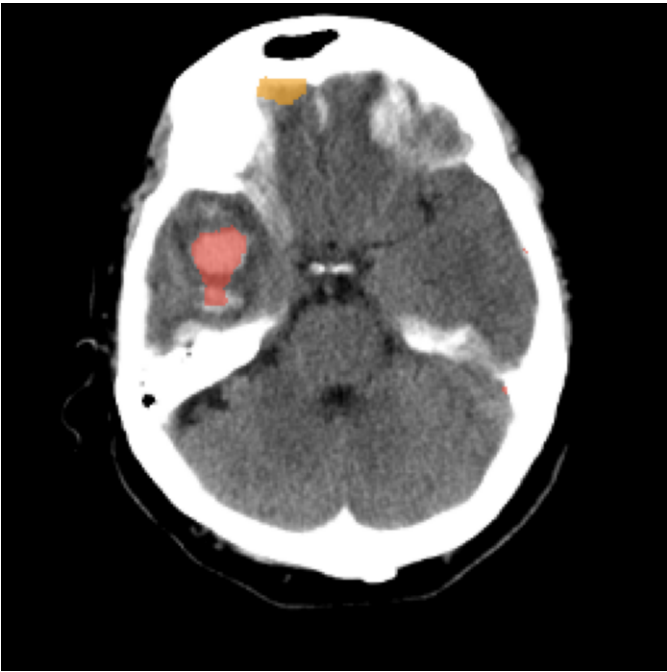

Patient: BHSD_0058
Dice: 0.0000 | IoU: 0.0000
Prec: 0.0000 | Rec: 0.0000 | Spec: 0.9992
TP: 0 | FP: 3359 | FN: 211 | TN: 4190734
GT Vol: 211 | Pred Vol: 3359
Over-seg: +1591.9% | Under-seg: -100.0%

Diagnosis:
Model struggled to segment small lesion structure.

- True Positive (TP)
- False Positive (FP)
- False Negative (FN)
- Ground Truth

Coronal Image



Coronal Ground Truth



Coronal Eval Composite



Sagittal Image



Sagittal Ground Truth



Sagittal Eval Composite

