Axial Image



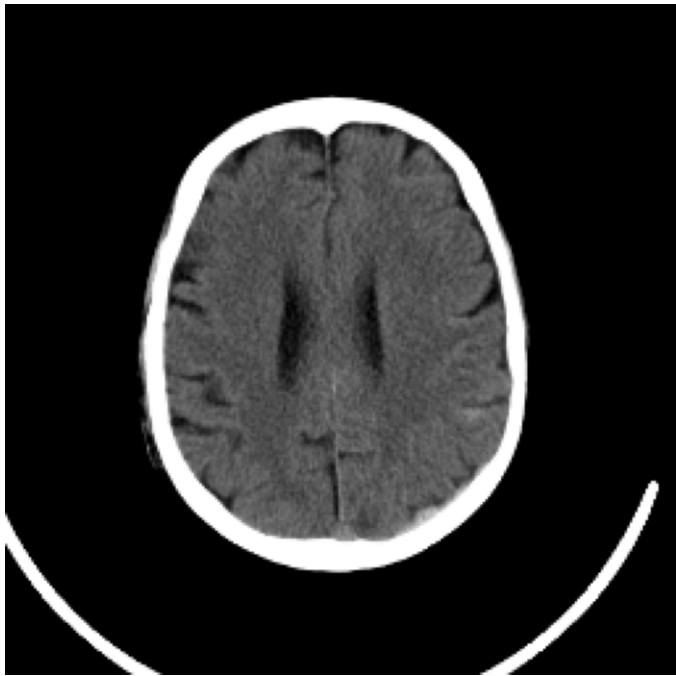

Axial Ground Truth



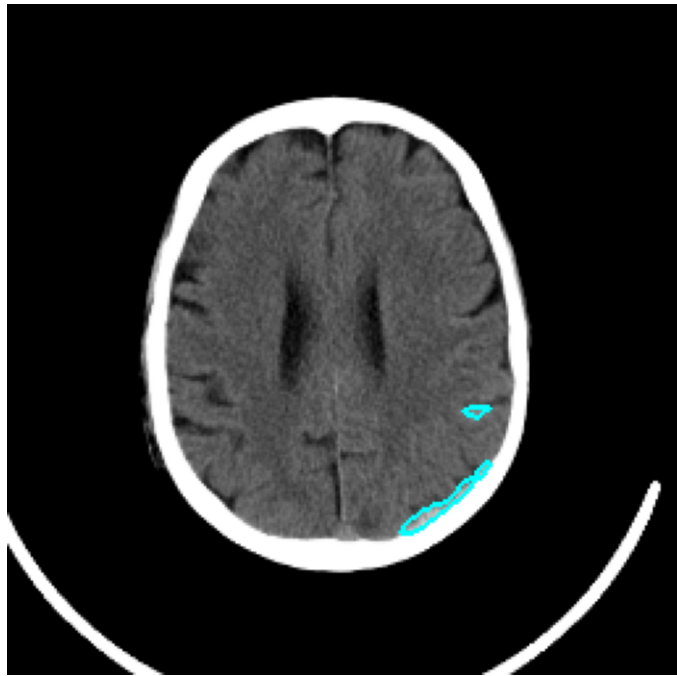

Axial Eval Composite

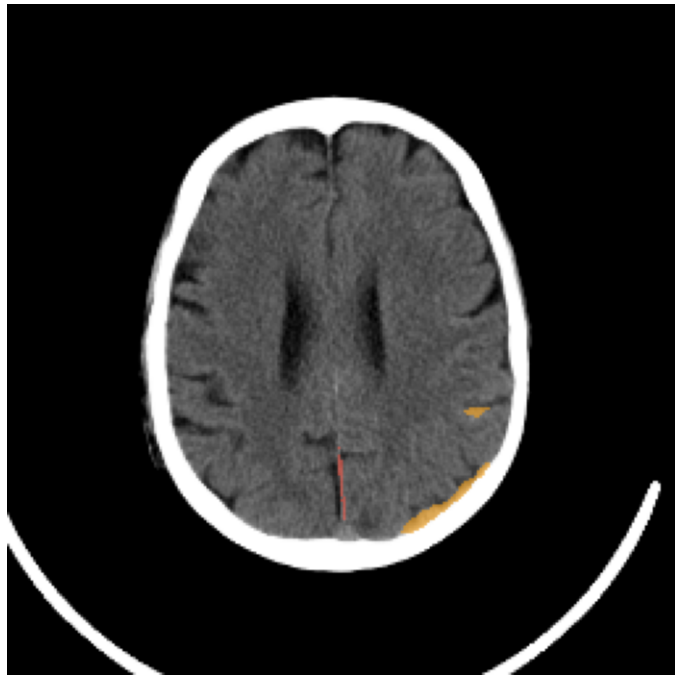

Patient: BHSD_0059
Dice: 0.0000 | IoU: 0.0000
Prec: 0.0000 | Rec: 0.0000 | Spec: 0.9990
TP: 0 | FP: 4229 | FN: 1249 | TN: 4188826
GT Vol: 1249 | Pred Vol: 4229
Over-seg: +338.6% | Under-seg: -100.0%

Diagnosis:
Severe over-segmentation; spurious false-positive clusters present.

- True Positive (TP)
- False Positive (FP)
- False Negative (FN)
- Ground Truth

Coronal Image



Coronal Ground Truth



Coronal Eval Composite



Sagittal Image



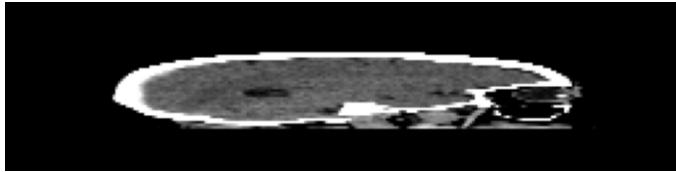

Sagittal Ground Truth



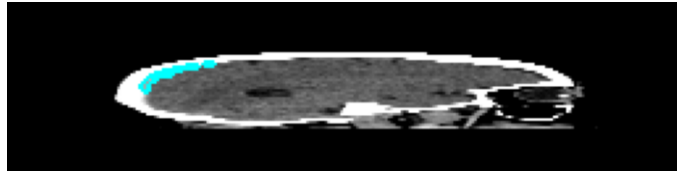

Sagittal Eval Composite

