Axial Image



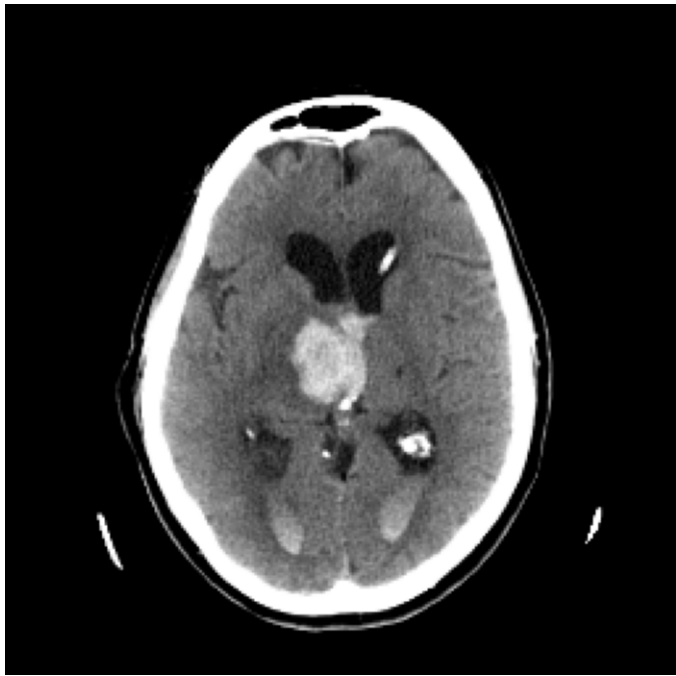

Axial Ground Truth



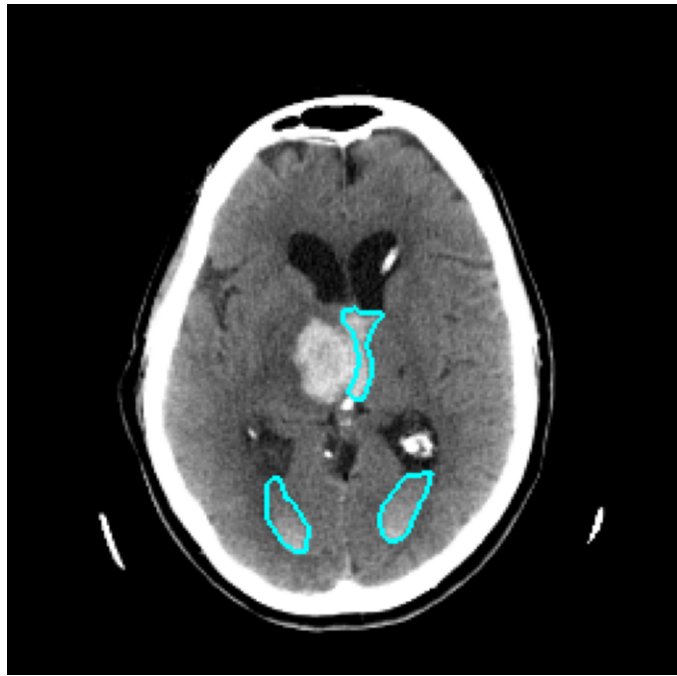

Axial Eval Composite

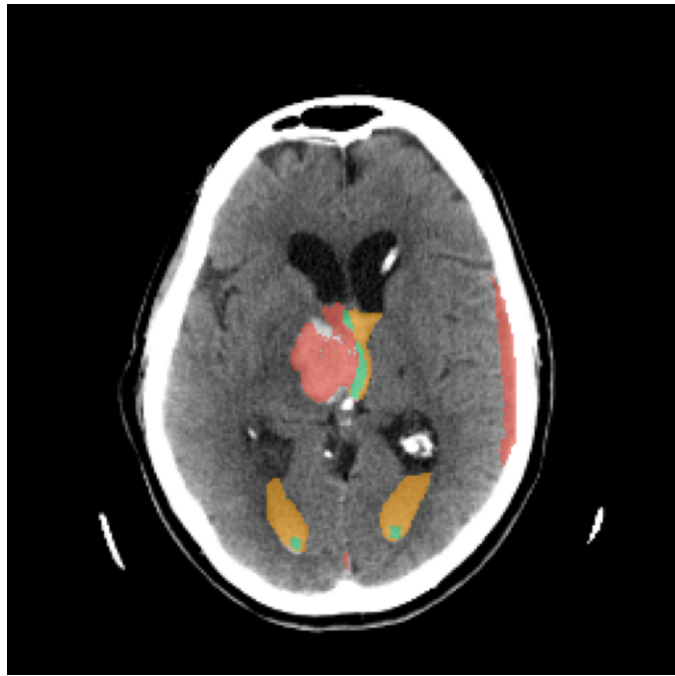

Patient: BHSD_0065
Dice: 0.1865 | IoU: 0.1028
Prec: 0.1570 | Rec: 0.2297 | Spec: 0.9986
TP: 1121 | FP: 6020 | FN: 3759 | TN: 4183404
GT Vol: 4880 | Pred Vol: 7141
Over-seg: +123.4% | Under-seg: -77.0%

Diagnosis:
Severe over-segmentation; spurious false-positive clusters present.

True Positive (TP)
False Positive (FP)
False Negative (FN)
Ground Truth

Coronal Image



Coronal Ground Truth



Coronal Eval Composite



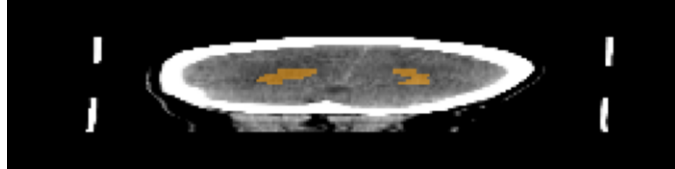

Sagittal Image



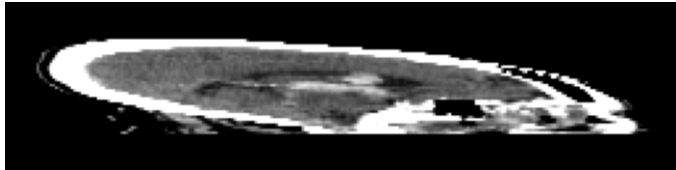

Sagittal Ground Truth



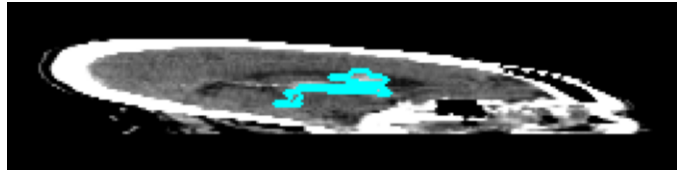

Sagittal Eval Composite

