Axial Image



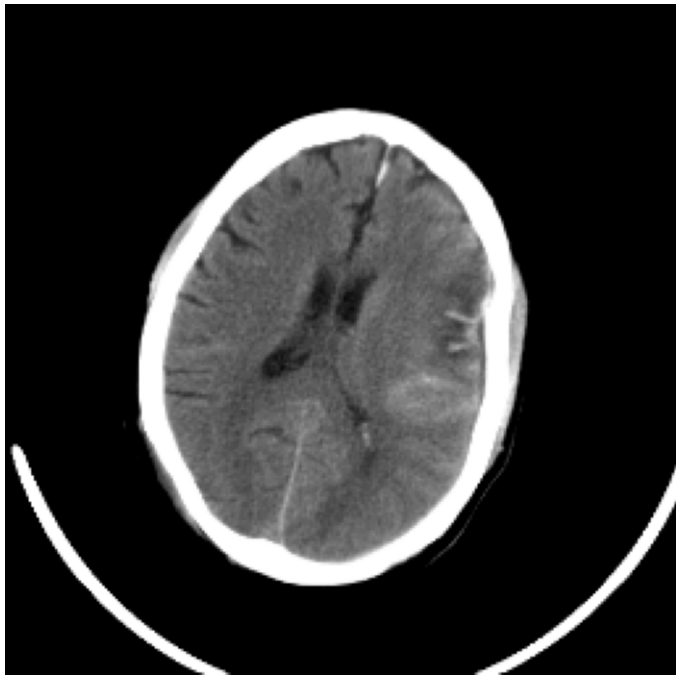

Axial Ground Truth



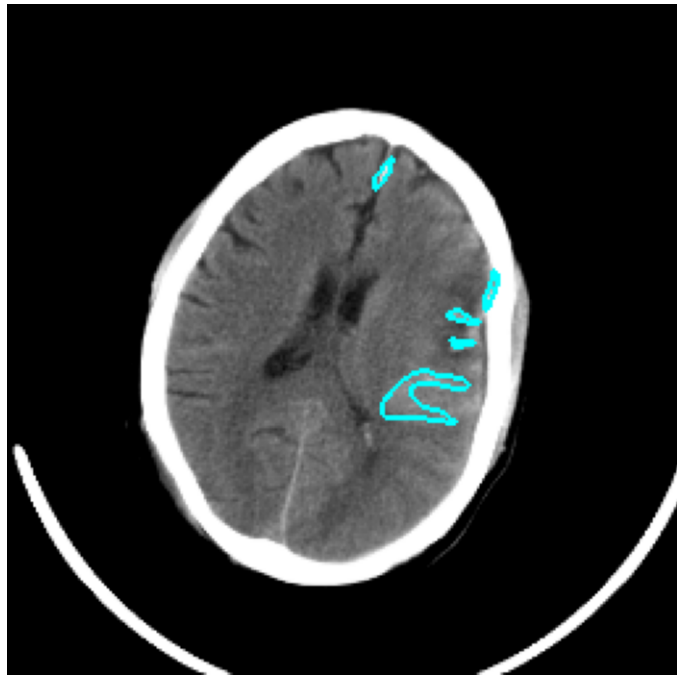

Axial Eval Composite

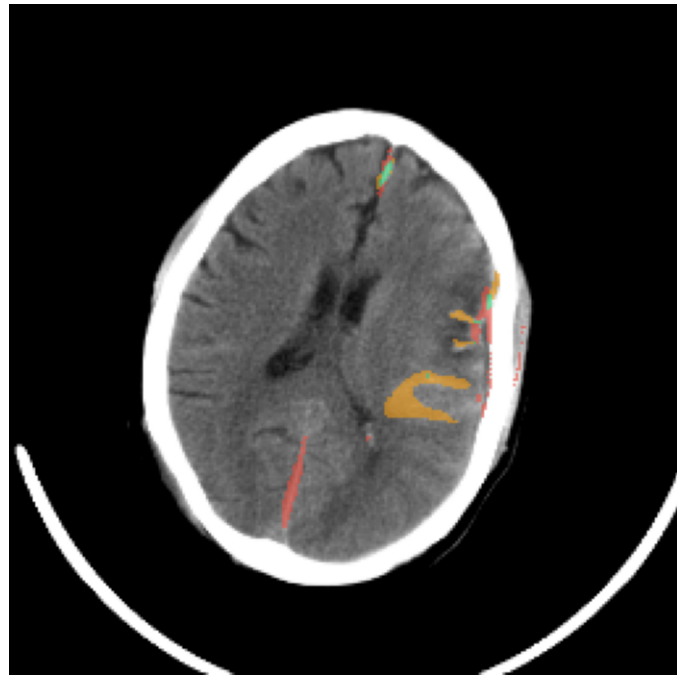

Patient: BHSD_0068
Dice: 0.0469 | IoU: 0.0240
Prec: 0.0348 | Rec: 0.0719 | Spec: 0.9982
TP: 267 | FP: 7407 | FN: 3447 | TN: 4183183
GT Vol: 3714 | Pred Vol: 7674
Over-seg: +199.4% | Under-seg: -92.8%

Diagnosis:
Severe over-segmentation; spurious false-positive clusters present.

- True Positive (TP)
- False Positive (FP)
- False Negative (FN)
- Ground Truth

Coronal Image



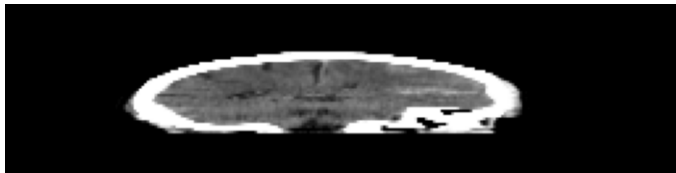

Coronal Ground Truth



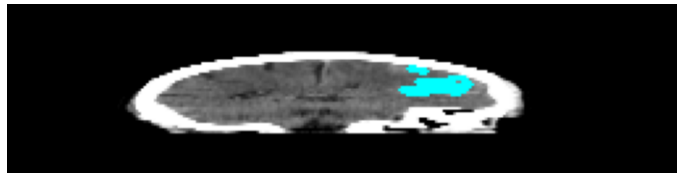

Coronal Eval Composite



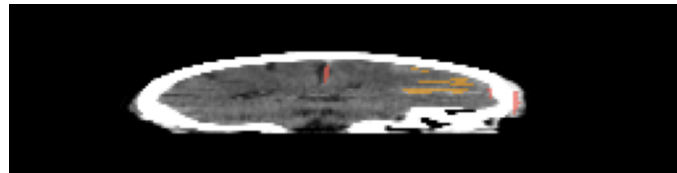

Sagittal Image



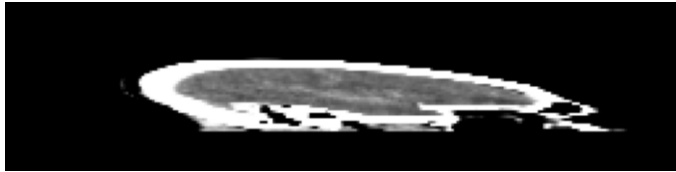

Sagittal Ground Truth



Sagittal Eval Composite

