Axial Image



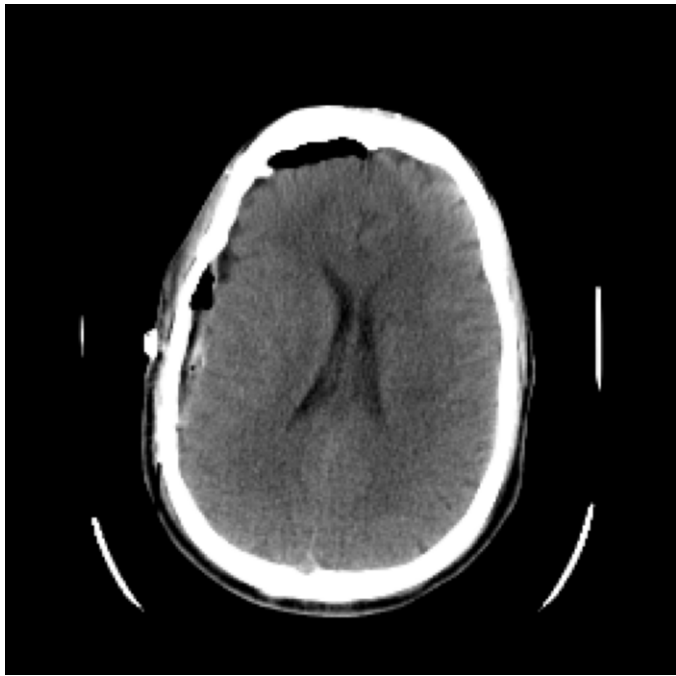

Axial Ground Truth



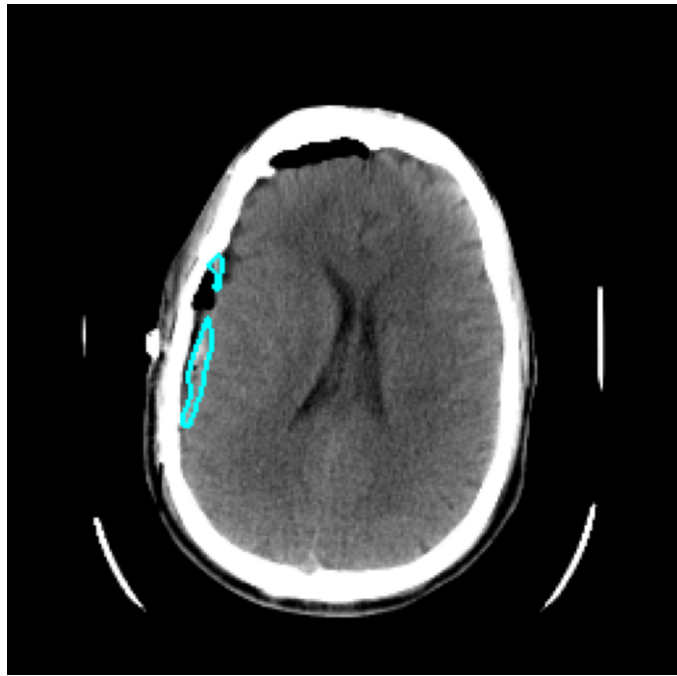

Axial Eval Composite



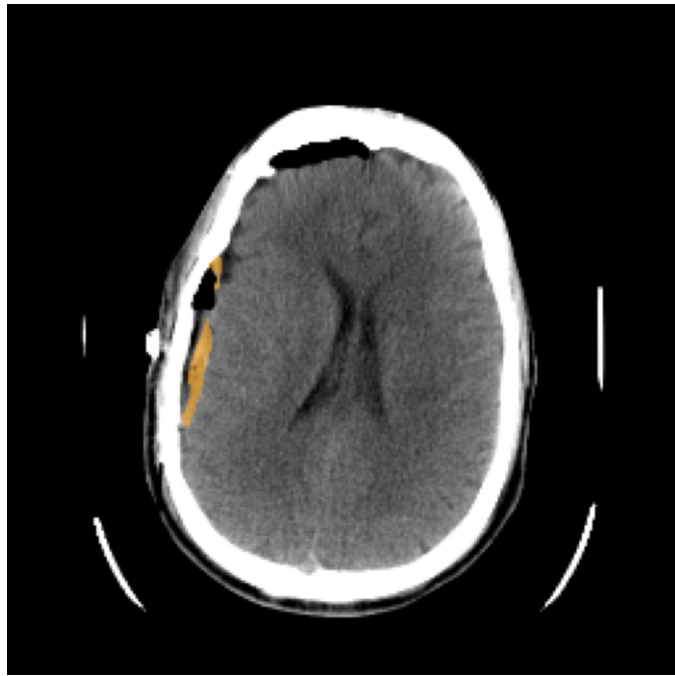

Patient: BHSD_0069
Dice: 0.0020 | IoU: 0.0010
Prec: 0.0012 | Rec: 0.0052 | Spec: 0.9988
TP: 6 | FP: 4892 | FN: 1138 | TN: 4188268
GT Vol: 1144 | Pred Vol: 4898
Over-seg: +427.6% | Under-seg: -99.5%

Diagnosis:
Severe over-segmentation; spurious false-positive clusters present.

True Positive (TP)
False Positive (FP)
False Negative (FN)
Ground Truth

Coronal Image



Coronal Ground Truth



Coronal Eval Composite



Sagittal Image



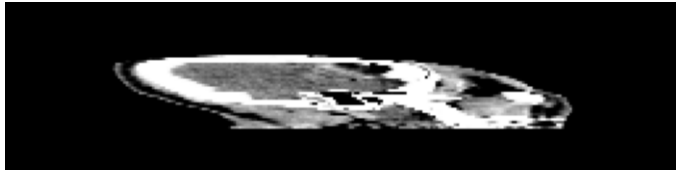

Sagittal Ground Truth



Sagittal Eval Composite

