Axial Image



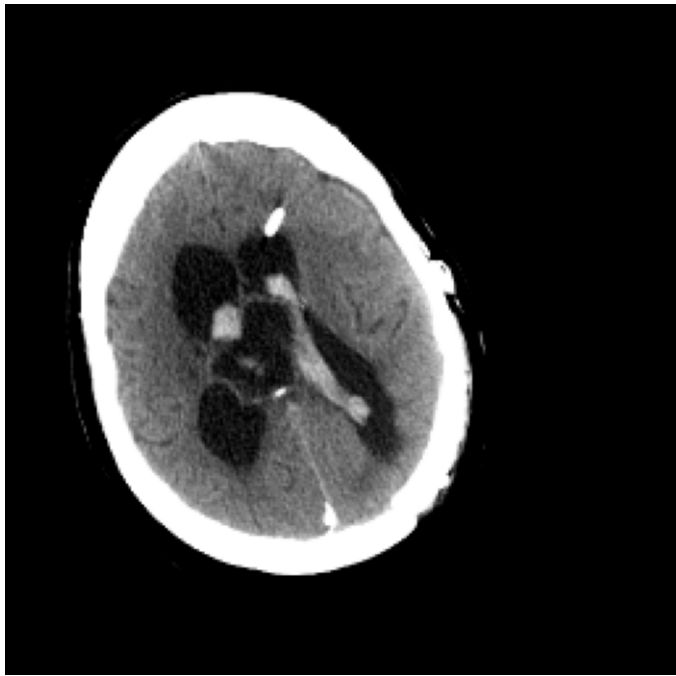

Axial Ground Truth



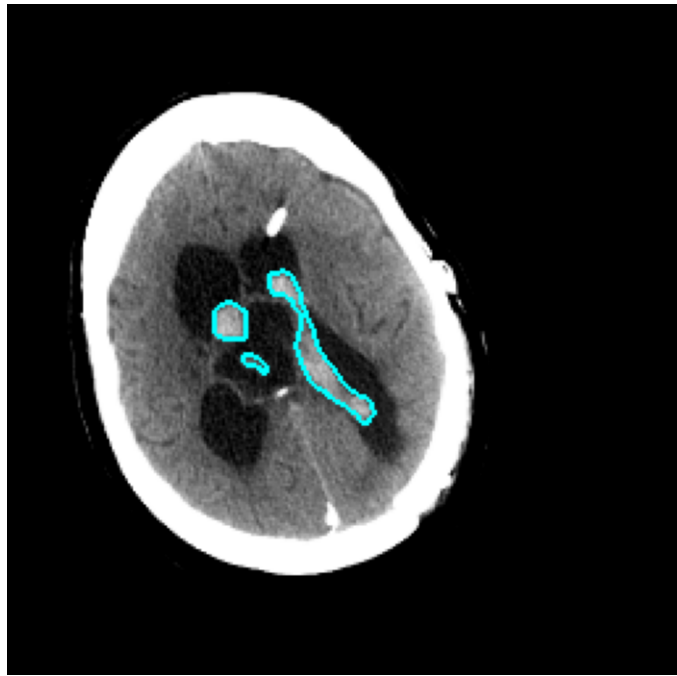

Axial Eval Composite

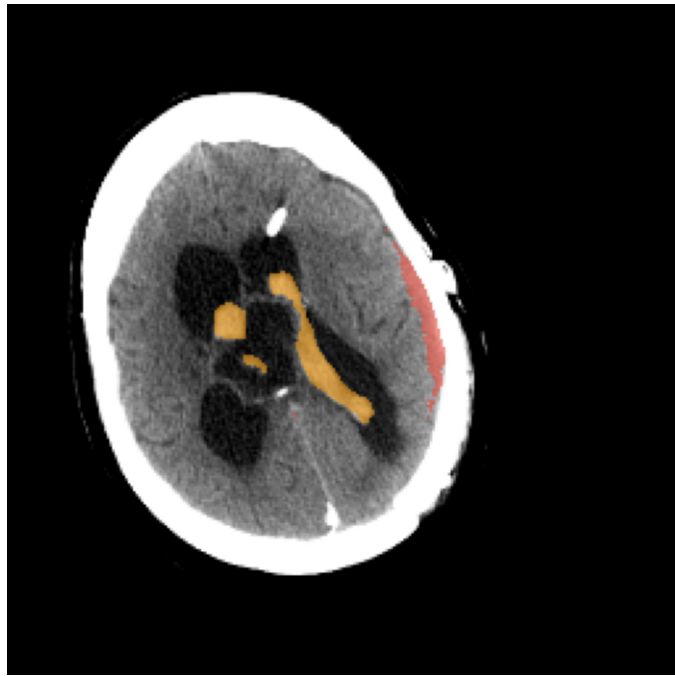

Patient: BHSD_0080
Dice: 0.0067 | IoU: 0.0034
Prec: 0.0048 | Rec: 0.0110 | Spec: 0.9984
TP: 32 | FP: 6579 | FN: 2886 | TN: 4184807
GT Vol: 2918 | Pred Vol: 6611
Over-seg: +225.5% | Under-seg: -98.9%

Diagnosis:
Severe over-segmentation; spurious false-positive clusters present.

True Positive (TP)
False Positive (FP)
False Negative (FN)
Ground Truth

Coronal Image



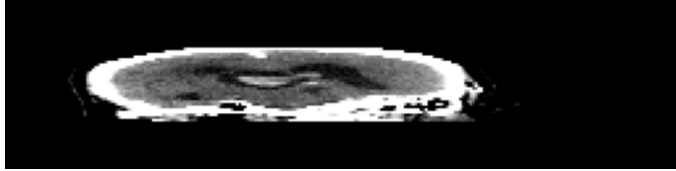

Coronal Ground Truth



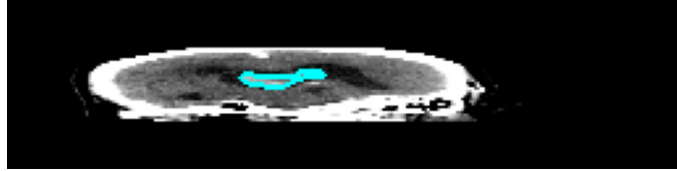

Coronal Eval Composite



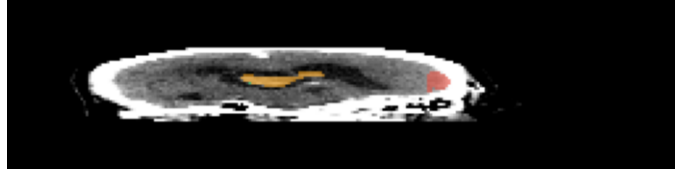

Sagittal Image



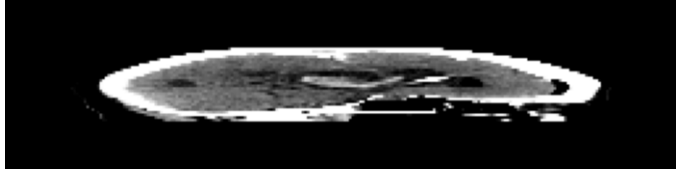

Sagittal Ground Truth



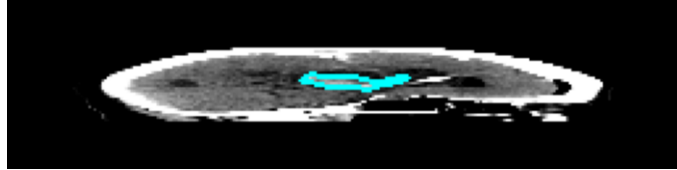

Sagittal Eval Composite

