Axial Image



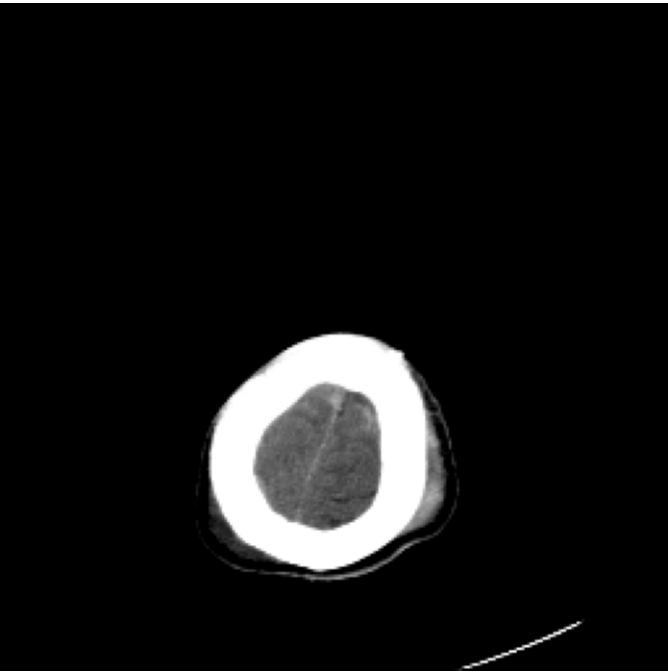

Axial Ground Truth



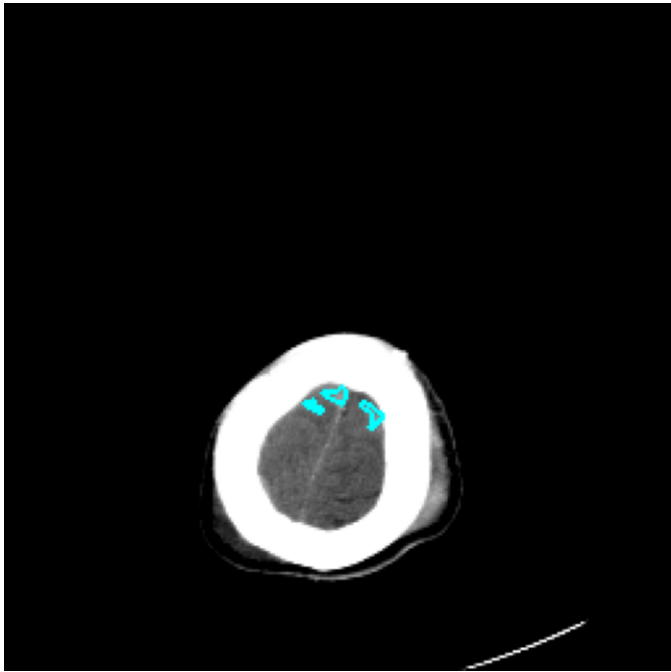

Axial Eval Composite

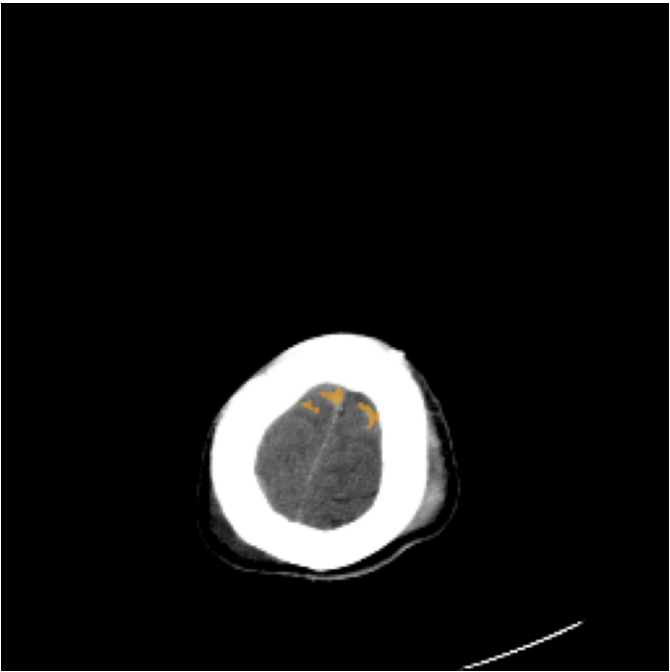

Patient: BHSD\_0081  
Dice: 0.0000 | IoU: 0.0000  
Prec: 0.0000 | Rec: 0.0000 | Spec: 0.9994  
TP: 0 | FP: 2426 | FN: 164 | TN: 4191714  
GT Vol: 164 | Pred Vol: 2426  
Over-seg: +1479.3% | Under-seg: -100.0%

Diagnosis:  
Model struggled to segment small lesion structure.

- True Positive (TP)
- False Positive (FP)
- False Negative (FN)
- Ground Truth

Coronal Image



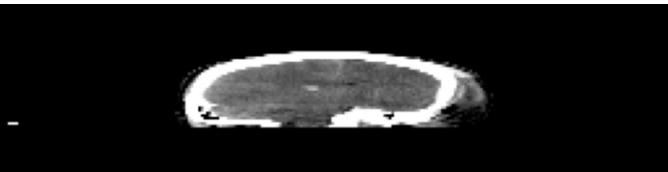

Coronal Ground Truth



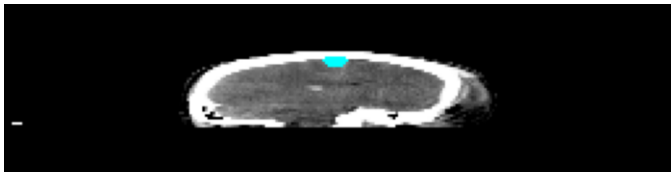

Coronal Eval Composite



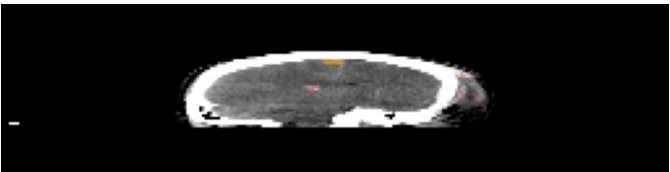

Sagittal Image



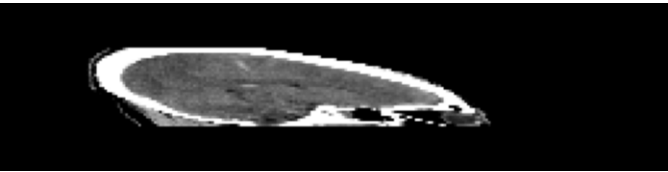

Sagittal Ground Truth



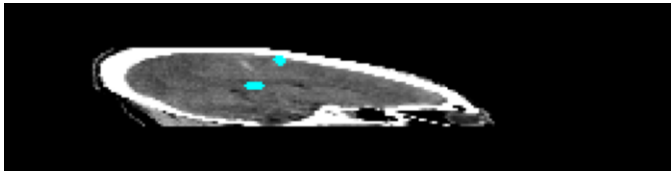

Sagittal Eval Composite

