Axial Image



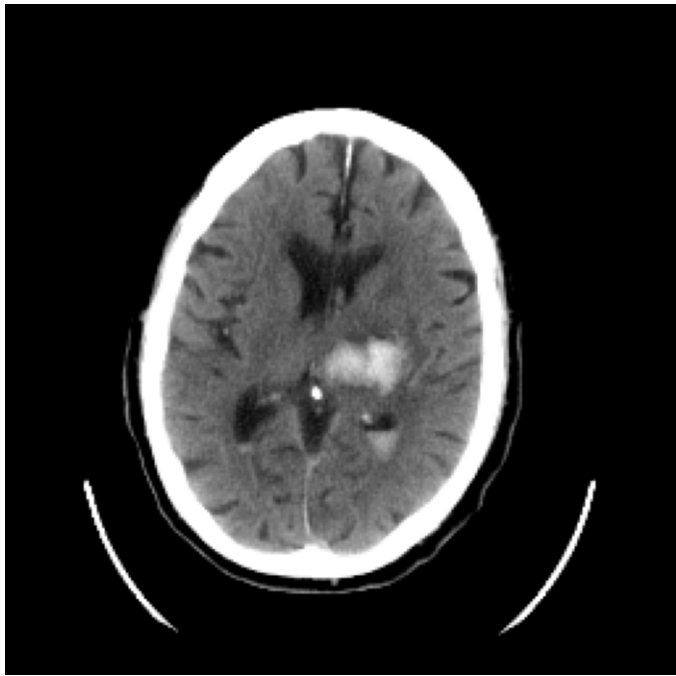

Axial Ground Truth



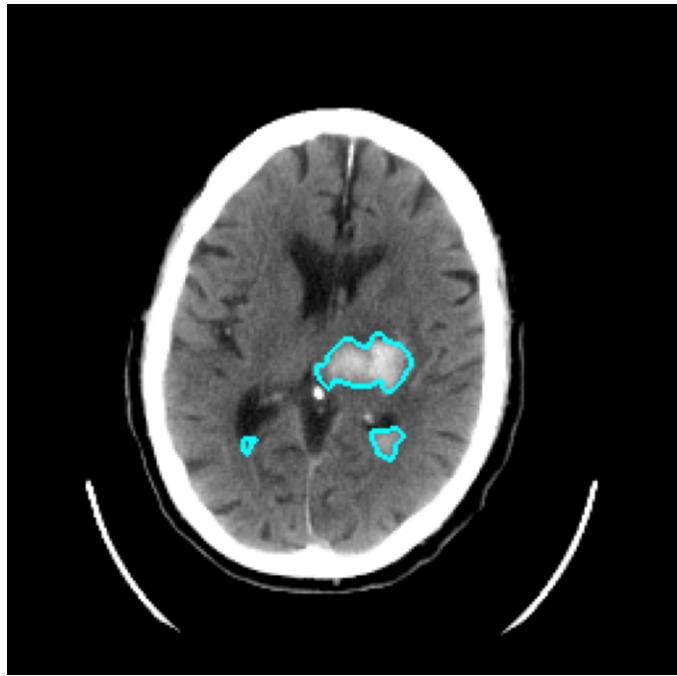

Axial Eval Composite



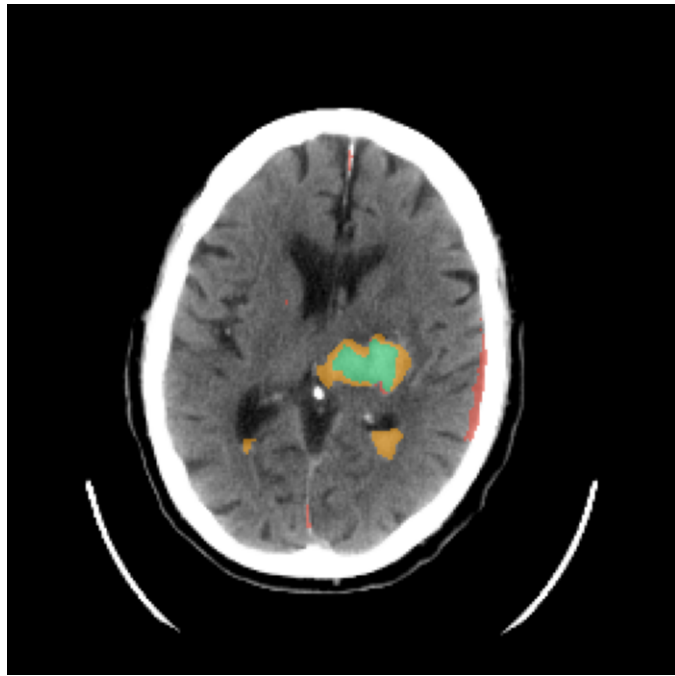

Patient: BHSD_0082
Dice: 0.3522 | IoU: 0.2138
Prec: 0.2855 | Rec: 0.4598 | Spec: 0.9992
TP: 1338 | FP: 3349 | FN: 1572 | TN: 4188045
GT Vol: 2910 | Pred Vol: 4687
Over-seg: +115.1% | Under-seg: -54.0%

Diagnosis:
Severe over-segmentation; spurious false-positive clusters present.

True Positive (TP)
False Positive (FP)
False Negative (FN)
Ground Truth

Coronal Image



Coronal Ground Truth



Coronal Eval Composite



Sagittal Image



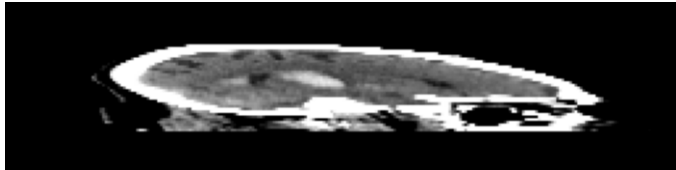

Sagittal Ground Truth



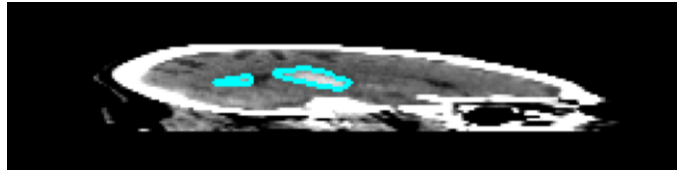

Sagittal Eval Composite

