Axial Image



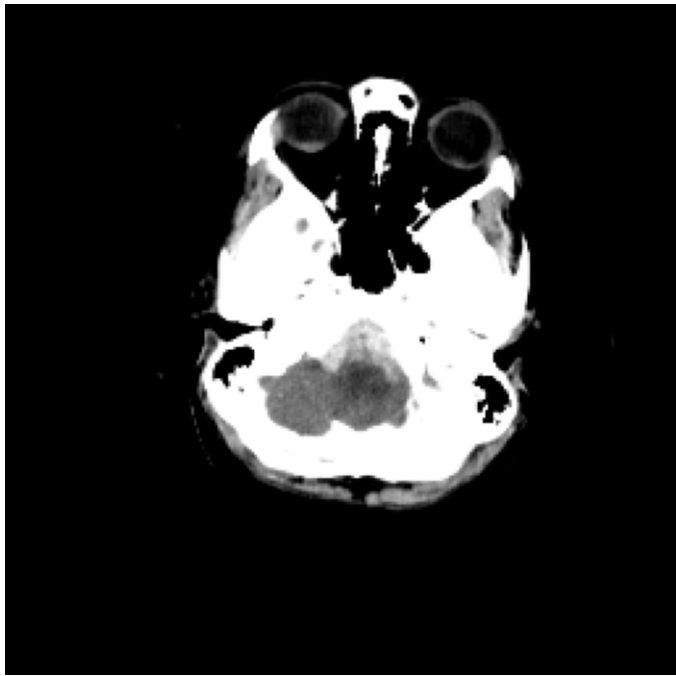

Axial Ground Truth



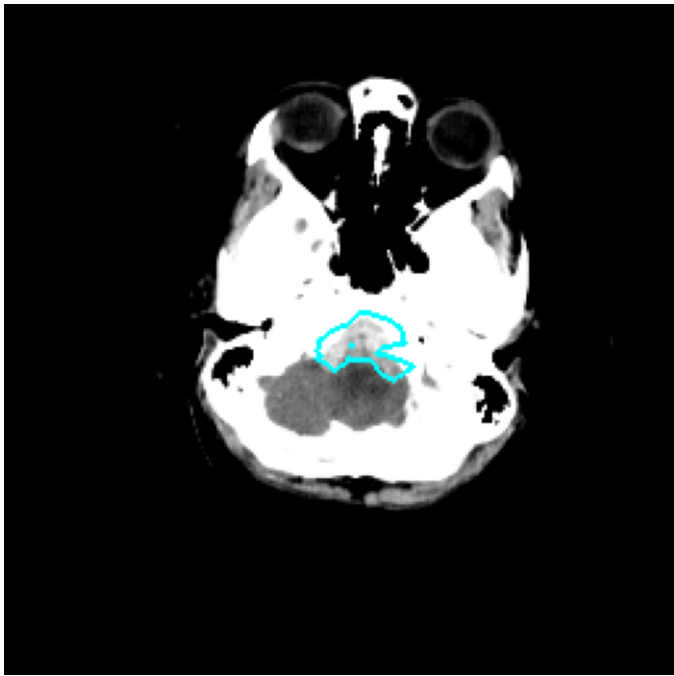

Axial Eval Composite

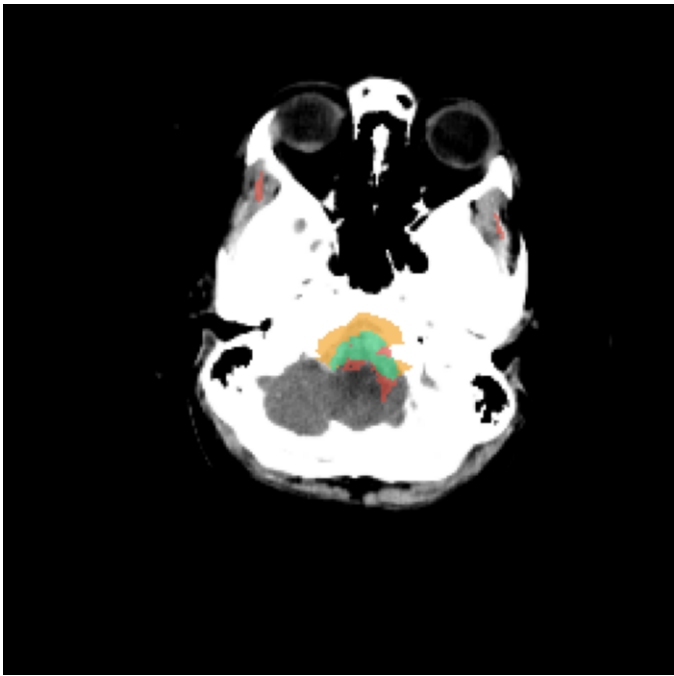

Patient: BHSD_0088
Dice: 0.2196 | IoU: 0.1233
Prec: 0.1448 | Rec: 0.4536 | Spec: 0.9983
TP: 1198 | FP: 7073 | FN: 1443 | TN: 4184590
GT Vol: 2641 | Pred Vol: 8271
Over-seg: +267.8% | Under-seg: -54.6%

Diagnosis:
Severe over-segmentation; spurious false-positive clusters present.

- True Positive (TP)
- False Positive (FP)
- False Negative (FN)
- Ground Truth

Coronal Image



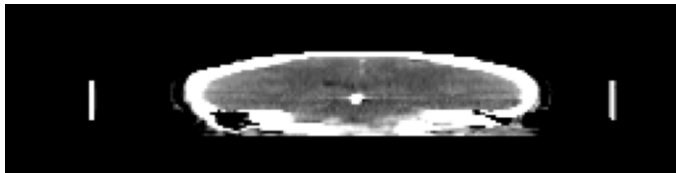

Coronal Ground Truth



Coronal Eval Composite



Sagittal Image



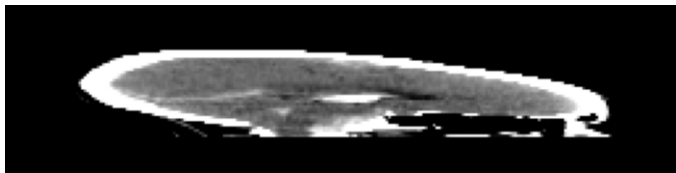

Sagittal Ground Truth



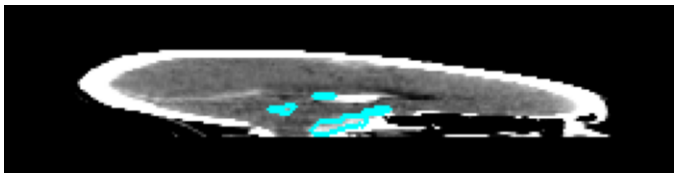

Sagittal Eval Composite

