Axial Image



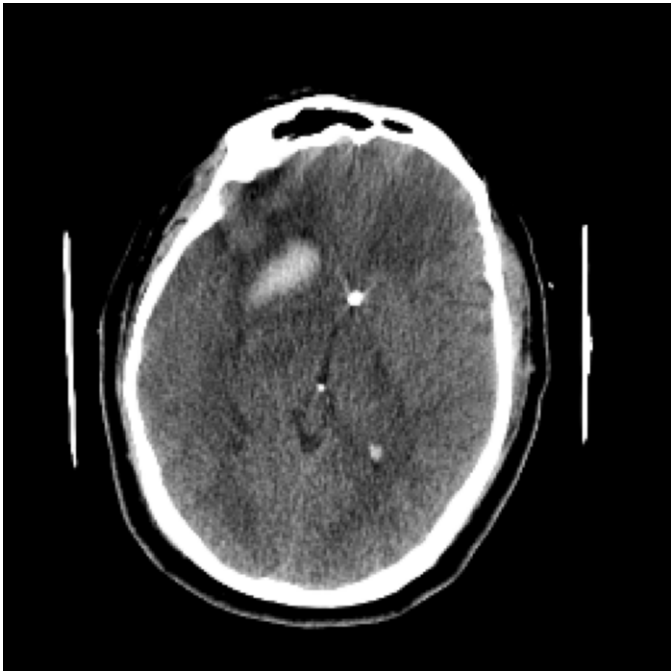

Axial Ground Truth



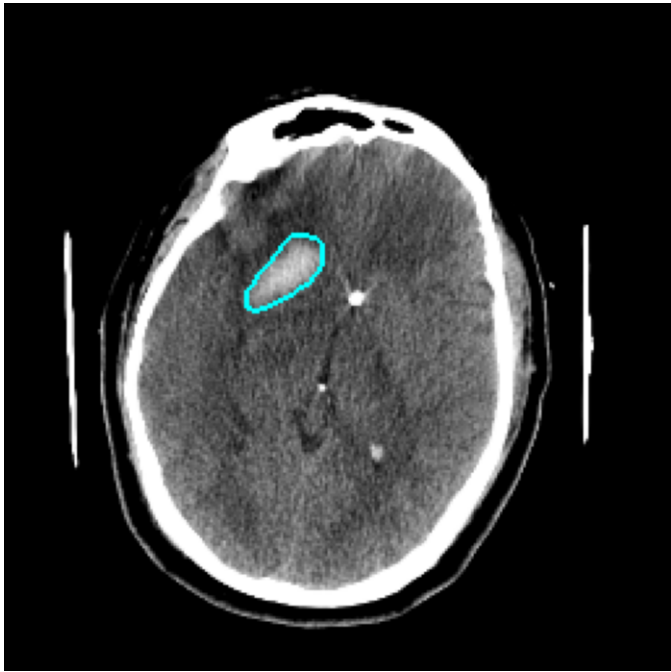

Axial Eval Composite



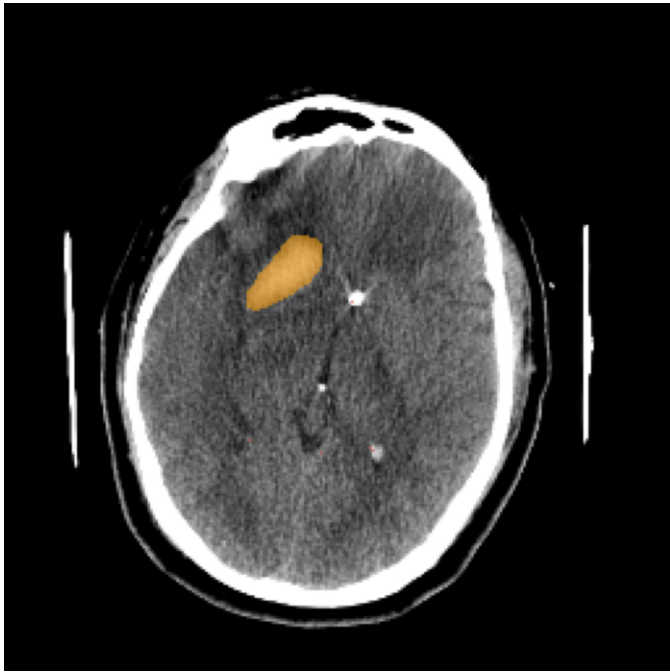

Patient: BHSD_0090
Dice: 0.0000 | IoU: 0.0000
Prec: 0.0000 | Rec: 0.0000 | Spec: 0.9995
TP: 0 | FP: 2157 | FN: 855 | TN: 4191292
GT Vol: 855 | Pred Vol: 2157
Over-seg: +252.3% | Under-seg: -100.0%

Diagnosis:
Model struggled to segment small lesion structure.

- True Positive (TP)
- False Positive (FP)
- False Negative (FN)
- Ground Truth

Coronal Image



Coronal Ground Truth



Coronal Eval Composite



Sagittal Image



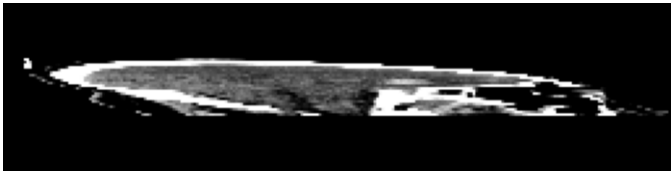

Sagittal Ground Truth



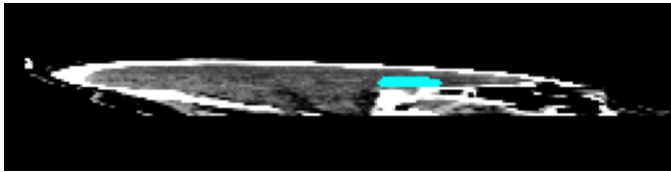

Sagittal Eval Composite

