Axial Image



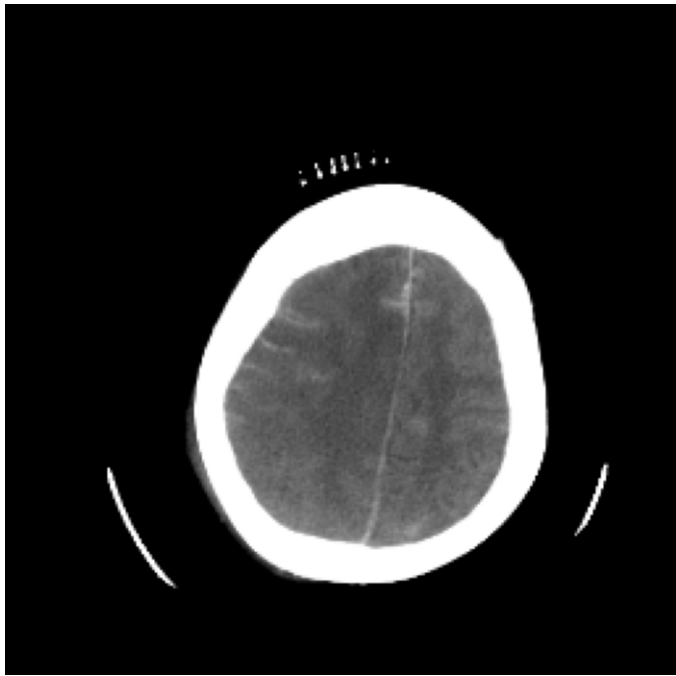

Axial Ground Truth



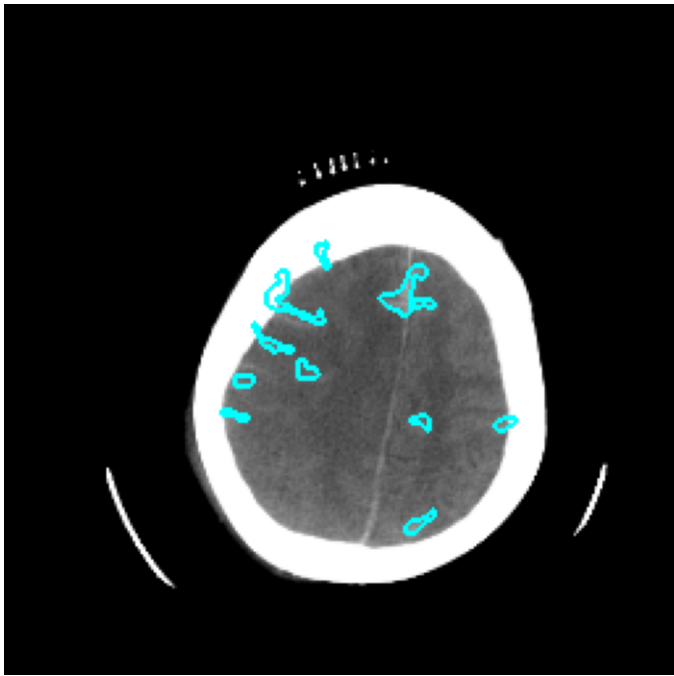

Axial Eval Composite



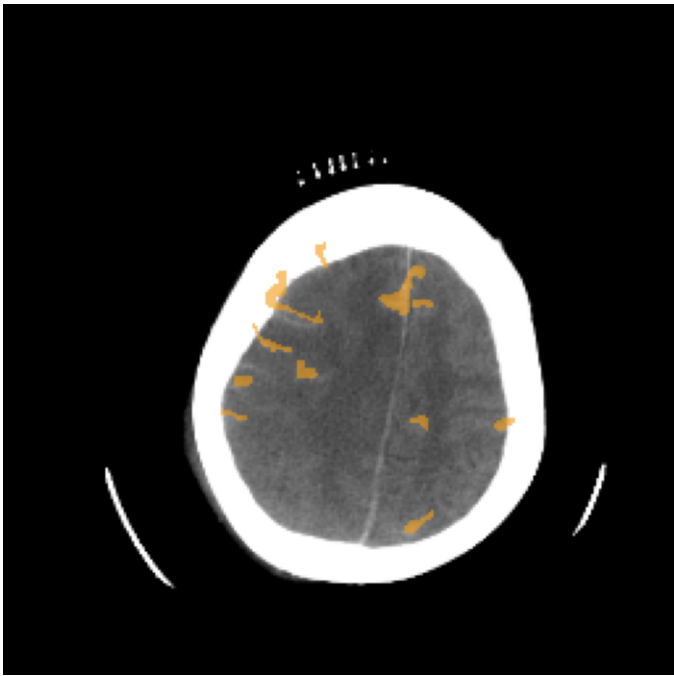

Patient: BHSD_0095
Dice: 0.0819 | IoU: 0.0427
Prec: 0.0601 | Rec: 0.1284 | Spec: 0.9973
TP: 717 | FP: 11208 | FN: 4866 | TN: 4177513
GT Vol: 5583 | Pred Vol: 11925
Over-seg: +200.8% | Under-seg: -87.2%

Diagnosis:
Severe over-segmentation; spurious false-positive clusters present.

- True Positive (TP)
- False Positive (FP)
- False Negative (FN)
- Ground Truth

Coronal Image



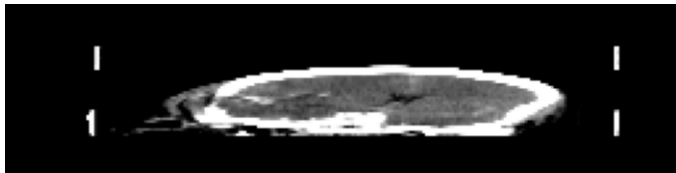

Coronal Ground Truth



Coronal Eval Composite



Sagittal Image



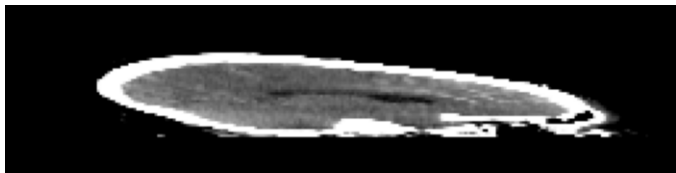

Sagittal Ground Truth



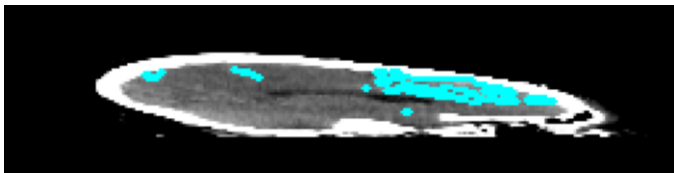

Sagittal Eval Composite

