Axial Image



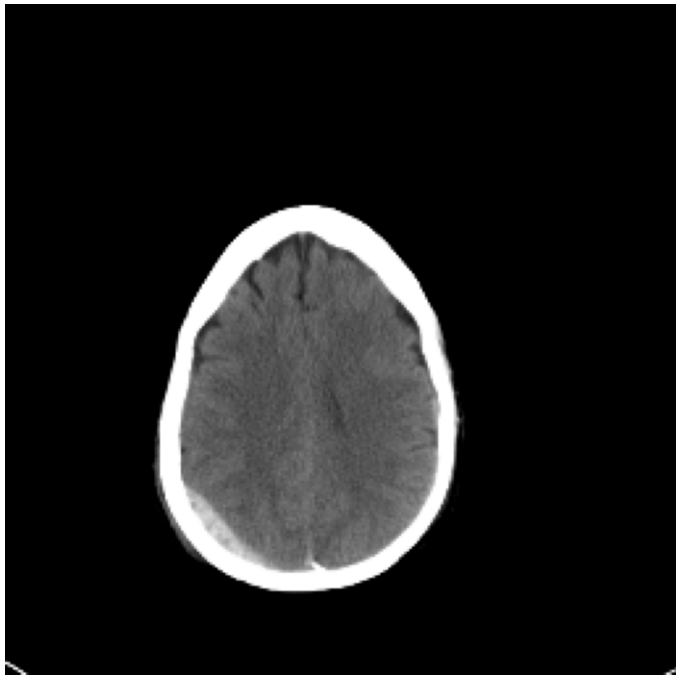

Axial Ground Truth



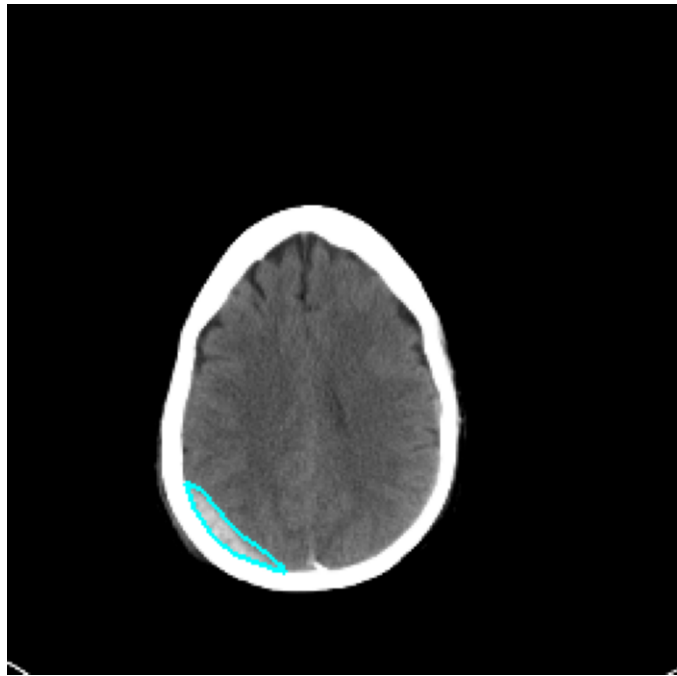

Axial Eval Composite

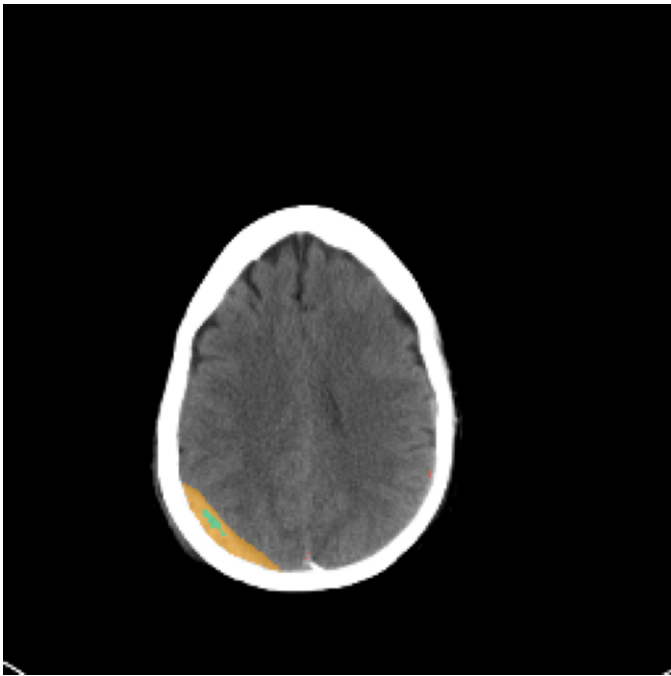

Patient: BHSD_0098
Dice: 0.1321 | IoU: 0.0707
Prec: 0.1307 | Rec: 0.1336 | Spec: 0.9995
TP: 316 | FP: 2101 | FN: 2050 | TN: 4189837
GT Vol: 2366 | Pred Vol: 2417
Over-seg: +88.8% | Under-seg: -86.6%

Diagnosis:
Severe over-segmentation; spurious false-positive clusters present.

- True Positive (TP)
- False Positive (FP)
- False Negative (FN)
- Ground Truth

Coronal Image



Coronal Ground Truth



Coronal Eval Composite



Sagittal Image



Sagittal Ground Truth



Sagittal Eval Composite

