Axial Image



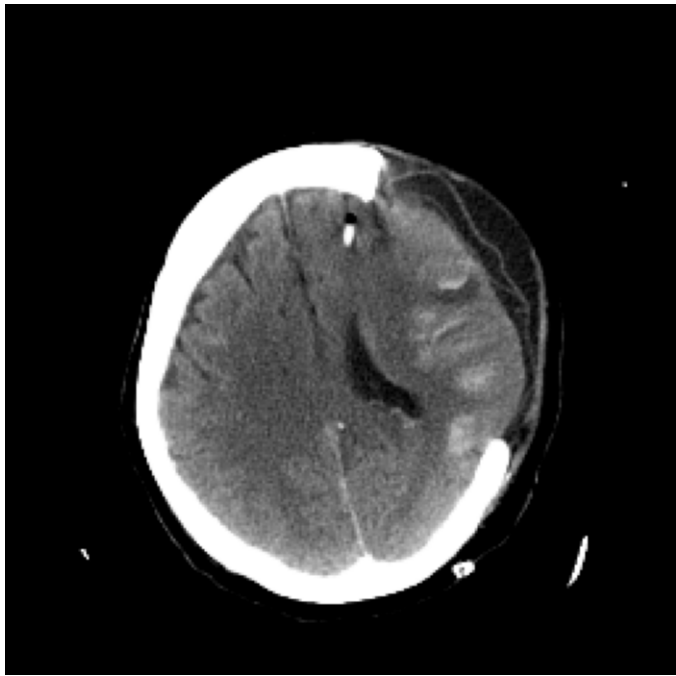

Axial Ground Truth



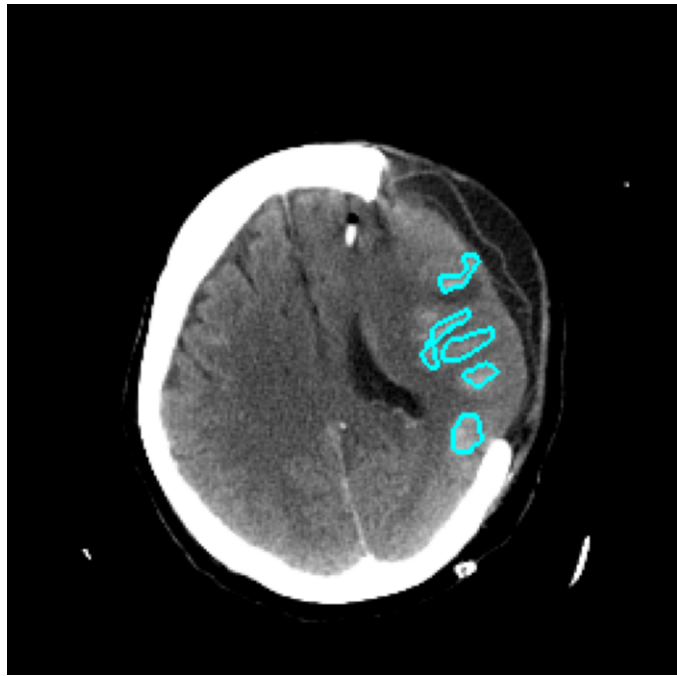

Axial Eval Composite

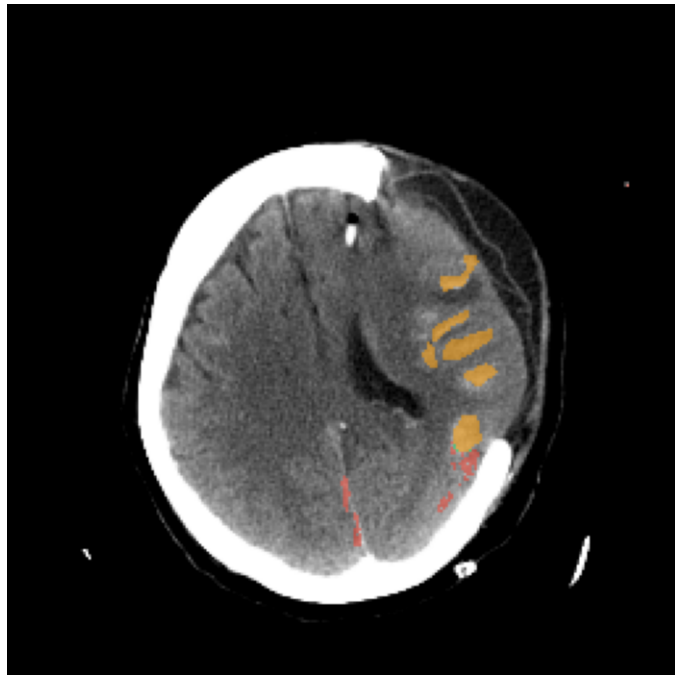

Patient: BHSD_0099
Dice: 0.0171 | IoU: 0.0086
Prec: 0.0151 | Rec: 0.0196 | Spec: 0.9991
TP: 61 | FP: 3968 | FN: 3049 | TN: 4187226
GT Vol: 3110 | Pred Vol: 4029
Over-seg: +127.6% | Under-seg: -98.0%

Diagnosis:
Severe over-segmentation; spurious false-positive clusters present.

True Positive (TP)
False Positive (FP)
False Negative (FN)
Ground Truth

Coronal Image



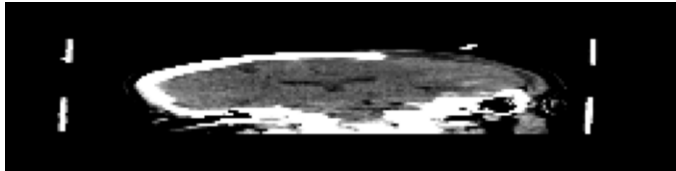

Coronal Ground Truth



Coronal Eval Composite



Sagittal Image



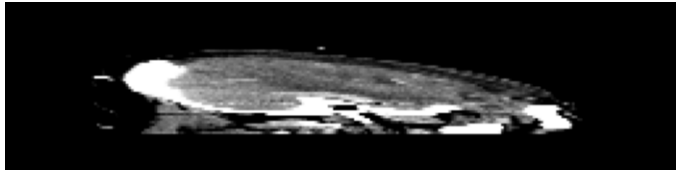

Sagittal Ground Truth



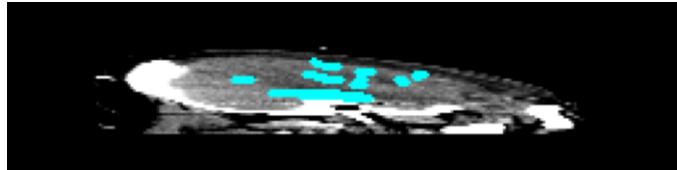

Sagittal Eval Composite

