Axial Image



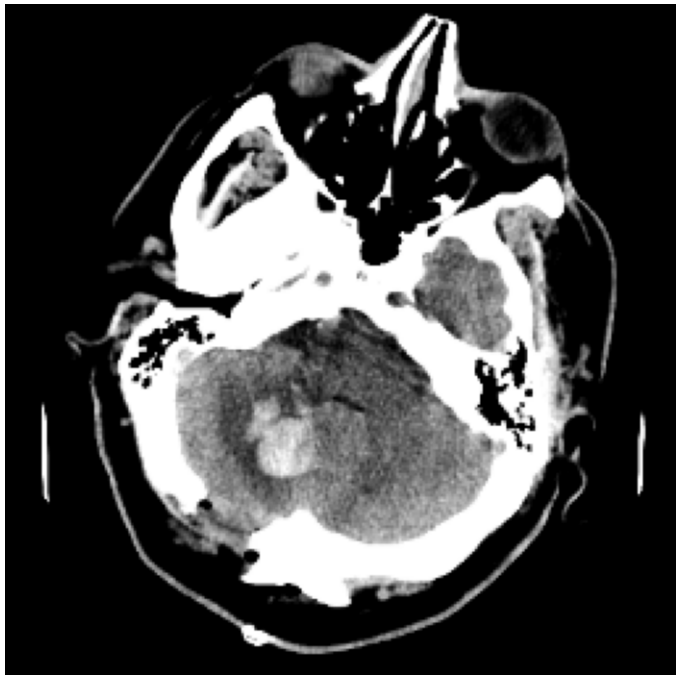

Axial Ground Truth



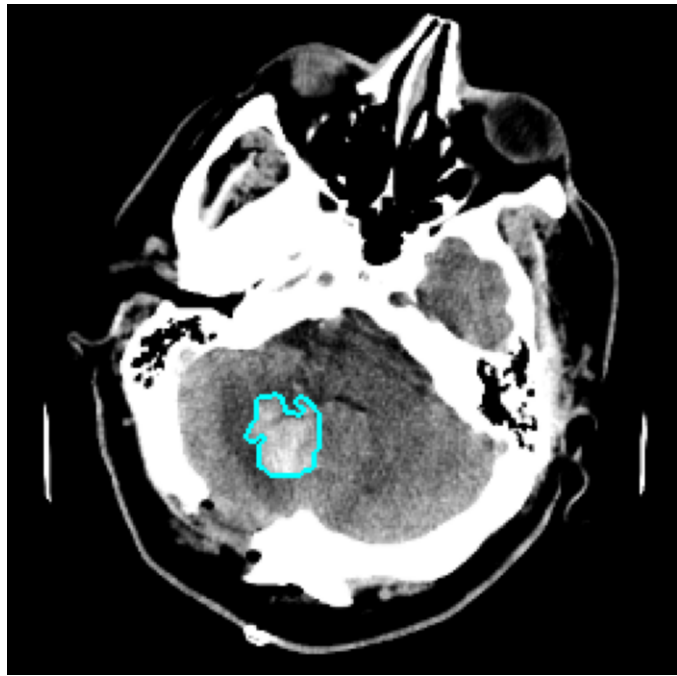

Axial Eval Composite

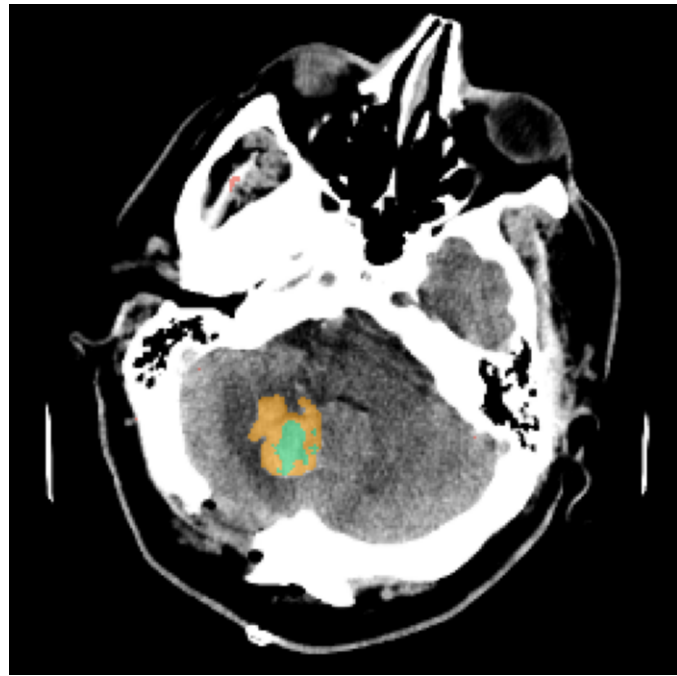

Patient: BHSD_0100
Dice: 0.2665 | IoU: 0.1537
Prec: 0.2359 | Rec: 0.3061 | Spec: 0.9994
TP: 813 | FP: 2633 | FN: 1843 | TN: 4189015
GT Vol: 2656 | Pred Vol: 3446
Over-seg: +99.1% | Under-seg: -69.4%

Diagnosis:
Severe over-segmentation; spurious false-positive clusters present.

True Positive (TP)
False Positive (FP)
False Negative (FN)
Ground Truth

Coronal Image



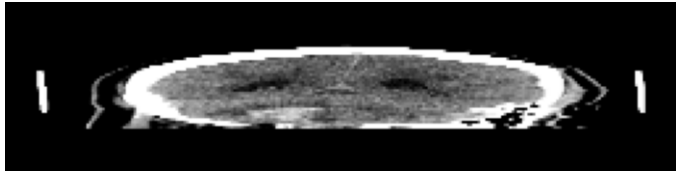

Coronal Ground Truth



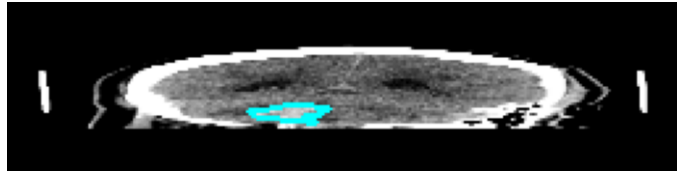

Coronal Eval Composite



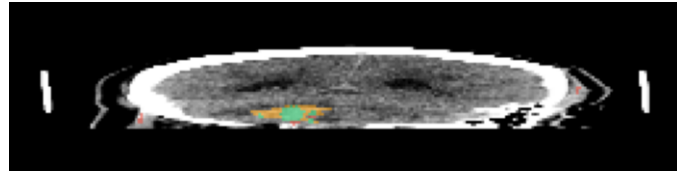

Sagittal Image



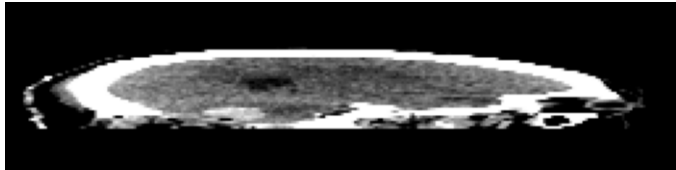

Sagittal Ground Truth



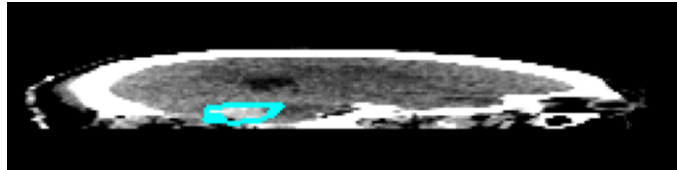

Sagittal Eval Composite

