Axial Image



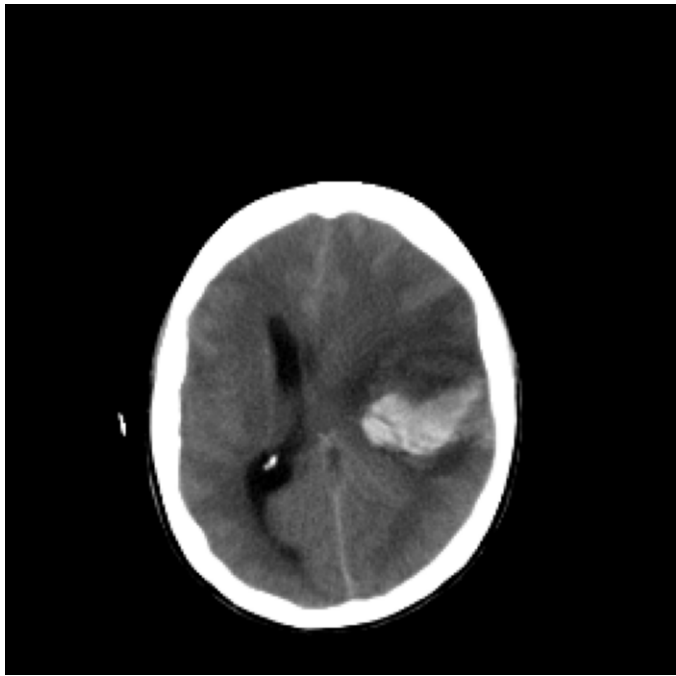

Axial Ground Truth



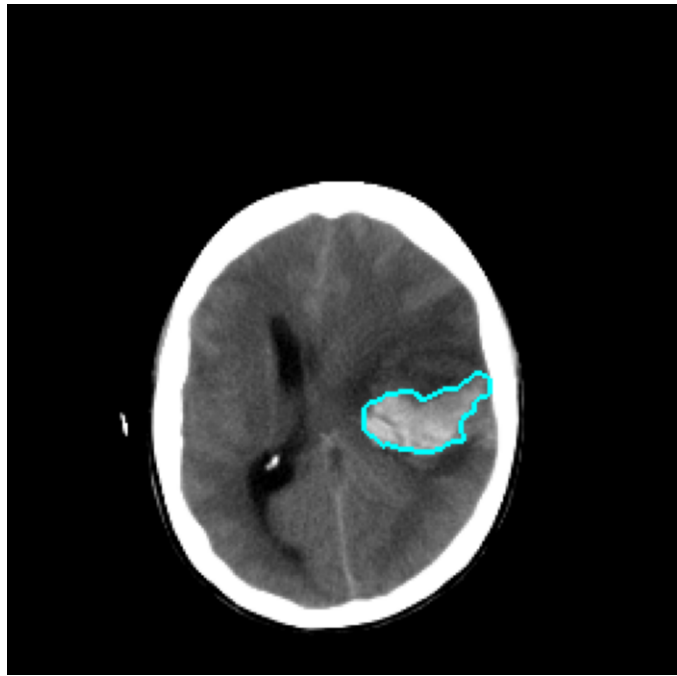

Axial Eval Composite

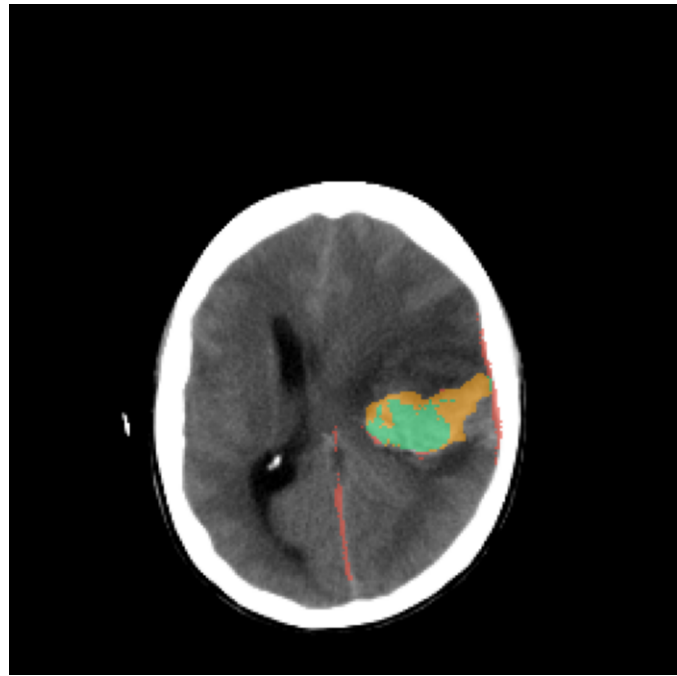

Patient: BHSD_0103
Dice: 0.4726 | IoU: 0.3094
Prec: 0.4130 | Rec: 0.5523 | Spec: 0.9992
TP: 2444 | FP: 3473 | FN: 1981 | TN: 4186406
GT Vol: 4425 | Pred Vol: 5917
Over-seg: +78.5% | Under-seg: -44.8%

Diagnosis:
Severe over-segmentation; spurious false-positive clusters present.

- True Positive (TP)
- False Positive (FP)
- False Negative (FN)
- Ground Truth

Coronal Image



Coronal Ground Truth



Coronal Eval Composite



Sagittal Image



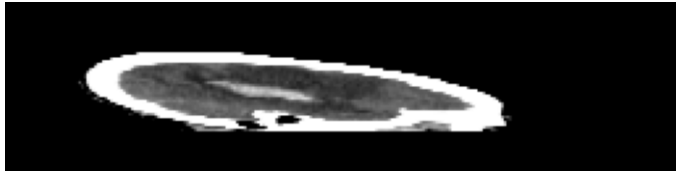

Sagittal Ground Truth



Sagittal Eval Composite

