Axial Image



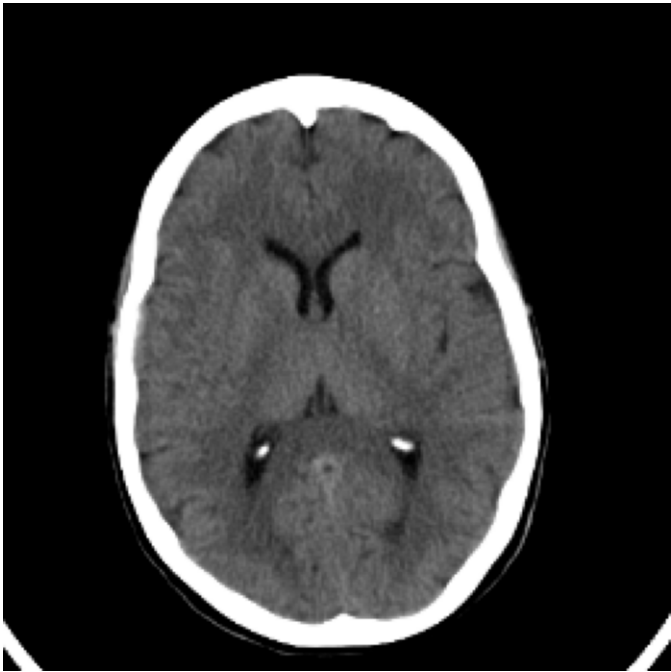

Axial Ground Truth



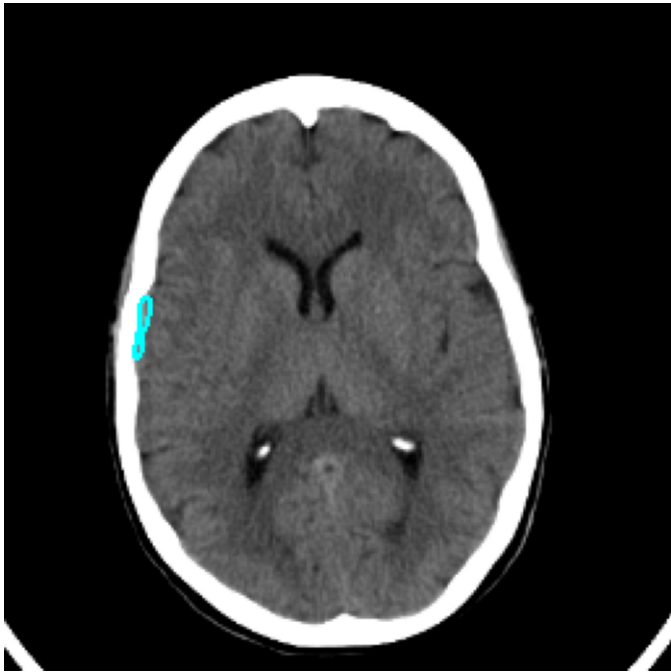

Axial Eval Composite

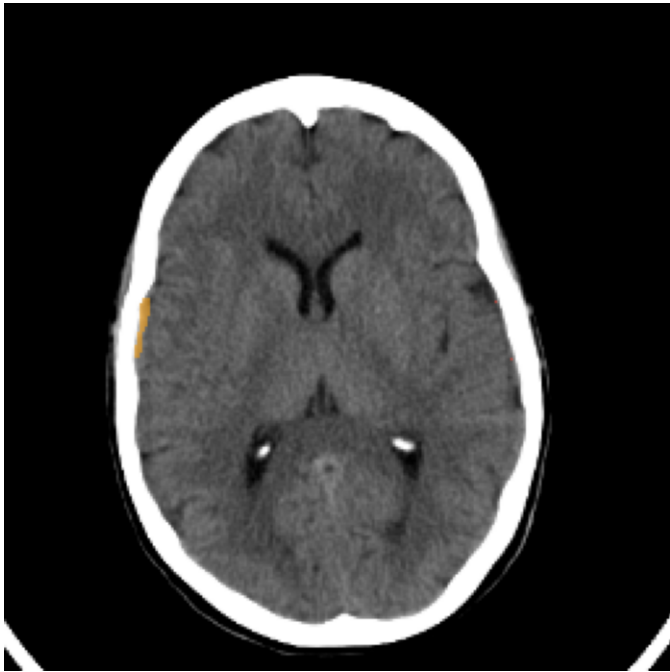

Patient: BHSD_0104
Dice: 0.0000 | IoU: 0.0000
Prec: 0.0000 | Rec: 0.0000 | Spec: 1.0000
TP: 0 | FP: 61 | FN: 148 | TN: 4194095
GT Vol: 148 | Pred Vol: 61
Over-seg: +41.2% | Under-seg: -100.0%

Diagnosis:
Model struggled to segment small lesion structure.

- True Positive (TP)
- False Positive (FP)
- False Negative (FN)
- Ground Truth

Coronal Image



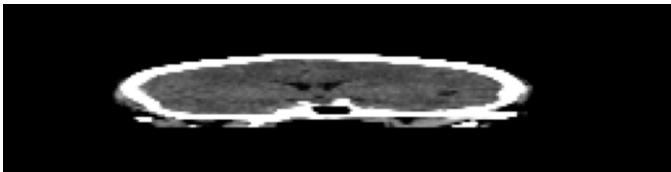

Coronal Ground Truth



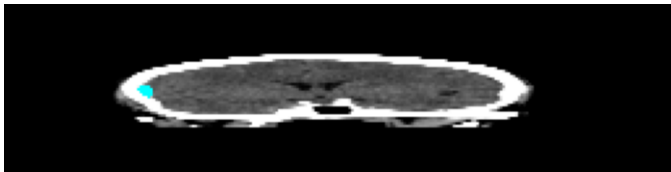

Coronal Eval Composite



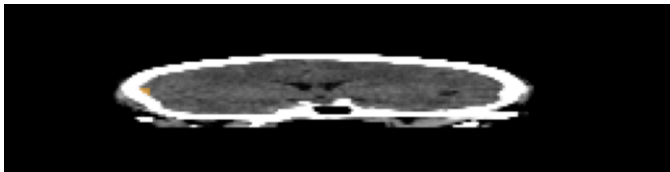

Sagittal Image



Sagittal Ground Truth



Sagittal Eval Composite

