Axial Image



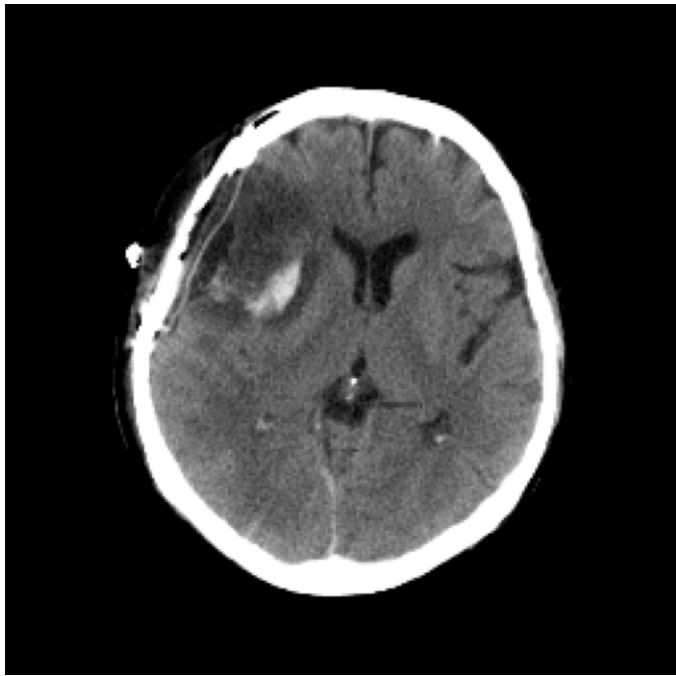

Axial Ground Truth



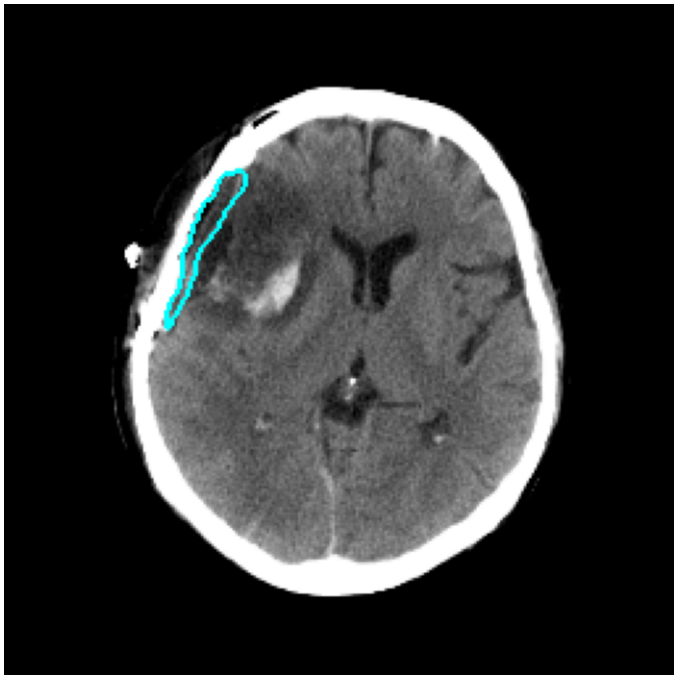

Axial Eval Composite



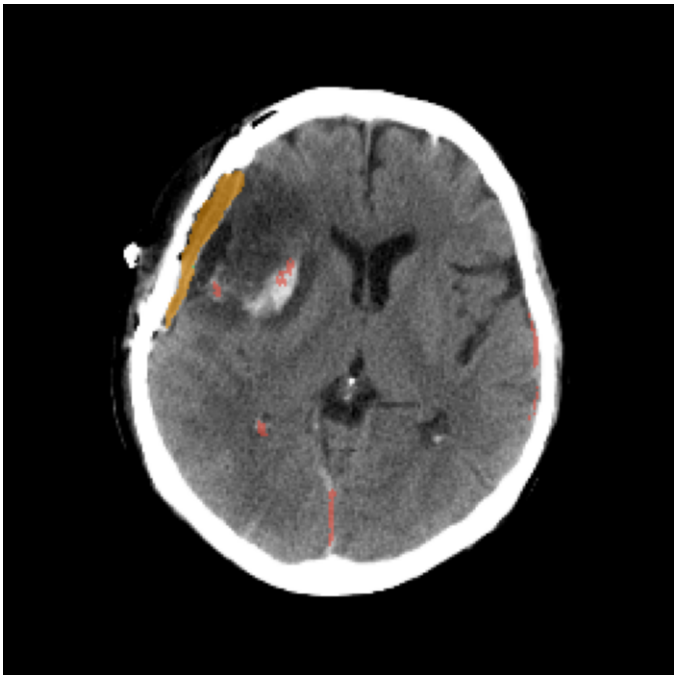

Patient: BHSD_0106
Dice: 0.0008 | IoU: 0.0004
Prec: 0.0005 | Rec: 0.0015 | Spec: 0.9991
TP: 2 | FP: 3718 | FN: 1294 | TN: 4189290
GT Vol: 1296 | Pred Vol: 3720
Over-seg: +286.9% | Under-seg: -99.8%

Diagnosis:
Severe over-segmentation; spurious false-positive clusters present.

- True Positive (TP)
- False Positive (FP)
- False Negative (FN)
- Ground Truth

Coronal Image



Coronal Ground Truth



Coronal Eval Composite



Sagittal Image



Sagittal Ground Truth



Sagittal Eval Composite

