Axial Image



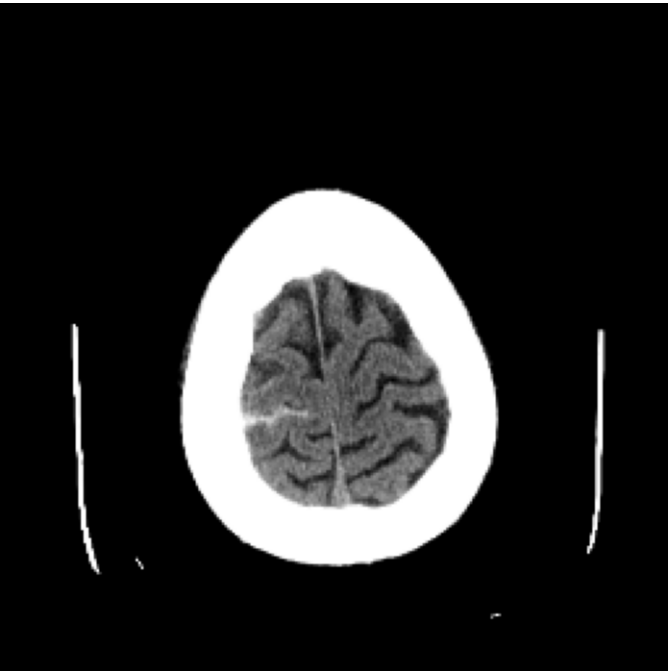

Axial Ground Truth



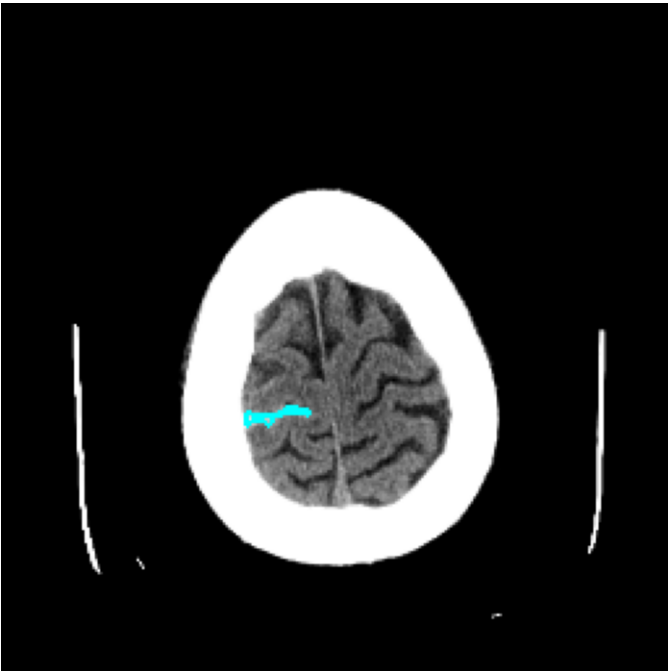

Axial Eval Composite

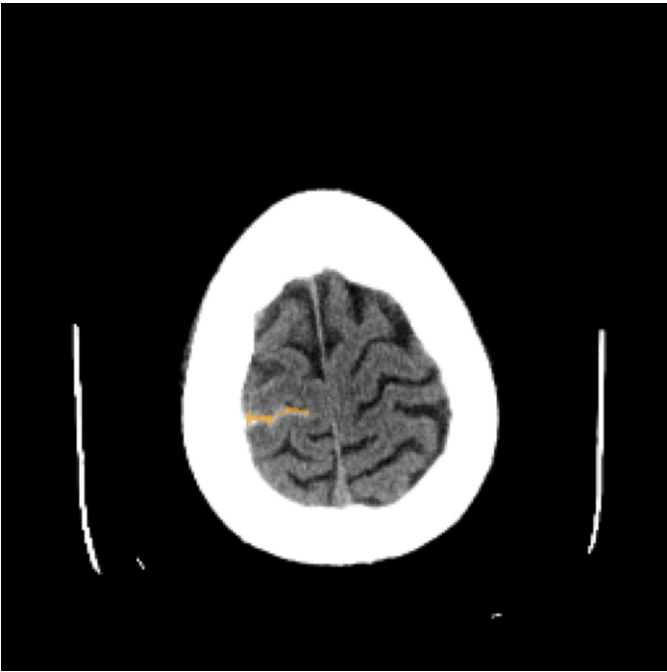

Patient: BHSD_0108
Dice: 0.0000 | IoU: 0.0000
Prec: 0.0000 | Rec: 0.0000 | Spec: 0.9996
TP: 0 | FP: 1747 | FN: 83 | TN: 4192474
GT Vol: 83 | Pred Vol: 1747
Over-seg: +2104.8% | Under-seg: -100.0%

Diagnosis:
Model struggled to segment small lesion structure.

- True Positive (TP)
- False Positive (FP)
- False Negative (FN)
- Ground Truth

Coronal Image



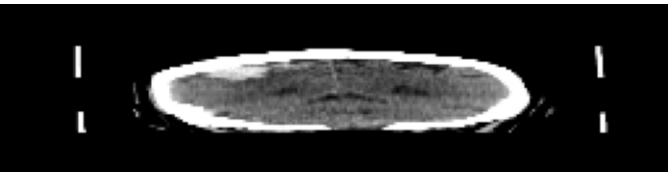

Coronal Ground Truth



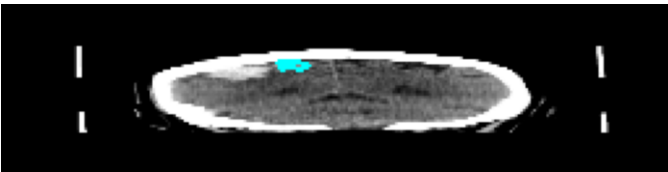

Coronal Eval Composite



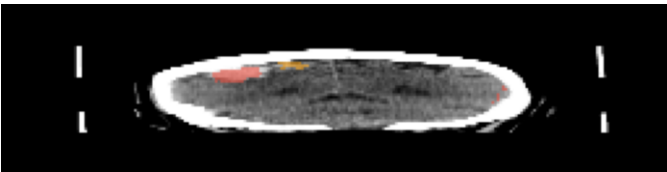

Sagittal Image



Sagittal Ground Truth



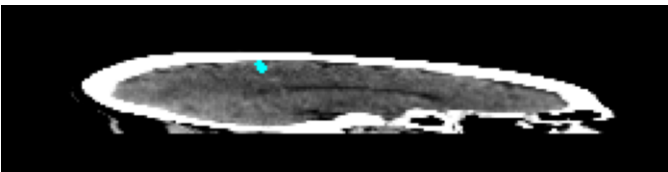

Sagittal Eval Composite

