

Axial Image



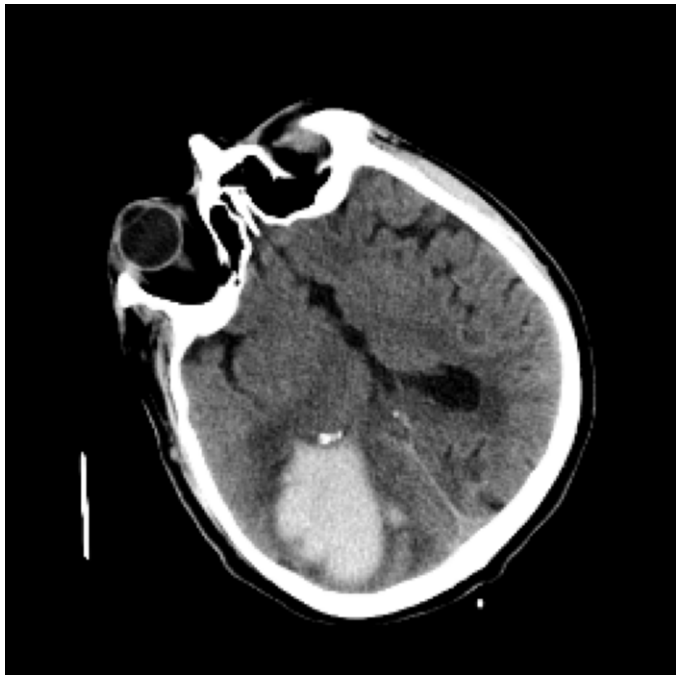

Axial Ground Truth



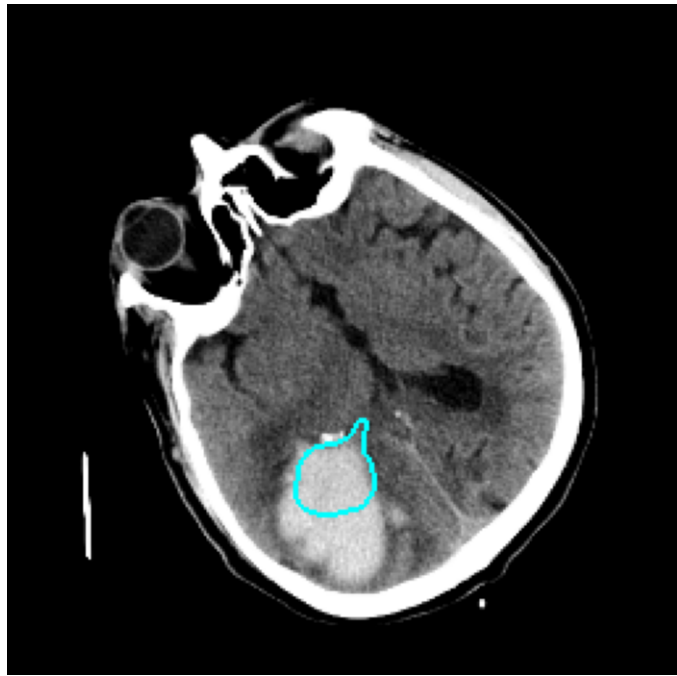

Axial Eval Composite



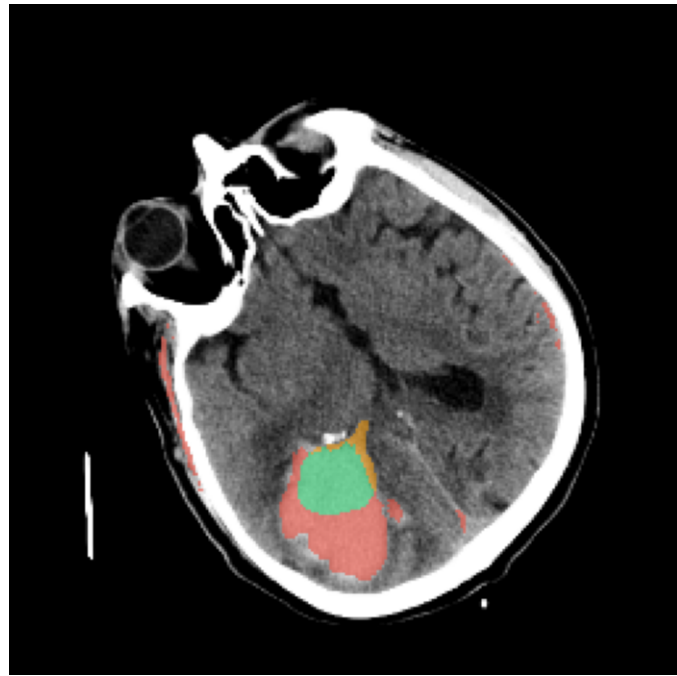

Patient: BHSD_0112
Dice: 0.1440 | IoU: 0.0776
Prec: 0.0891 | Rec: 0.3747 | Spec: 0.9966
TP: 1380 | FP: 14103 | FN: 2303 | TN: 4176518
GT Vol: 3683 | Pred Vol: 15483
Over-seg: +382.9% | Under-seg: -62.5%

Diagnosis:
Severe over-segmentation; spurious false-positive clusters present.

True Positive (TP)
False Positive (FP)
False Negative (FN)
Ground Truth

Coronal Image



Coronal Ground Truth



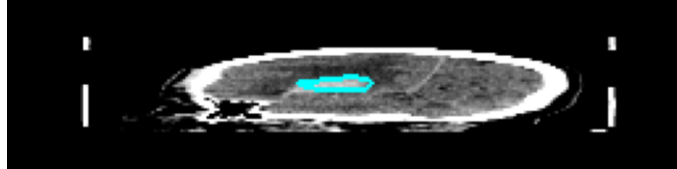

Coronal Eval Composite



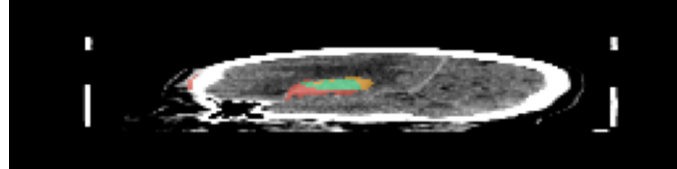

Sagittal Image



Sagittal Ground Truth



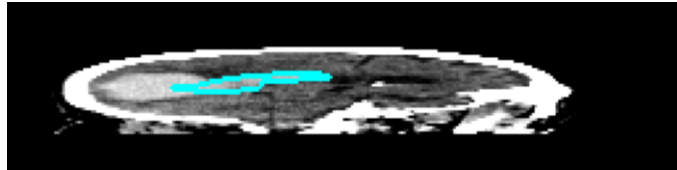

Sagittal Eval Composite

