Axial Image



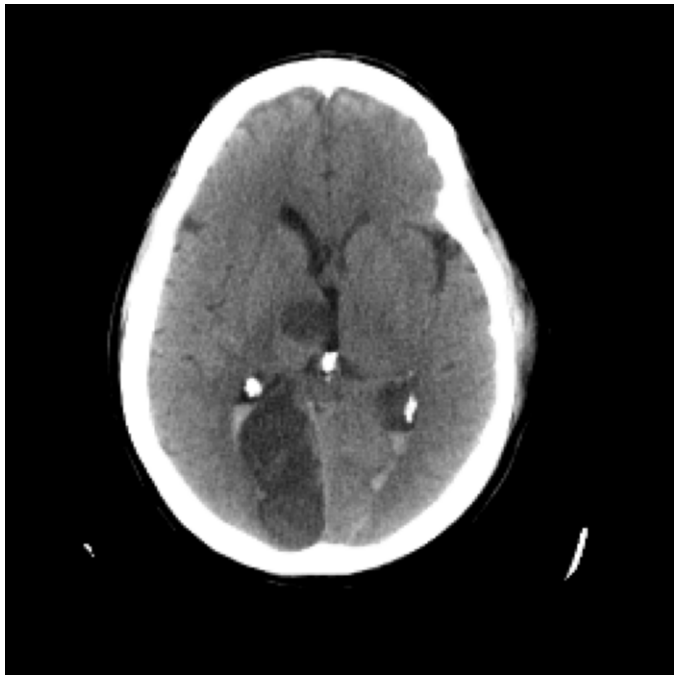

Axial Ground Truth



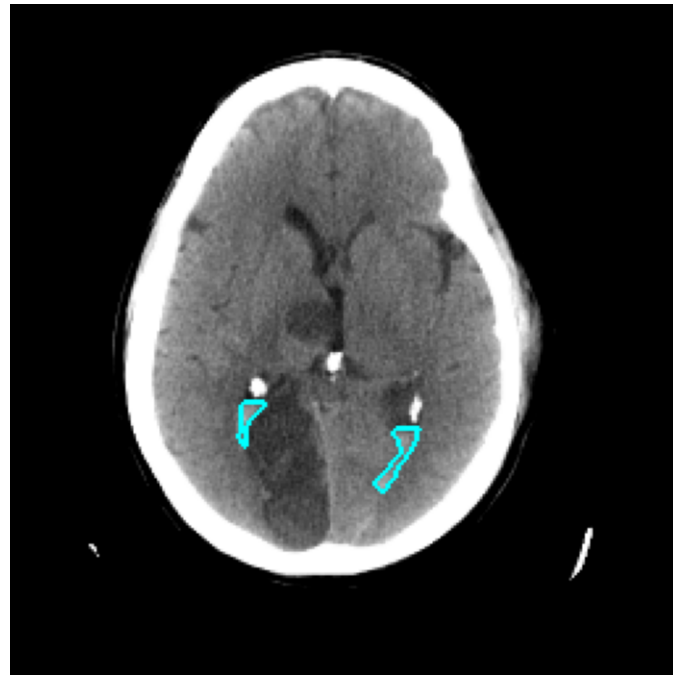

Axial Eval Composite

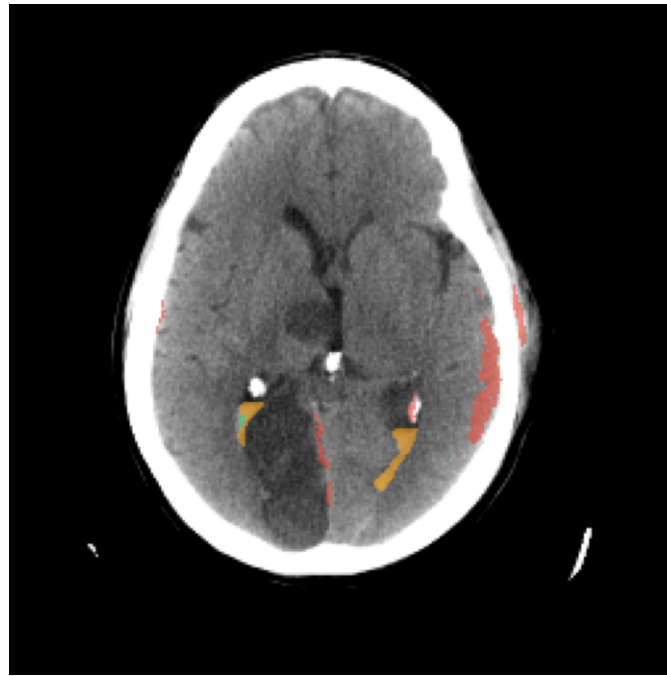

Patient: BHSD_0115
 Dice: 0.0258 | IoU: 0.0131
 Prec: 0.0154 | Rec: 0.0789 | Spec: 0.9988
 TP: 79 | FP: 5047 | FN: 922 | TN: 4188256
 GT Vol: 1001 | Pred Vol: 5126
 Over-seg: +504.2% | Under-seg: -92.1%

Diagnosis:
 Severe over-segmentation; spurious false-positive clusters present.

True Positive (TP)
 False Positive (FP)
 False Negative (FN)
 Ground Truth

Coronal Image



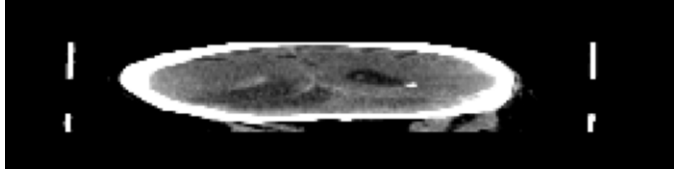

Coronal Ground Truth



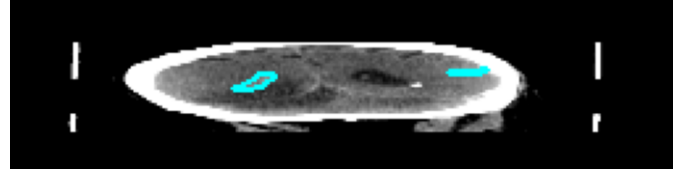

Coronal Eval Composite



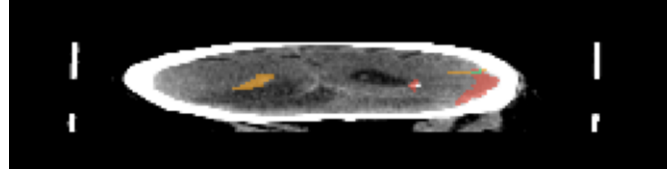

Sagittal Image



Sagittal Ground Truth



Sagittal Eval Composite

