Axial Image



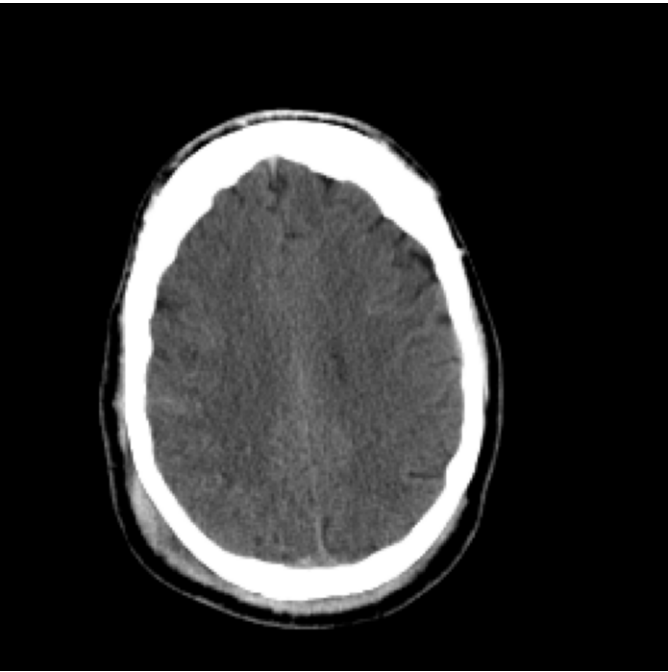

Axial Ground Truth



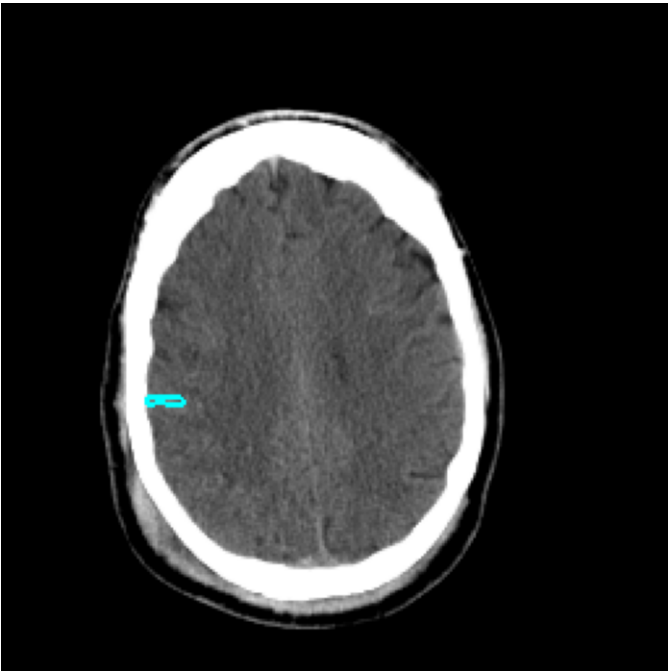

Axial Eval Composite

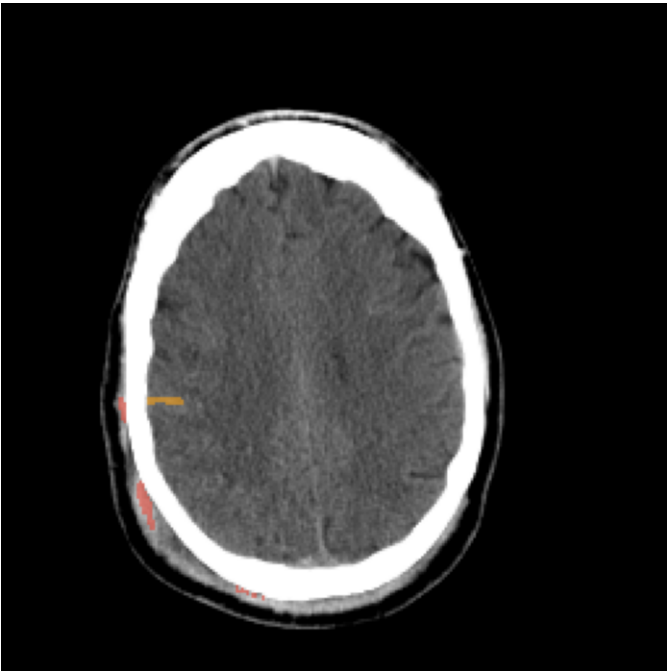

Patient: BHSD\_0120  
Dice: 0.0000 | IoU: 0.0000  
Prec: 0.0000 | Rec: 0.0000 | Spec: 0.9968  
TP: 0 | FP: 13354 | FN: 70 | TN: 4180880  
GT Vol: 70 | Pred Vol: 13354  
Over-seg: +19077.1% | Under-seg: -100.0%

Diagnosis:  
Model struggled to segment small lesion structure.

- True Positive (TP)
- False Positive (FP)
- False Negative (FN)
- Ground Truth

Coronal Image



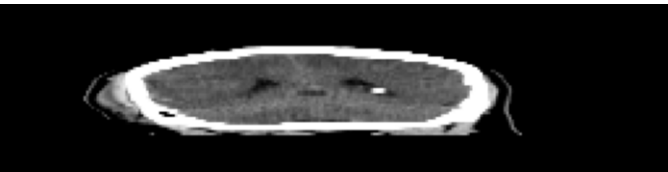

Coronal Ground Truth



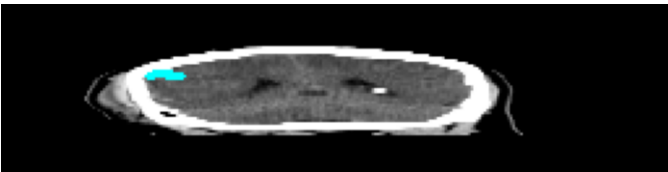

Coronal Eval Composite



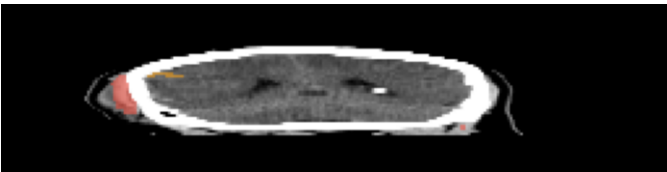

Sagittal Image



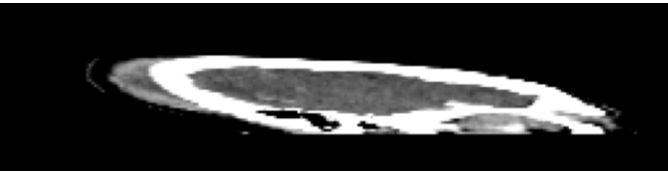

Sagittal Ground Truth



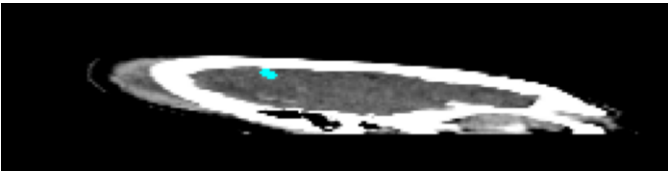

Sagittal Eval Composite

