Axial Image



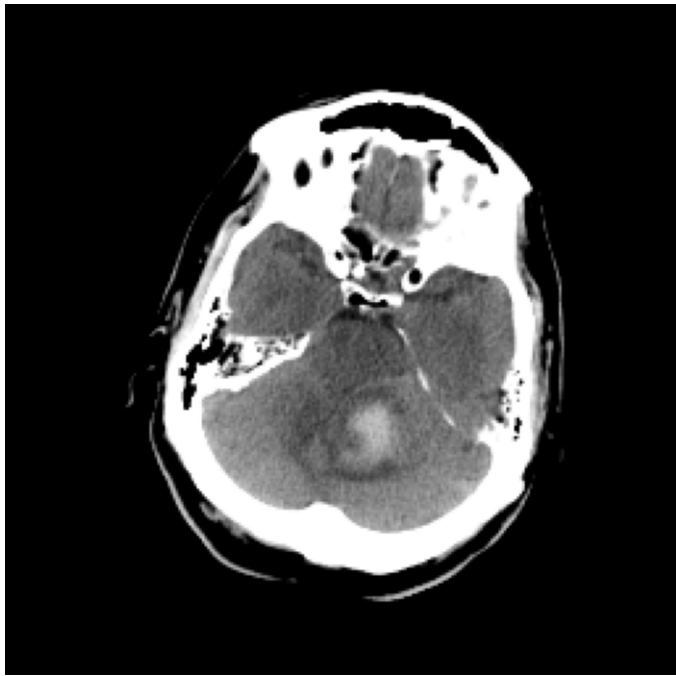

Axial Ground Truth



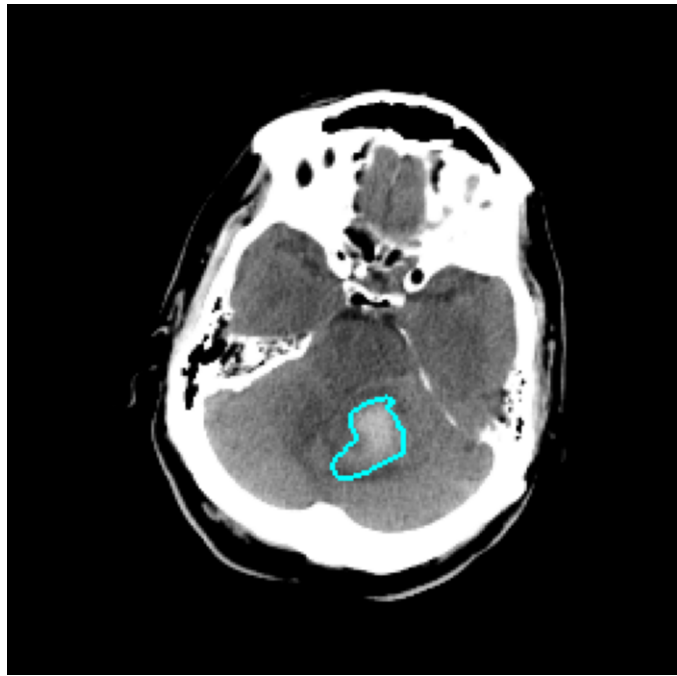

Axial Eval Composite



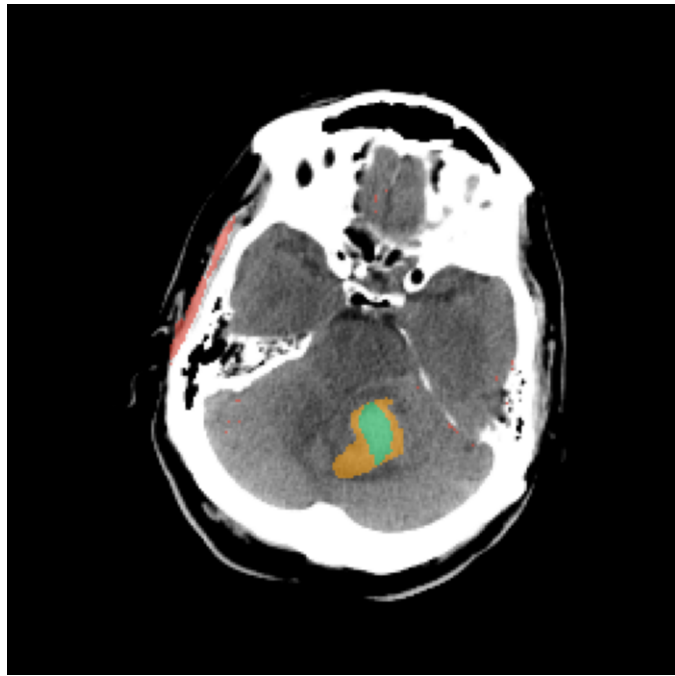

Patient: BHSD_0122
Dice: 0.2349 | IoU: 0.1331
Prec: 0.1640 | Rec: 0.4137 | Spec: 0.9990
TP: 796 | FP: 4057 | FN: 1128 | TN: 4188323
GT Vol: 1924 | Pred Vol: 4853
Over-seg: +210.9% | Under-seg: -58.6%

Diagnosis:
Severe over-segmentation; spurious false-positive clusters present.

True Positive (TP)
False Positive (FP)
False Negative (FN)
Ground Truth

Coronal Image



Coronal Ground Truth



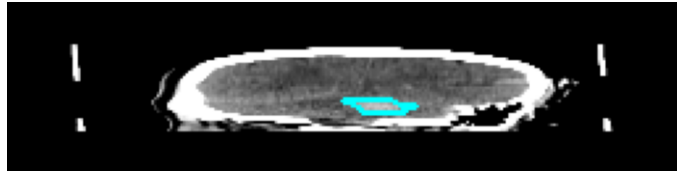

Coronal Eval Composite



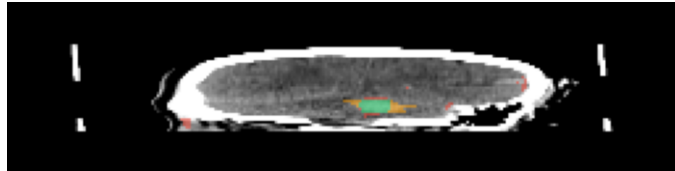

Sagittal Image



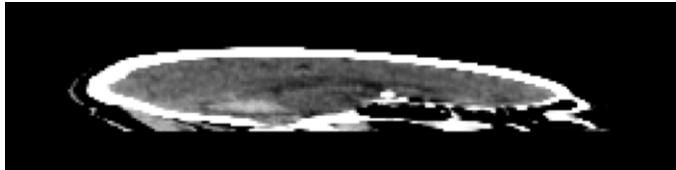

Sagittal Ground Truth



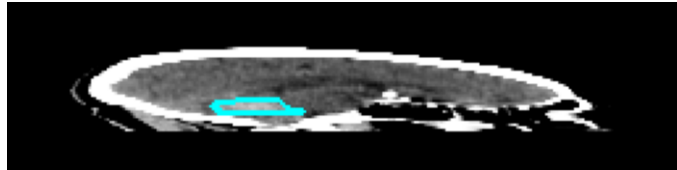

Sagittal Eval Composite

