Axial Image



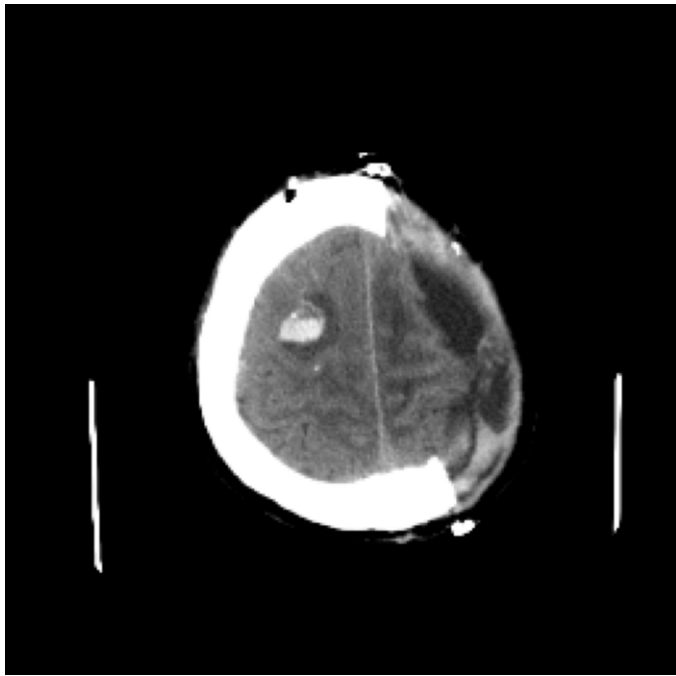

Axial Ground Truth



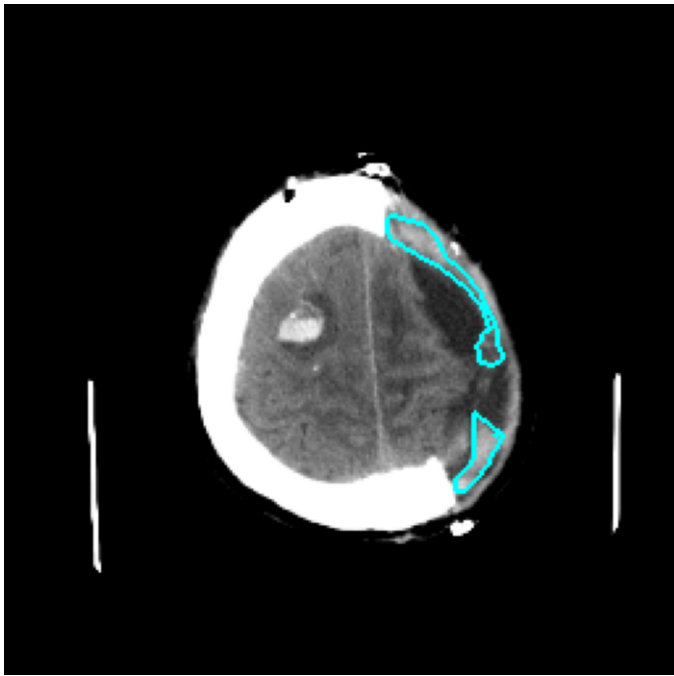

Axial Eval Composite

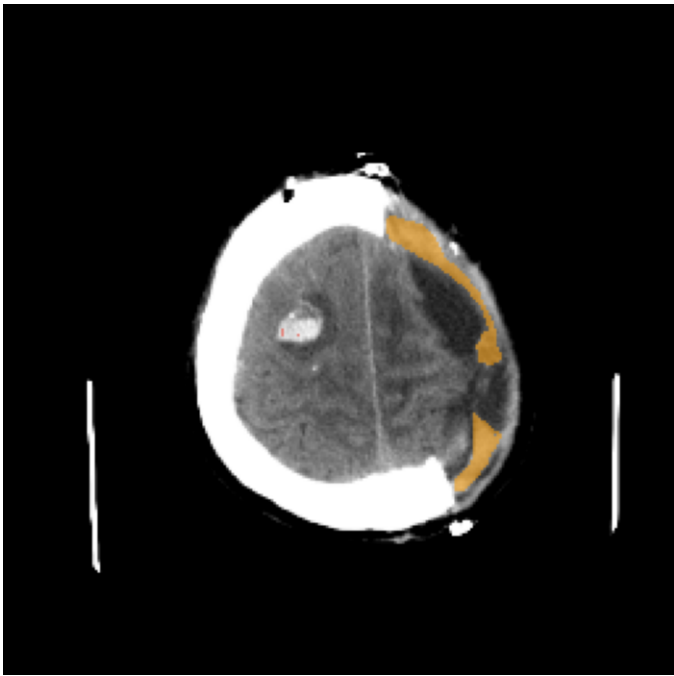

Patient: BHSD_0128
Dice: 0.0158 | IoU: 0.0079
Prec: 0.0129 | Rec: 0.0203 | Spec: 0.9992
TP: 46 | FP: 3524 | FN: 2219 | TN: 4188515
GT Vol: 2265 | Pred Vol: 3570
Over-seg: +155.6% | Under-seg: -98.0%

Diagnosis:
Severe over-segmentation; spurious false-positive clusters present.

- True Positive (TP)
- False Positive (FP)
- False Negative (FN)
- Ground Truth

Coronal Image



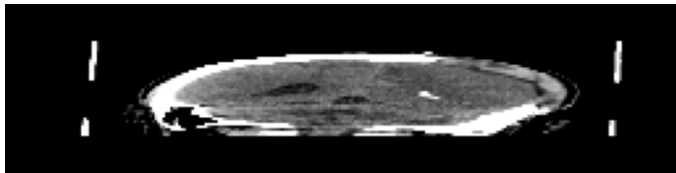

Coronal Ground Truth



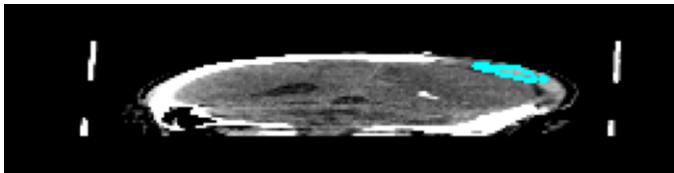

Coronal Eval Composite



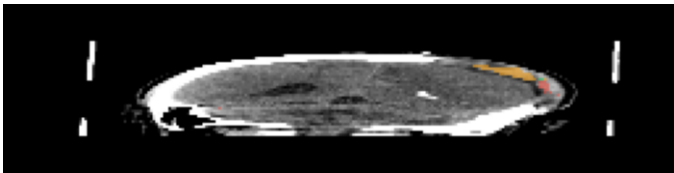

Sagittal Image



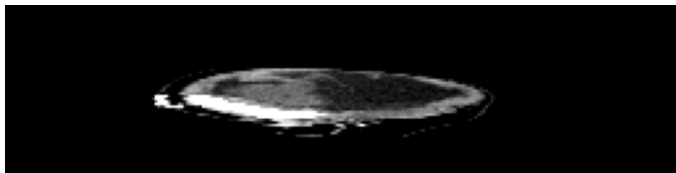

Sagittal Ground Truth



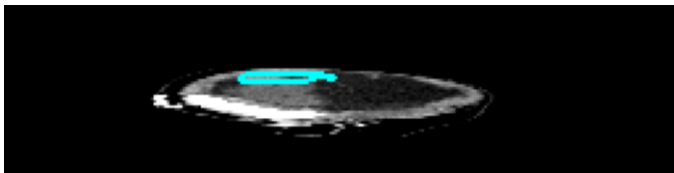

Sagittal Eval Composite

