Axial Image



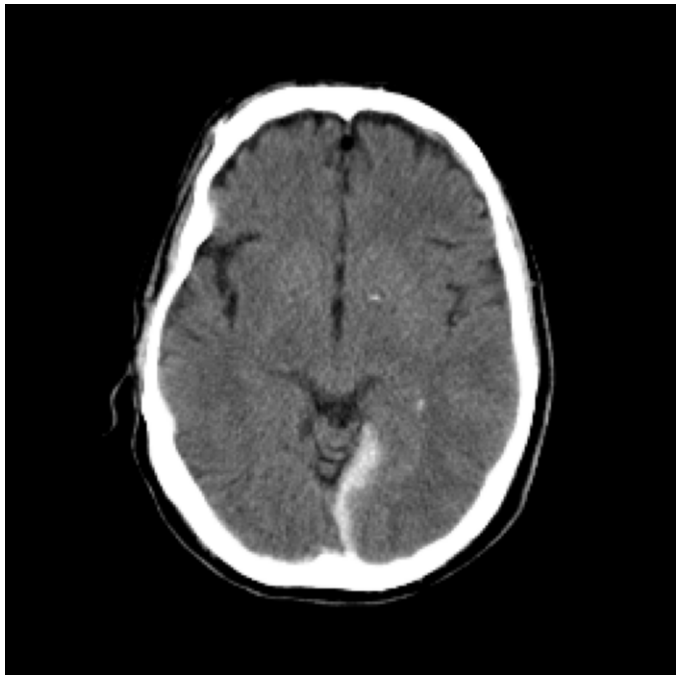

Axial Ground Truth



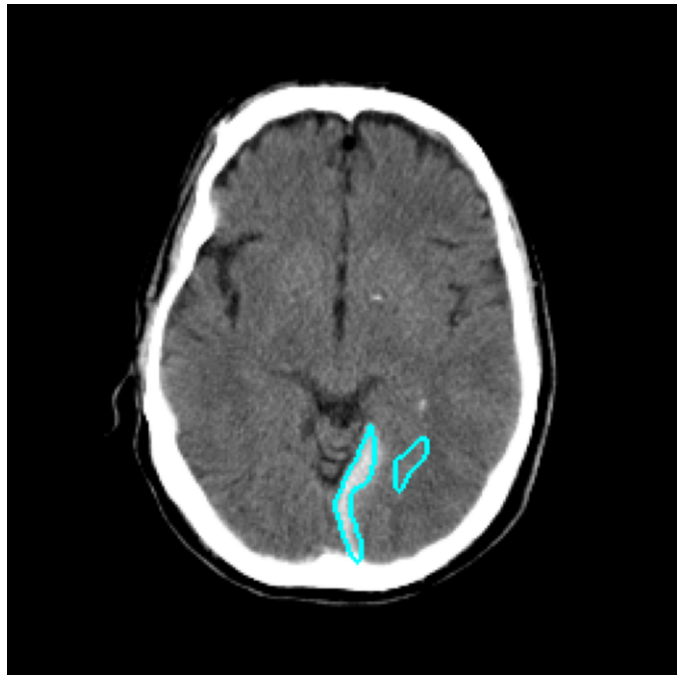

Axial Eval Composite

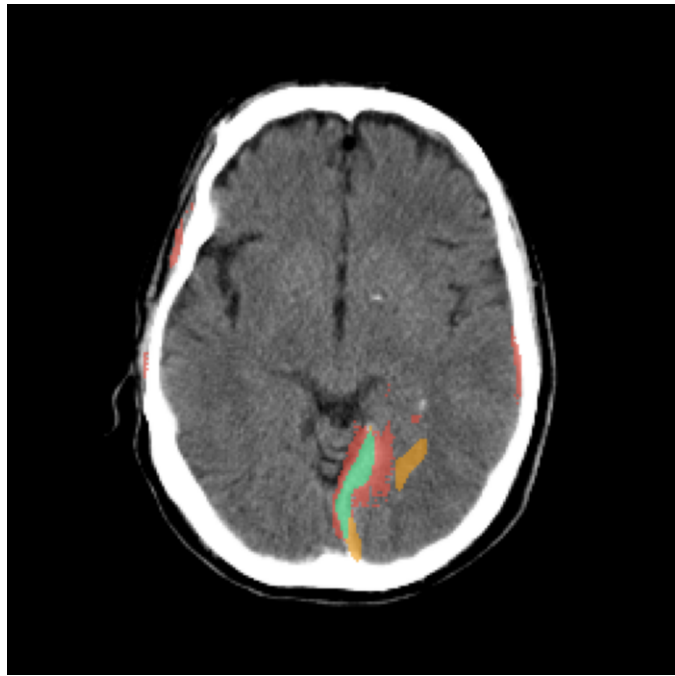

Patient: BHSD_0129
Dice: 0.3498 | IoU: 0.2120
Prec: 0.2272 | Rec: 0.7596 | Spec: 0.9983
TP: 2089 | FP: 7105 | FN: 661 | TN: 4184449
GT Vol: 2750 | Pred Vol: 9194
Over-seg: +258.4% | Under-seg: -24.0%

Diagnosis:
Severe over-segmentation; spurious false-positive clusters present.

True Positive (TP)
False Positive (FP)
False Negative (FN)
Ground Truth

Coronal Image



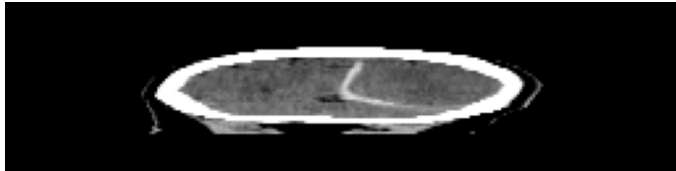

Coronal Ground Truth



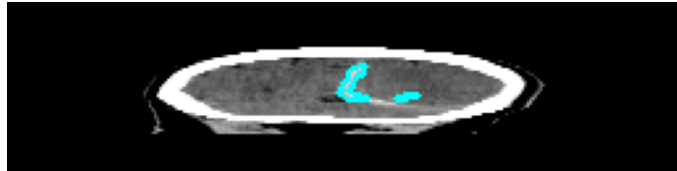

Coronal Eval Composite



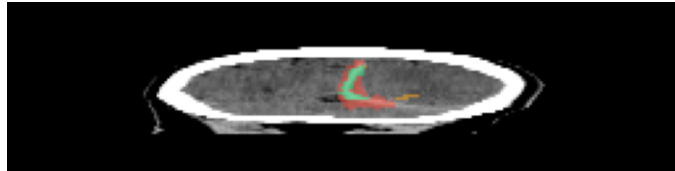

Sagittal Image



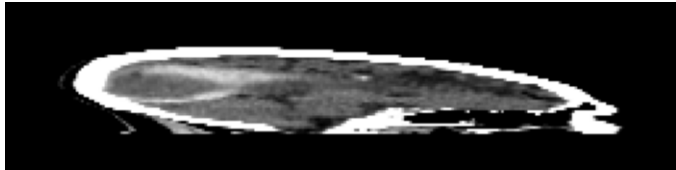

Sagittal Ground Truth



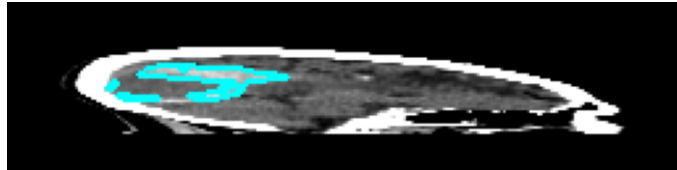

Sagittal Eval Composite

