Axial Image



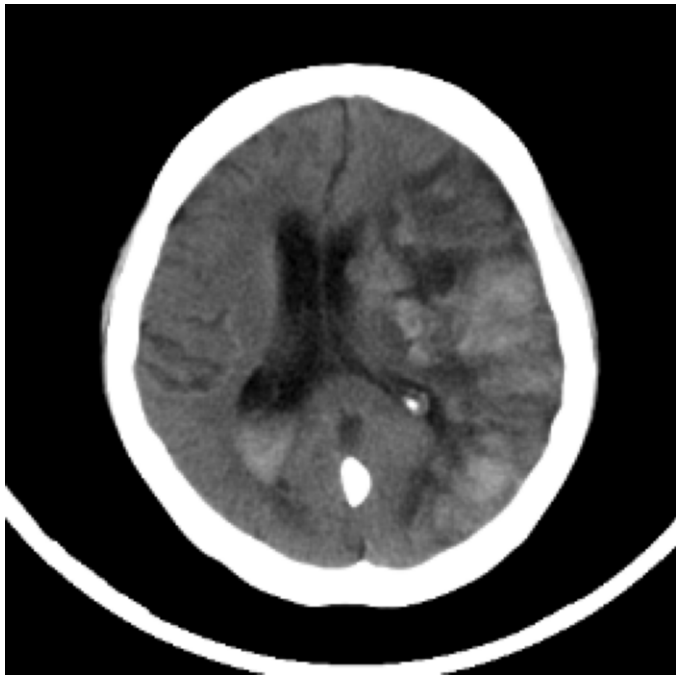

Axial Ground Truth



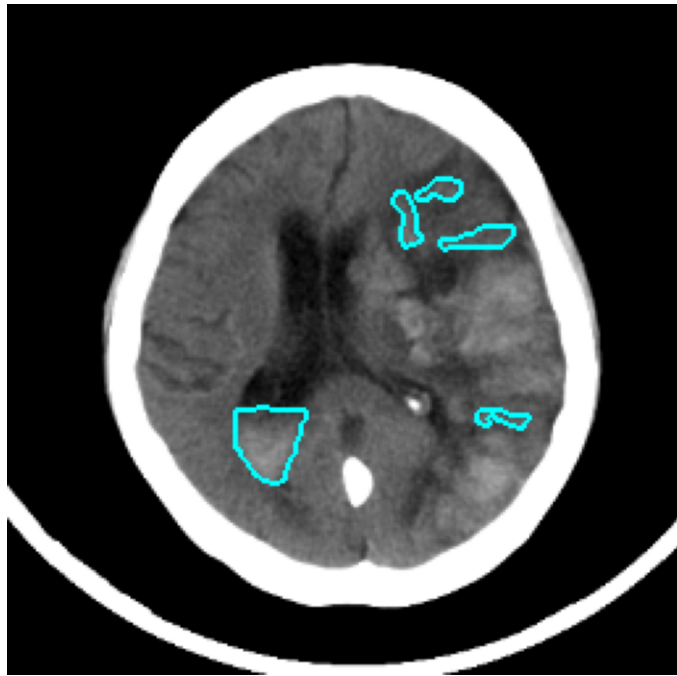

Axial Eval Composite



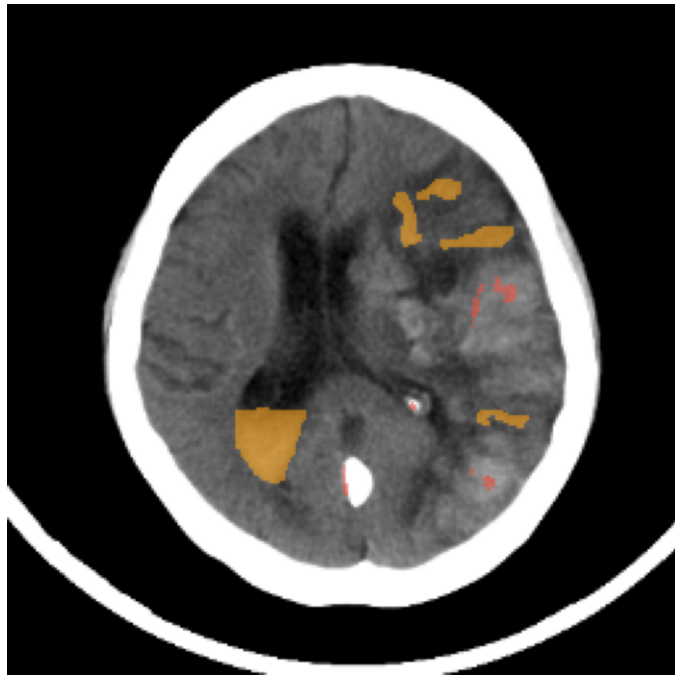

Patient: BHSD_0130
Dice: 0.0121 | IoU: 0.0061
Prec: 0.0103 | Rec: 0.0146 | Spec: 0.9982
TP: 78 | FP: 7486 | FN: 5266 | TN: 4181474
GT Vol: 5344 | Pred Vol: 7564
Over-seg: +140.1% | Under-seg: -98.5%

Diagnosis:
Severe over-segmentation; spurious false-positive clusters present.

True Positive (TP)
False Positive (FP)
False Negative (FN)
Ground Truth

Coronal Image



Coronal Ground Truth



Coronal Eval Composite



Sagittal Image



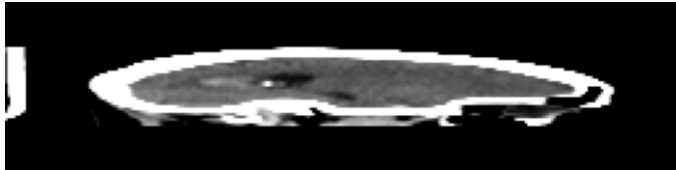

Sagittal Ground Truth



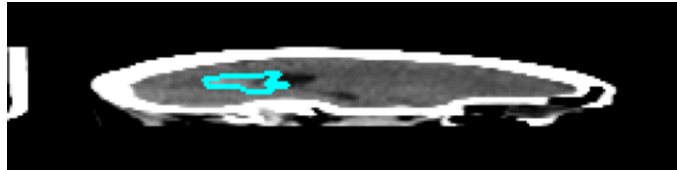

Sagittal Eval Composite

