Axial Image



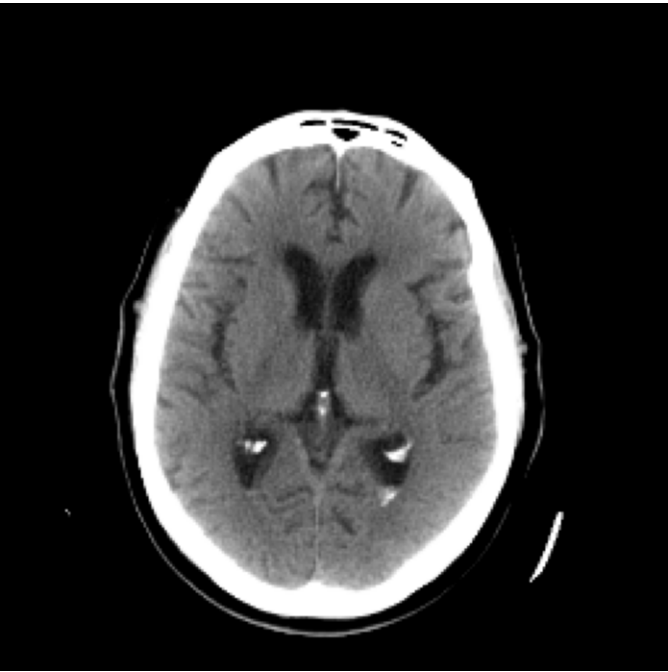

Axial Ground Truth



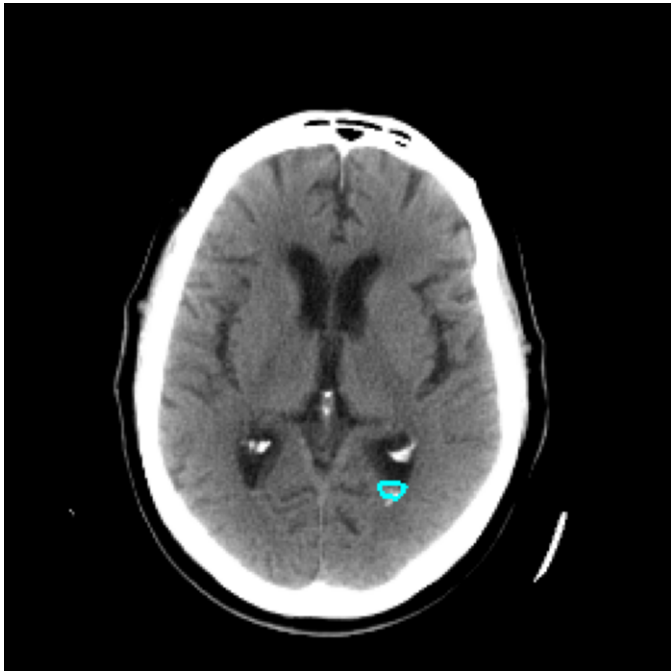

Axial Eval Composite

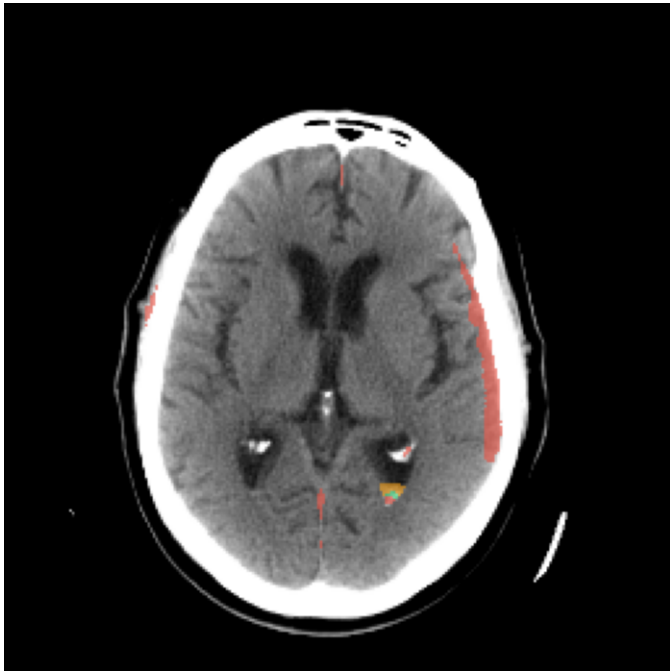

Patient: BHSD_0134
Dice: 0.0041 | $\overline{\text{IoU}}$: 0.0020
Prec: 0.0021 | Rec: 0.1325 | Spec: 0.9987
TP: 11 | FP: 5318 | FN: 72 | TN: 4188903
GT Vol: 83 | Pred Vol: 5329
Over-seg: +6407.2% | Under-seg: -86.7%

Diagnosis:
Model struggled to segment small lesion structure.

- True Positive (TP)
- False Positive (FP)
- False Negative (FN)
- Ground Truth

Coronal Image



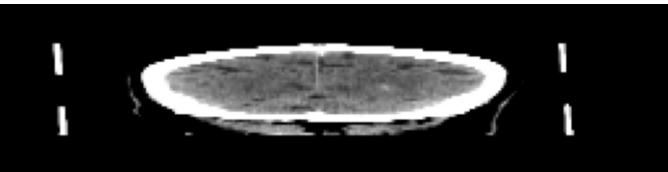

Coronal Ground Truth



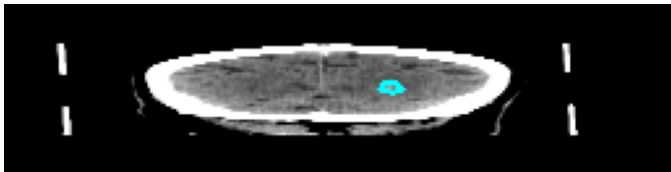

Coronal Eval Composite



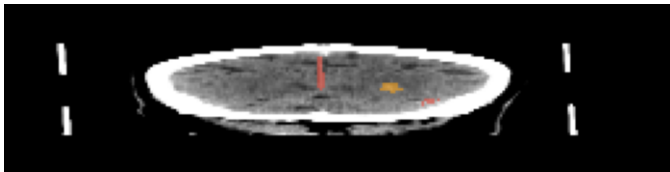

Sagittal Image



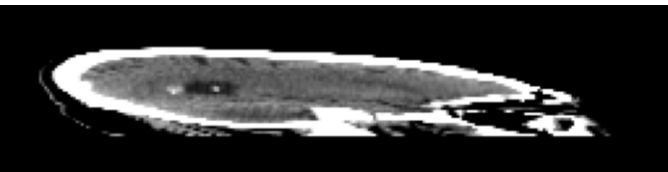

Sagittal Ground Truth



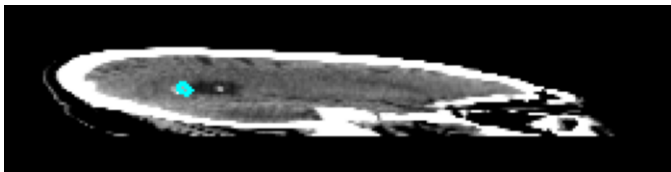

Sagittal Eval Composite

