Axial Image



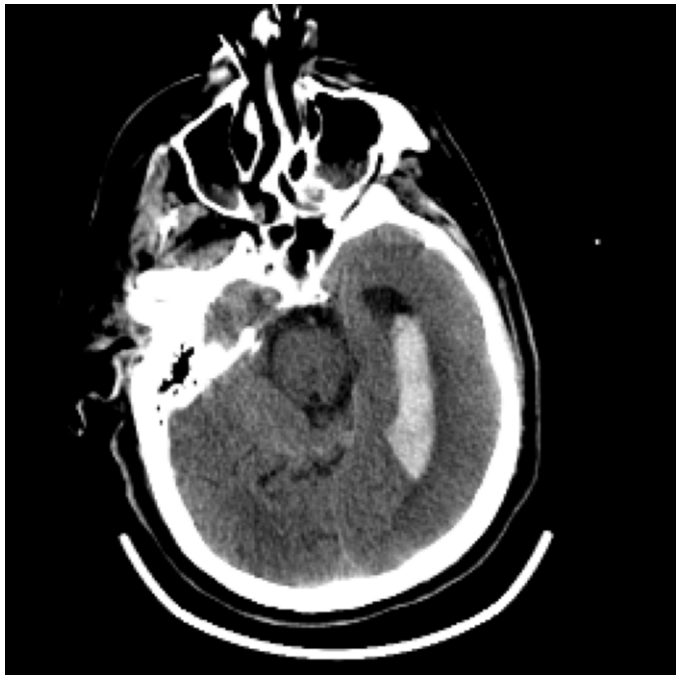

Axial Ground Truth



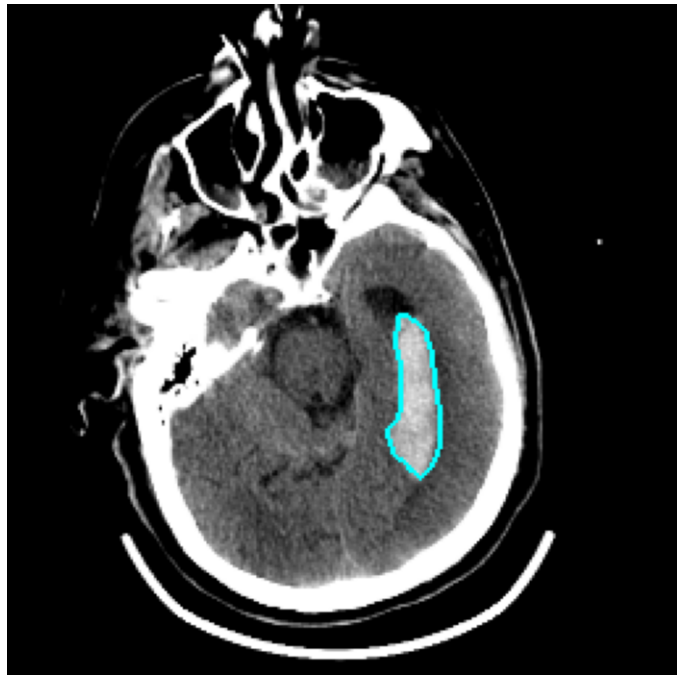

Axial Eval Composite



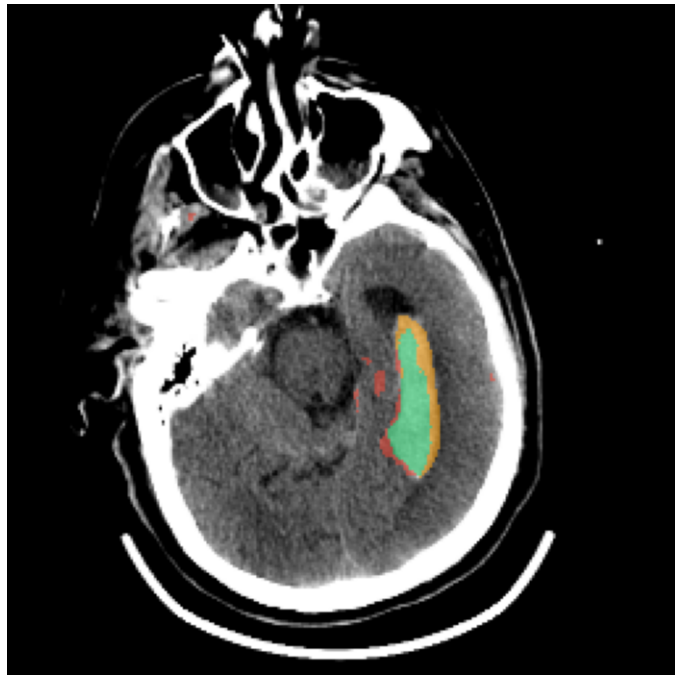

Patient: BHSD_0143
 Dice: 0.2716 | IoU: 0.1571
 Prec: 0.1782 | Rec: 0.5708 | Spec: 0.9969
 TP: 2830 | FP: 13051 | FN: 2128 | TN: 4176295
 GT Vol: 4958 | Pred Vol: 15881
 Over-seg: +263.2% | Under-seg: -42.9%

Diagnosis:
 Severe over-segmentation; spurious false-positive clusters present.

True Positive (TP)
 False Positive (FP)
 False Negative (FN)
 Ground Truth

Coronal Image



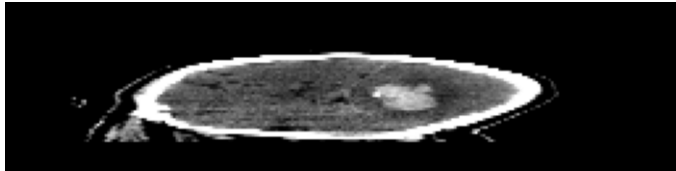

Coronal Ground Truth



Coronal Eval Composite



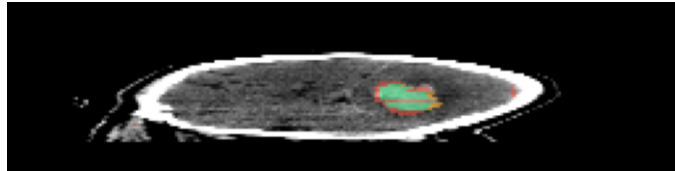

Sagittal Image



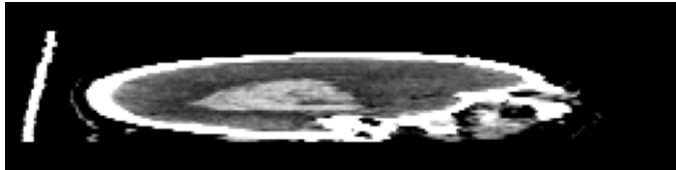

Sagittal Ground Truth



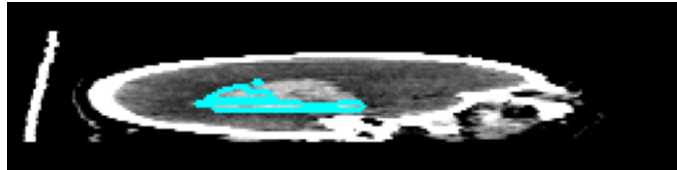

Sagittal Eval Composite

