Axial Image



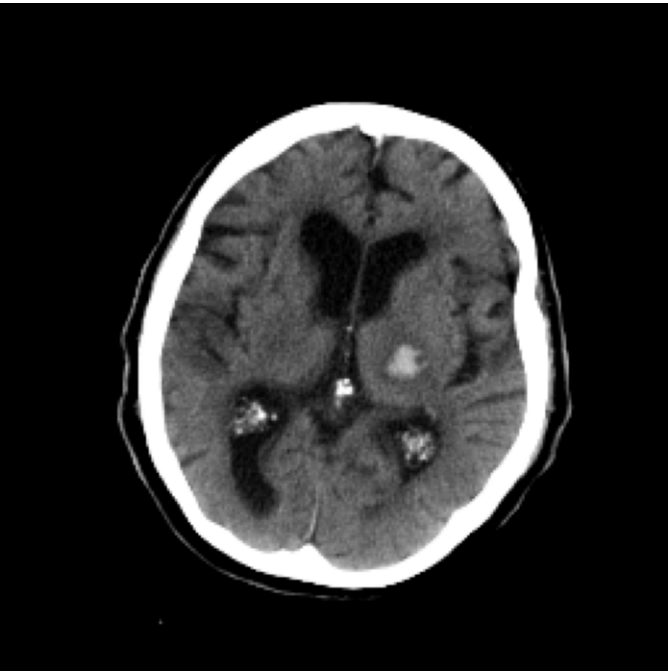

Axial Ground Truth



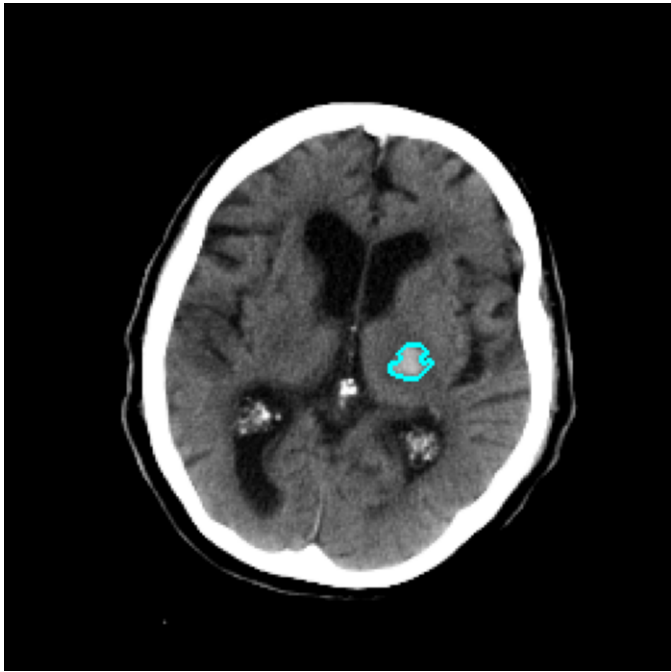

Axial Eval Composite



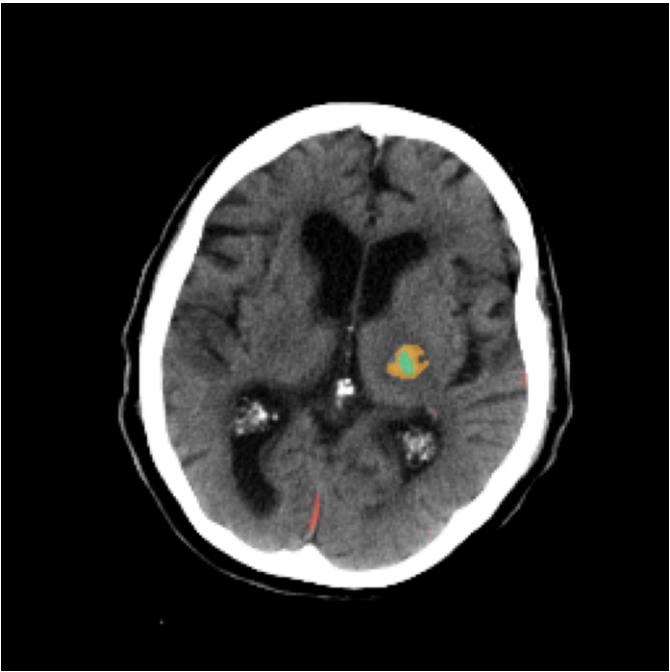

Patient: BHSD_0144
Dice: 0.0764 | IoU: 0.0397
Prec: 0.0450 | Rec: 0.2546 | Spec: 0.9994
TP: 124 | FP: 2634 | FN: 363 | TN: 4191183
GT Vol: 487 | Pred Vol: 2758
Over-seg: +540.9% | Under-seg: -74.5%

Diagnosis:
Model struggled to segment small lesion structure.

- True Positive (TP)
- False Positive (FP)
- False Negative (FN)
- Ground Truth

Coronal Image



Coronal Ground Truth



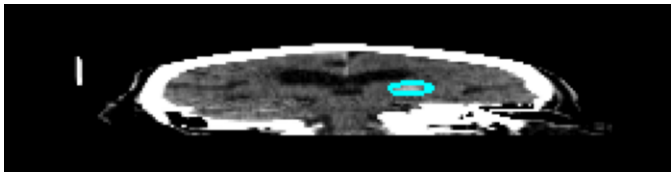

Coronal Eval Composite



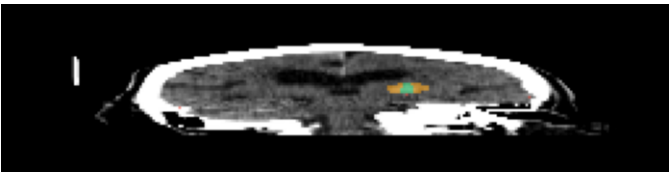

Sagittal Image



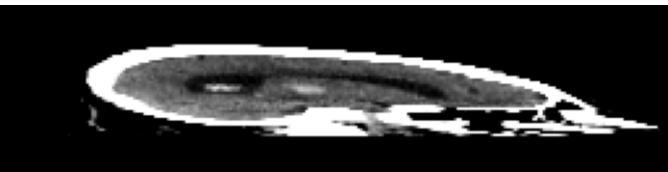

Sagittal Ground Truth



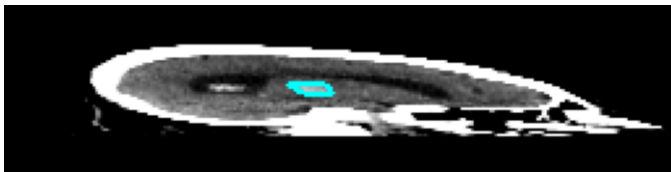

Sagittal Eval Composite

