Axial Image



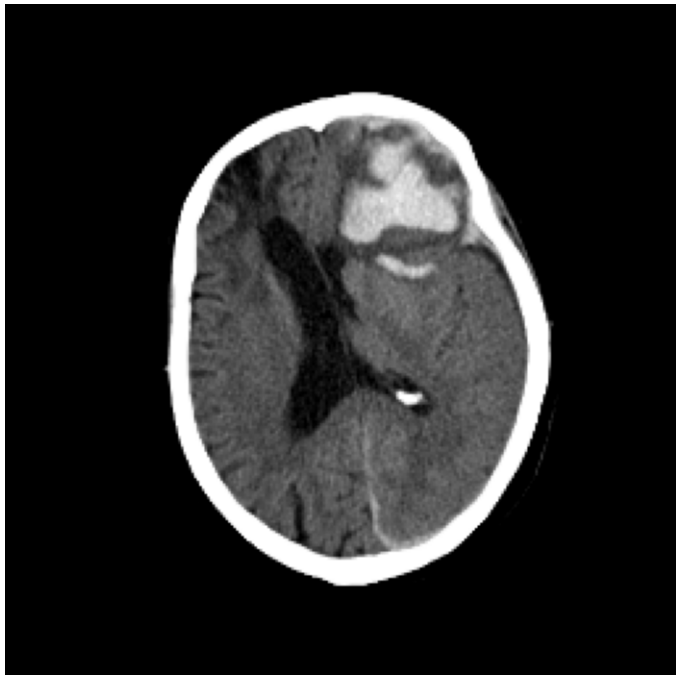

Axial Ground Truth



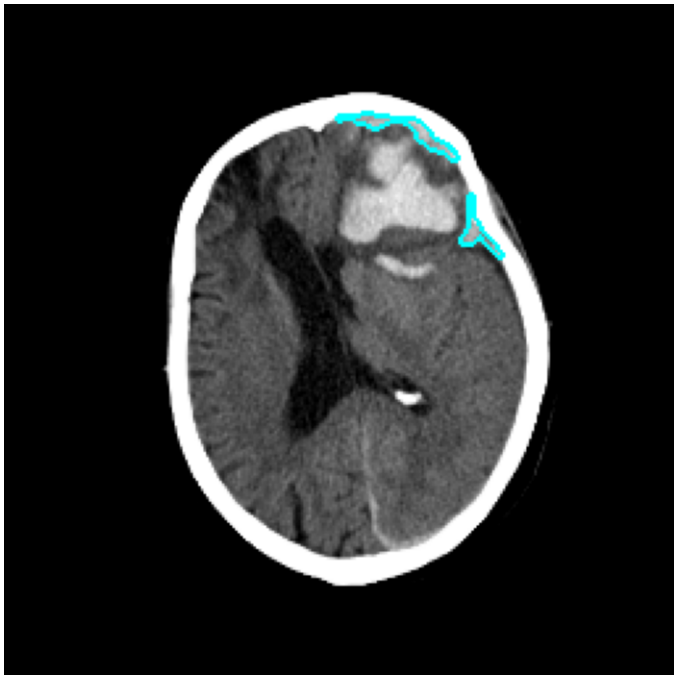

Axial Eval Composite



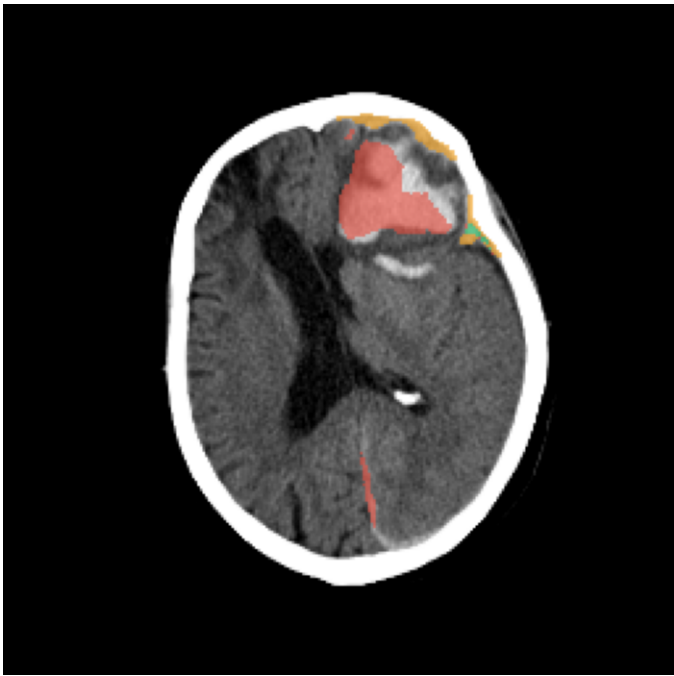

Patient: BHSD_0146
Dice: 0.0312 | IoU: 0.0159
Prec: 0.0183 | Rec: 0.1068 | Spec: 0.9986
TP: 109 | FP: 5847 | FN: 912 | TN: 4187436
GT Vol: 1021 | Pred Vol: 5956
Over-seg: +572.7% | Under-seg: -89.3%

Diagnosis:
Severe over-segmentation; spurious false-positive clusters present.

- True Positive (TP)
- False Positive (FP)
- False Negative (FN)
- Ground Truth

Coronal Image



Coronal Ground Truth



Coronal Eval Composite



Sagittal Image



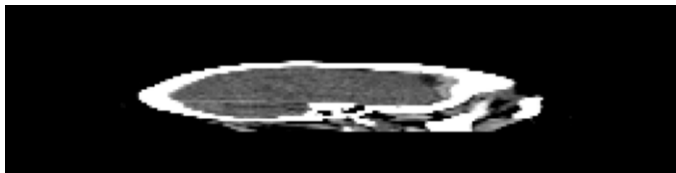

Sagittal Ground Truth



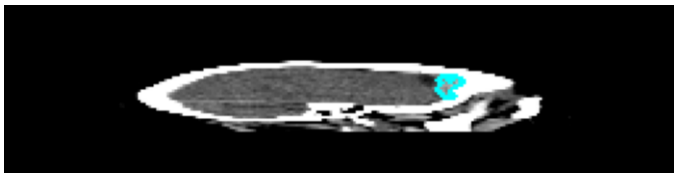

Sagittal Eval Composite

